

<https://helda.helsinki.fi>

---

Biodistribution of boron after intravenous  
4-dihydroxyborylphenylalanine-fructose (BPA-F) infusion in  
meningioma and schwannoma patients: A feasibility study for  
boron neutron capture therapy.

Kulvik, Martti

2015

---

Kulvik , M , Kallio , M , Laakso , J , Vähätalo , J , Hermans , R , Järviluoma , E , Pateau , A ,  
Rasilainen , M , Ruokonen , I , Seppälä , M T & Jääskeläinen , J 2015 , ' Biodistribution of  
boron after intravenous 4-dihydroxyborylphenylalanine-fructose (BPA-F) infusion in  
meningioma and schwannoma patients: A feasibility study for boron neutron capture  
therapy. ' , Applied Radiation and Isotopes , vol. 106 , pp. 207-212 . <https://doi.org/10.1016/j.apradiso.2015.08.006>

---

<http://hdl.handle.net/10138/223840>

<https://doi.org/10.1016/j.apradiso.2015.08.006>

---

publishedVersion

---

*Downloaded from Helda, University of Helsinki institutional repository.*

*This is an electronic reprint of the original article.*

*This reprint may differ from the original in pagination and typographic detail.*

*Please cite the original version.*



# Biodistribution of boron after intravenous 4-dihydroxyborylphenylalanine-fructose (BPA-F) infusion in meningioma and schwannoma patients: A feasibility study for boron neutron capture therapy

Martti Kulvik<sup>a,b,\*</sup>, Merja Kallio<sup>a</sup>, Juha Laakso<sup>a,c</sup>, Jyrki Vähätalo<sup>a</sup>, Raine Hermans<sup>d</sup>, Eija Järviluoma<sup>e</sup>, Anders Paetau<sup>f</sup>, Merja Rasilainen<sup>e</sup>, Inkeri Ruukonen<sup>a</sup>, Matti Seppälä<sup>g</sup>, Juha Jääskeläinen<sup>h</sup>

<sup>a</sup> Department of Neurology, Helsinki University Central Hospital, Helsinki, Finland

<sup>b</sup> The Research Institute of the Finnish Economy, Helsinki, Finland

<sup>c</sup> TUKES, Finnish Safety and Chemicals Agency, Helsinki, Finland

<sup>d</sup> Aalto University School of Economics, Helsinki, Finland

<sup>e</sup> HUCH Pharmacy, Helsinki University Central Hospital, Helsinki, Finland

<sup>f</sup> Department of Pathology, Helsinki University Central Hospital, Helsinki, Finland

<sup>g</sup> Department of Neurosurgery, Helsinki University Central Hospital, Helsinki, Finland

<sup>h</sup> Neurosurgery, Institute of Clinical Medicine, Faculty of Medicine, University of Kuopio, Kuopio, Finland

## HIGHLIGHTS

- Boron biodistribution in NF2, schwannoma and meningioma patients.
- BNCT seems to be feasible also for meningioma, schwannoma and NF2 patients.
- Mean tumour to blood boron level ratio from 320 samples was 3.8, with SD of 1.5 and range from 1.0 to 6.8.

## ARTICLE INFO

### Article history:

Received 6 February 2015

Received in revised form

8 August 2015

Accepted 9 August 2015

Available online 10 August 2015

### Keywords:

BNCT

NF2

Meningioma

Schwannoma

## ABSTRACT

We studied the uptake of boron after 100 mg/kg BPA infusion in three meningioma and five schwannoma patients as a pre-BNCT feasibility study. With average tumour-to-whole blood boron concentrations of 2.5, we discuss why BNCT could, and probably should, be developed to treat severe forms of the studied tumours. However, analysing 72 tumour and 250 blood samples yielded another finding: the plasma-to-whole blood boron concentrations varied with time, suggesting that the assumed constant boron ratio of 1:1 between normal brain tissue and whole blood deserves re-assessment.

© 2015 Elsevier Ltd. All rights reserved.

## 1. Introduction

Boron neutron capture therapy (BNCT) has been administered to patients with glioma and head and neck cancer in Finland using the amino acid derivative borono-phenylalanine as the boron carrier (Kulvik et al., 2003). To determine whether BNCT could

have an effect on meningiomas and schwannomas, we initiated a study of feasibility for the use of BNCT to treat severe forms of either sporadic or neurofibromatosis II (NF2) related meningiomas and schwannomas. To this end, we studied the uptake of boron after BPA infusion in these patient groups: five schwannomas and three meningiomas.

Meningiomas and schwannomas of the central nervous system (CNS) are most often clearly demarcated from the brain and thus accessible to microsurgery and stereotactic radiotherapy. However, the tumours can also be numerous and in surgically difficult

\* Corresponding author at: The Research Institute of the Finnish Economy, Lönnrotinkatu 4B, 00120, Helsinki, Finland.

E-mail address: [martti.kulvik@etla.fi](mailto:martti.kulvik@etla.fi) (M. Kulvik).

**Table 1**

Gender, age, tumour histology, tumour size, and mean tumour-to-blood and tumour-to-plasma ratios, as well as the respective ranges, for all eight patients.

Patient	Gender	Age yrs	Tumour histology	Tumour size, mm (weight, grams)	Tumour-to-blood mean (range)	Tumour-to-plasma mean (range)
Patient 1	F	58	<b>Meningioma</b> G1, uniform	30 × 20 × 13 (3.15 g)	<b>6.3</b> (5.4–6.8)	<b>6.4</b> (5.5–7.0)
Patient 2	F	54	<b>Meningioma</b> G1, fairly uniform	25 × 23 × 24 (4.1 g)	<b>2.5</b> (1.3–4.1)	<b>2.2</b> (1.1–3.6)
Patient 3	M	70	<b>Meningioma</b> G1, angiomatotic, fairly uniform	20 × 20 × 15 (4.4 g)	<b>2.2</b> (1.7–3.1)	<b>1.5</b> (1.2–2.2)
Patient 4	F	34	<b>Schwannoma</b> G1, uniform	14 (diam)	<b>3.3</b> (2.6–3.9)	<b>3.2</b> (2.3–4.1)
Patient 5	M	44	<b>Schwannoma</b> G1, uniform	12 (diam)	<b>2.2</b> (1.7–2.9)	<b>1.4</b> (1.0–1.7)
Patient 6	F	36	<b>Schwannoma</b> G1, uniform	11 (diam)	<b>1.3</b> (1.0–1.6)	<b>0.9</b> (0.8–1.2)
Patient 7	M	60	<b>Schwannoma</b> , G1, scattered fibrosis	21 (diam)	<b>3.2</b> (1.8–5.1)	<b>2.7</b> (1.6–4.4)
Patient 8	M	24	<b>Schwannoma</b> (NF2) G1, slightly nodular	17 (diam)	<b>1.9</b> (1.5–2.4)	<b>1.5</b> (1.2–1.9)

M (male), F (female); G1 (tumour grading G1: well differentiated, low grade); NF2 (neurofibromatosis type II); diam (diameter of tumour).

locations (Philippon, 2003), particularly in patients with neurofibromatosis II (NF2). Furthermore, the poor general condition of the patient can make these tumours inoperable. Consequently, new therapeutic modalities are needed for the not insignificant proportion of these patients.

Boron neutron capture therapy (BNCT) is an experimental neutron activated pharmacotherapy for tumours (Gupta et al., 2003; Locher, 1936). The principle of BNCT is attractive as the energy of the radiation is so high that tumour radioresistance does not play a significant role. Additionally, the surrounding tissues receive only small amounts of radiation if the basic requirements of BNCT are met including: sufficiently high and selective boron concentrations in the tumour and a sufficient amount of thermal neutrons to the tumour (Gupta et al., 2003).

In BNCT, the boron-10 atoms are activated by thermal neutrons and emit locally short range (10–20 µm), very high-energy alpha radiation corresponding to the cell diameter, and high energy lithium nuclei. In practise, the effectiveness of BNCT is mainly dependant on the boron concentration in various areas of the tumour, and the safety of the treatment depends on respective boron concentrations in the surrounding tissues. As modern nuclear technology has solved major problems with the delivery of neutron irradiation, the present challenge is to generate a sufficient and selective boron uptake in the target tissue.

## 2. Materials and methods

The study protocol was approved by the ethical committee of Ophthalmology, Otorhinolaryngology, Neurology and Neurosurgery of the Joint Authority for the Hospital District of Helsinki and Uusimaa and by The Surgeon General's Human Subjects Research Review Board, Office of Regulatory Compliance and Quality,

Department of the Army, Office of The Surgeon General, Department of Defence, USA. The patients voluntarily participated in the study after signing an informed consent. All parts of this work are in compliance with the requirements of the World Medical Association Declaration of Helsinki 1995 and revision of 2000. Appropriate notification of a clinical trial on medicinal products in human subjects (form 723) with appendices was presented to the Finnish Medicines Agency ([www.fimea.fi](http://www.fimea.fi)) prior to initiation of the study.

### 2.1. BPA-F infusion

BPA was purchased from Katchem Ltd. (Kulvik et al., 2003). The BPA-F solution was prepared in the hospital pharmacy of HUCH, Helsinki. The solution was prepared at a concentration of 30 g/l (0.14 M) by combining BPA with a 10% molar excess of fructose in sterile water. The detailed procedure was previously described (Kulvik et al., 2003). The solution was intravenously administered via an IVAC™ infusion pump using Optiva 2™ or Venflon Insite vein cannulas. The infused amount was 100 mg BPA per kilogram of body weight (bw), with an infusion time of one hour. The total volume of infusions varied between 217 and 280 ml, corresponding to BPA doses of 6.5 and 8.4 g, respectively.

The infused dose of 100 mg BPA per kilogram body weight is clearly below the more standard dose of 300 mg BPA per kilogram body weight used in clinical BNCT. As the patients could not be offered BNCT or any other potential benefits from their participation, we wanted to minimise our patients' exposure to potentially harmful infusion but retain boron concentrations for sufficiently reliable measurements. If this initial feasibility study proved promising, it would justify a trial with clinical doses of either 300 mg/kg or 450 mg/kg.

## 2.2. Patients

The BPA-F solution was administered in conjunction with the intracranial tumour operation to eight patients: four women and four men. The patients had a symptomatic, radiologically diagnosed convexity meningioma or vestibular schwannoma. Otherwise, the patients were healthy and did not suffer from fructose intolerance (Laakso et al., 2003).

Patients with symptomatic cardiac insufficiency, liver or renal disease, pregnancy or lactation, prior operations or radiotherapy to the brain or prior chemotherapy for any systemic cancer were excluded. The histology of the tumour was confirmed from the operative samples: three patients had a meningioma and five patients had a schwannoma. Four of the schwannomas were sporadic, and one of the schwannomas was operated on a patient with NF2 (Table 1).

A pre-operative neurological examination was performed. Routine pre-operative laboratory tests were taken before the onset of infusion. During the infusion, the patients were continuously monitored through a three lead electrocardiogram device; blood pressure and heart rate were measured every hour, and clinical symptoms were regularly surveyed. Monitoring was continued until the onset of operation, and during operation thorough monitoring was performed as part of neuroanaesthesia. After operation, the patients remained in the post-operative intensive care unit for a minimum of 24 h. A post-infusion neurological examination was performed approximately two days after operation.

## 2.3. Tumour samples and boron measurement

The tumours were sampled in two ways depending on tumour type. The three meningiomas were extirpated as one lump at one specific time point and immediately sent in dry ice to the neuropathologist. The samples were obtained by dividing the extirpated tumour into four regions: 1. the dural stem, 2. the tumour region close to the stem and major feeding blood vessels, 3. centre of the tumour, and 4. close to the surface opposite to the stem and the blood supply.

To control for possible histological heterogeneity (Coderre et al., 1998), we divided the tissue samples into two halves whenever feasible, with one part of the sample analysed by the neuropathologist and the other part deep-frozen and analysed later for the boron concentration.

The five vestibular schwannomas were removed piecemeal during a lengthy operation, with the last sample taken between 150 and 240 min after removal of the first portion. Whenever feasible, the samples were divided in the operation theatre so that one part of a sample was sent to the neuropathologist, and the adjacent part was deep-frozen for later measurement of the boron concentration.

Altogether, 72 tumour samples ranging in size from 15 to 274 mg were analysed for their boron concentration. The number of samples from one single tumour varied from 6 to 17. Tumour tissue pre-treatment consisted of wet-ashing with nitric acid. The boron concentrations from the pre-treated samples were determined using a Perkin-Elmer 3200 DV Inductively Coupled Plasma-Atomic Emission Spectrometer (ICP-AES), The Perkin-Elmer Corporation, Norwalk, Connecticut, USA.

## 2.4. Blood samples and boron measurement

Venous blood samples for the measurement of boron concentrations were taken before the onset of BPA-F infusion, at 30-min intervals during infusion, and thereafter every 20 min for 5 h. When feasible, final samples were taken at 8 and 24 h after the onset of infusion. Blood leucocytes, erythrocytes, haemoglobin,

thrombocytes, C-reactive protein, creatinine, alanine amino transferase, and gamma glutamyl transferase were monitored for the safety of the patients.

The blood samples for the analysis of boron were taken in Vacuette™ vacuum tubes in pairs, at 2 ml each. The blood from one tube was transferred into a cryogenic vial as a whole-blood sample; the other tube was centrifuged after pre-treatment. Blood sample pre-treatment consisted of protein removal with trichloroacetic acid by a method described earlier (Laakso et al., 2001). The boron concentrations were determined using a Perkin-Elmer 3200 DV Inductively Coupled Plasma-Atomic Emission Spectrometer (ICP-AES), The Perkin-Elmer Corporation, Norwalk, Connecticut, USA.

The authors processed all samples within 20 min in the hospital laboratory and thereafter stored the samples at  $-80^{\circ}\text{C}$ . The possible pre-infusion presence of detectable boron or boron contamination from the Vacuette tubes or cryogenic vials was excluded by using the pre-infusion blood samples as controls.

## 2.5. Data analysis

Blood and tissue boron concentration data were fitted using WinSaam Ver 2.0 (National Institute of Health, USA) to construct curves showing the boron concentration as a function of time. As tumour samples were taken at irregular intervals and time points, the respective blood concentrations were estimated with linear extrapolation from the two closest blood samples. Blood samples were taken at 20-minute intervals, and the time distance between tumour samples and the closest blood sampling never exceeded ten minutes.

A regression analysis (ordinary least square) was performed with the whole data set. The variable “Time after onset of infusion” was log-transformed due to a long tail of data points skewed to the right, as blood samples were collected up to 24 h after the onset of infusion.

## 3. Results

The tumour boron concentrations were always higher than the respective whole blood boron concentrations, indicating that all three meningiomas and five schwannomas took up boron after BPA-F infusion, even after small infused amounts; however, the tumour-to-blood ratios were highly variable, ranging from 1.0 to 6.8. Table 1 shows the mean tumour-to-blood and tumour-to-plasma ratios for each patient.

As indicated earlier, the tissue samples were divided into two halves with one half being analysed for boron concentration and the adjacent half being checked for histological appearance relative to the control for any possible histological heterogeneity. All study samples showed a uniform histological appearance within the same tumour (Table 1).

The mean tumour to blood ratio for our analysed 72 samples was 3.8, with a SD of 1.5 and a range from 1.0 to 6.8. Excluding one outlier, a meningioma with a very high ratio of 6.3, the mean was still 2.5 and the SD was 0.8 – values fully comparable with results accepted as sufficient for the BNCT treatment of glioblastoma multiforme and locally recurred head and neck cancer (Kankaanranta et al., 2011a,b; Laramore and Spence, 1996).

The whole blood, plasma boron, and tissue sample boron concentrations as a function of time from the onset of infusion were presented for three meningioma and five schwannoma patients in Fig. 1a–h. Considerable variation can be observed between patients, tumour types and even within the same tumour. One meningioma (Patient 1) showed a strikingly high tumour-to-blood ratio with a rather homogenous distribution: tumour-to-blood ratio 6.3, range



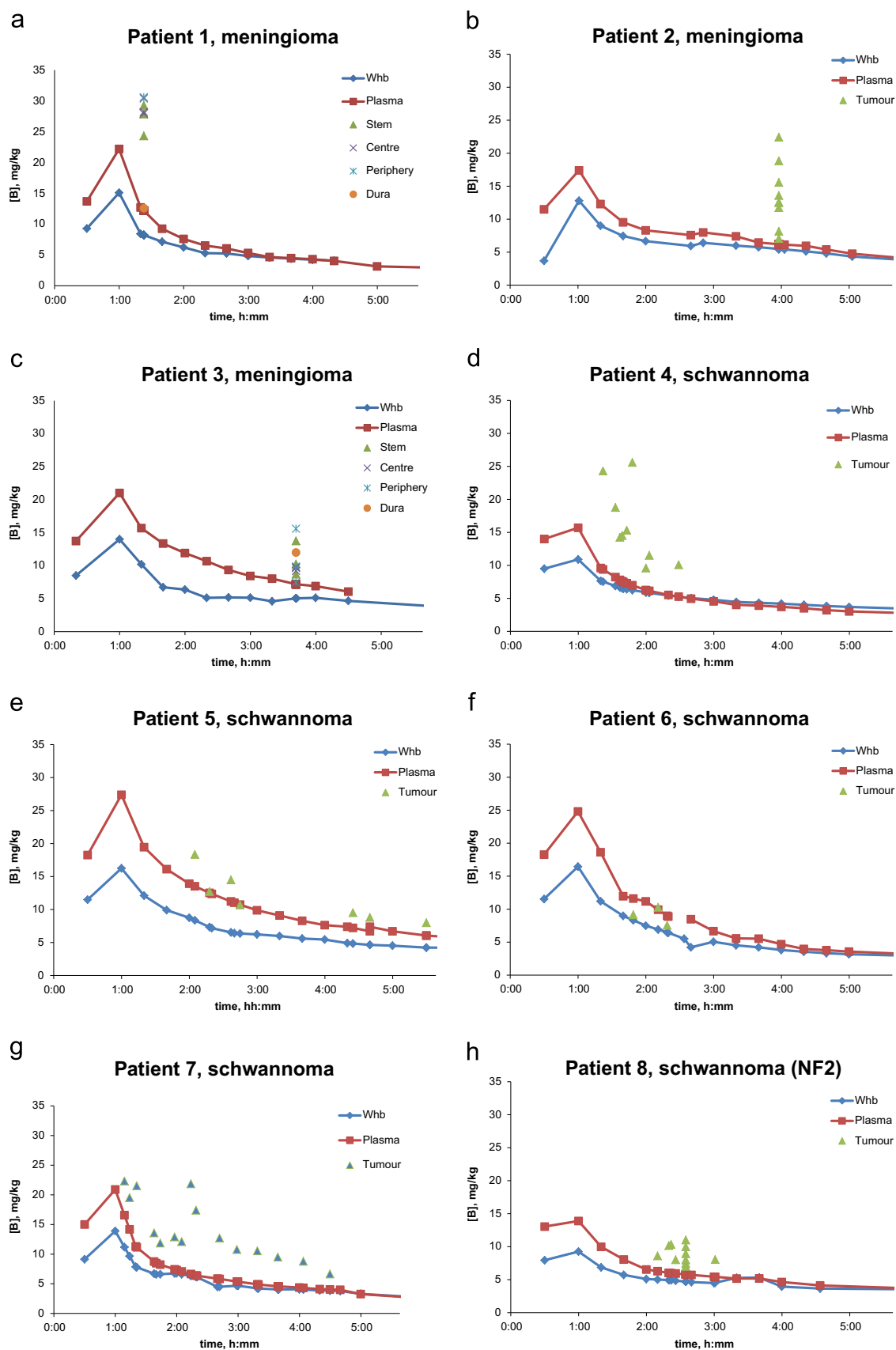

**Fig. 1.** a–h. Boron concentrations in whole blood (blue diamonds), plasma (red squares) and tumour tissue (green triangles) as a function of time from onset of infusion. Legend: 1a: Patient 1, 1b: Patient 2, 1c: Patient 3, 1d: Patient 4, 1e: Patient 5, 1f: Patient 6, 1g: Patient 7, and 1h: Patient 8 (also see Table 1), Whb: whole blood, and Tumour: tumour tissue. (For interpretation of the references to colour in this figure legend, the reader is referred to the web version of this article.)

**Table 2**

Results of regression analysis using tumour-to-whole blood, tumour-to-plasma and plasma-to-whole blood ratios as dependent variables.

Dependent variable	Ratio Tumour to whole blood	Ratio Tumour to plasma	Ratio Plasma to whole blood
R square	0.327	0.381	0.690
Adjusted R square	0.229	0.291	0.679
Number of observations	72	72	180
F-test	3.340***	4.241***	67.642***
Variable	beta	beta	beta
Constant	21.824*** (6.218)	25.252*** (5.145)	−5.459*** (0.645)
Time in log minutes	−0.532* (0.269)	−0.028 (0.223)	−0.298*** (0.017)
Dose per LBW	−0.057** (0.0.024)	−0.072*** (0.020)	0.024*** (0.002)
Haematocrit	0.105* (0.062)	0.075 (0.051)	0.000 (0.007)
Creatinine	−0.130** (0.050)	−0.145*** (0.041)	0.033*** (0.005)
eGFR	−0.049** (0.021)	−0.069*** (0.018)	0.027*** (0.002)
Meningioma	−0.476 (0.405)	−0.834** (0.335)	0.256*** (0.044)
Stem	0.310 (0.356)	0.210 (0.295)	0.027 (0.056)
Centre	0.278 (0.356)	0.185 (0.295)	0.027 (0.056)
Age	0.024** (0.010)	0.024*** (0.008)	−0.003** (0.001)

Standard errors in parentheses. Asterisk labels (\*) stand for the level of statistical risk of rejecting the null hypothesis (beta=0) incorrect: (\*) 10%, (\*\*) 5%, (\*\*\*) 1% risk level.

5.4–6.8, and a total tissue boron concentration between 25 and 30 mg/kg (Fig. 1a and Table 1). One schwannoma (Patient 7) had a mean tumour-to-blood ratio of 3.2 and a range of 1.8–5.1; the total tissue boron concentrations varied from 11.9 to over 21 mg/kg within time points closer than 30 min from each other (Fig. 1g and Table 1). The data also indicated that the ratio between whole blood and plasma boron levels changed with time.

To predict tumour to whole blood ratios based on all of our gathered data, we performed regression model analyses with the data with tumour-to-whole blood, tumour-to-plasma and plasma-to-whole blood ratios as the dependent variables and eight independent variables: dose per lean body weight (LBW), haematocrit, creatinine, estimated glomerular filtration rate (eGFR), tumour type, tissue sample location and age (Table 2). All dependent variables yielded a statistically significant constant. Dose per LBW, creatinine, eGFR and age proved statistically significant. The independent time variable (time in log minutes) was statistically significant for the plasma to whole blood ratio and negligible and statistically non-significant for the ratio of tumour to plasma. These findings will be further discussed below.

#### 4. Discussion and conclusions

The uptake and distribution of boron has been modelled in several positron emission tomography (PET) studies, both in malignant and benign CNS tumours (Havu-Auren et al., 2007; Imahori et al., 1998a, b; Kubota et al., 1996; Nuutinen et al., 2000; Nyberg et al., 1997). However, the only validated method for quantitative measurement of boron in tumours is by direct sampling, as was used in the present study. Direct sampling results of boron uptake in meningiomas and schwannomas have not previously been published.

In BNCT, the desired radiation is directly proportional to the concentration of boron in the tumour. Based on our measurements

of the true concentrations of boron in the tumour target, we consider BNCT feasible for selected meningiomas and schwannomas; the tumour to whole blood boron concentration ratios in meningiomas and schwannomas were between 2:1 and 6:1.

The use of whole blood boron determinations in BNCT dosimetric calculations is supported by PET studies on <sup>18</sup>F labelled BPA, which have suggested that the plasma to whole blood boron concentration ratio of BPA is constant and close to 1.3 during and after the infusion of BPA-F (Imahori et al., 1998a, b). The experimental setting in these PET studies is, however, quite different from clinical studies. The dose in PET studies is minute, and the whole amount is typically administered as one single bolus injection. Moreover, it has also been claimed that patient's haematocrit is a major pre-analytical confounding variable in whole blood boron determinations (Laakso et al., 2001).

We controlled for the confounding effects of haematocrit variations by analysing the boron concentrations both from plasma and whole blood and then introducing a haematocrit variable to the statistical analysis (Table 2). Our results showed that the ratio of boron concentrations between whole blood and plasma varied with time after the onset of infusion. This seems to support our earlier claim that patient haematocrit, depicting mainly the proportion of erythrocytes in the blood, is a major pre-analytical confounding variable in whole blood boron determinations. Initially, the boron is in the plasma fraction only, but with time the red blood cells retain increasing amounts of boron (Kulvik et al., 2004; Laakso et al., 2001). Furthermore, as BPA probably behaves like phenylalanine, erythrocyte BPA might not be available for transport into tissues (Ellison and Pardridge, 1990; Kulvik et al., 2004).

The change in the plasma to whole blood ratio over time was statistically significant, whereas no evidence of change over time could be found for the ratio of tumour to plasma (Table 2). Hence, it could be meaningful to monitor boron concentrations from the plasma fraction in addition to, or even instead of, monitoring whole blood boron levels. Moreover, as BPA dose per LBW, creatinine, eGFR and age showed statistical significance in our regression model, it might also be worthwhile to include these as parameters in BPA kinetics modelling and personalised dose optimisation.

Although the possible implication of our findings for treatment planning goes beyond the scope of this paper, it will be discussed in a separate paper by Koivunoro et al. in this issue (Koivunoro et al., 2015). Likewise, the combination of BPA with other boron carriers has not been addressed in our study but may prove essential for a truly effective BNCT.

In our study, the variations both within the tumour and between tumours were large. As indicated earlier, all study samples showed a uniform histological appearance within the same tumour, whereby no significant variability in tissue boron concentration should be present as the result of tissue heterogeneity.

High variation in boron concentrations can result from within-day and between-day imprecision inherent to the analytical method, or from pre-analytical factors. While the imprecisions of the method have been reported earlier (Laakso et al., 2001; Linko et al., 2008), the latter sources of variance have not been fully evaluated and include the following:

- the blood flow to the tumour can be altered as a result of manipulation during the neurosurgical operation;
- rinsing of the tumour area with sterile solutions can have a washing effect on the boron;
- the samples can be extremely small and therefore some drying can occur, leading to higher boron concentrations per unit weight; and
- the use of cauterisation can damage the sample tissue.



Our boron analysis methods in themselves are reliable and valid in the conventional error range (Laakso et al., 2001). To control for potentially confounding effects stemming from the operation procedure, whenever feasible we analysed samples that had not been intensively rinsed and that were as intact as possible. For the statistical analysis of the results, we introduced controls for both the size and the distance from the main blood vessel. These latter variables revealed no indication of systematic errors in the sampling procedure.

As life-expectancy has increased most notably in Western societies, more elderly meningioma or schwannoma patients will require therapy as a larger proportion of tumours in the elderly are inoperable. There is also an increasing number of surviving NF2 patients due to improved diagnostics and operating techniques. Despite NF2 patients' young age, the tumour development ultimately renders these patients untreatable. Hence, there is a growing need for symptom control.

Occasionally, it would be sufficient if the tumour could be made smaller or the growth arrested even if total removal was not possible. Stereotactic radiotherapy has been employed for this purpose in meningiomas and schwannomas in sporadic and in NF2 patients.

As meningiomas and schwannomas are very radioresistant, conventional low linear energy transfer (low-LET) radiotherapy has only limited value for symptom relief. As BNCT yields high LET radiation, it is more effective for even slowly growing tumours, such as meningiomas and schwannomas. The minimum estimated required boron concentration suggested, 2 mM or 100 mg/kg, seems within reach, even with current boron carriers by increasing the amounts of BPA infused (Linz, 2008). With successful BNCT, the unwanted dose to normal tissue remains low. Consequently, the development of BNCT for these tumours is warranted, especially as tumour shrinkage or even growth arrest can lead to sufficient symptom control for these histologically benign tumours.

## Acknowledgements

This work was sponsored by the Department of the Army (Grant no. DAMD17-00-1-0545). The U.S. Army Medical Research Acquisition Activity, 820 Chandler Street, Fort Detrick MD 21702-5014, USA, is the awarding and administering acquisition office. We also express our sincere thanks to Dr Lauri Soinne for his valuable contribution.

## References

- Coderre, J.A., Chanana, A.D., Joel, D.D., Elowitz, E.H., Micca, P.L., Nawrocky, M.M., Chadha, M., Gebbers, J.O., Shady, M., Peress, N.S., Slatkin, D.N., 1998. Biodistribution of boronophenylalanine in patients with glioblastoma multiforme: boron concentration correlates with tumor cellularity. *Radiat. Res.* 149, 163–170.
- Ellison, S., Pardridge, W.M., 1990. Red cell phenylalanine is not available for transport through the blood–brain barrier. *Neurochem. Res.* 15, 769–772.
- Gupta, N., Gahbauer, R.A., Blue, T.E., Albertson, B., 2003. Common challenges and problems in clinical trials of boron neutron capture therapy of brain tumors. *J. Neurooncol.* 62, 197–210.
- Havu-Auren, K., Kiiski, J., Lehtio, K., Eskola, O., Kulvik, M., Vuorinen, V., Oikonen, V., Vahatalo, J., Jaaskelainen, J., Minn, H., 2007. Uptake of 4-borono-2-[<sup>18</sup>F]fluoro-L-phenylalanine in sporadic and neurofibromatosis 2-related schwannoma and meningioma studied with PET. *Eur. J. Nucl. Med. Mol. Imaging* 34, 87–94.
- Imahori, Y., Ueda, S., Ohmori, Y., Sakae, K., Kusuki, T., Kobayashi, T., Takagaki, M., Ono, K., Ido, T., Fujii, R., 1998a. Positron emission tomography-based boron neutron capture therapy using boronophenylalanine for high-grade gliomas: Part I. *Clin. Cancer Res.: Off. J. Am. Assoc. Cancer Res.* 4, 1825–1832.
- Imahori, Y., Ueda, S., Ohmori, Y., Sakae, K., Kusuki, T., Kobayashi, T., Takagaki, M., Ono, K., Ido, T., Fujii, R., 1998b. Positron emission tomography-based boron neutron capture therapy using boronophenylalanine for high-grade gliomas: Part II. *Clin. Cancer Res.: Off. J. Am. Assoc. Cancer Res.* 4, 1833–1841.
- Kankaanranta, L., Seppala, T., Koivunoro, H., Saarilahti, K., Atula, T., Collan, J., Salli, E., Kortensniemi, M., Uusi-Simola, J., Valimäki, P., Makitie, A., Seppanen, M., Minn, H., Revitzer, H., Kouri, M., Kotiluoto, P., Seren, T., Auterinen, I., Savolainen, S., Joensuu, H., 2011. Boron neutron capture therapy in the treatment of locally recurrent head-and-neck cancer: final analysis of a phase I/II trial. *Int. J. Radiat. Oncol. Biol. Phys.* 82, 67–75.
- Kankaanranta, L., Seppala, T., Koivunoro, H., Valimäki, P., Beule, A., Collan, J., Kortensniemi, M., Uusi-Simola, J., Kotiluoto, P., Auterinen, I., Seren, T., Paetau, A., Saarilahti, K., Savolainen, S., Joensuu, H., 2011b. L-boronophenylalanine-mediated boron neutron capture therapy for malignant glioma progressing after external beam radiation therapy: a phase I study. *Int. J. Radiat. Oncol. Biol. Phys.* 80, 369–376.
- Koivunoro, H., Hippeläinen, E., Auterinen, I., Kankaanranta, L., Kulvik, M., Laakso, J., Seppälä, T., Savolainen, S., Joensuu, H., 2015. Biokinetic analysis of tissue boron (10B) concentrations of glioma patients treated with BNCT in Finland. *Appl. Radiat. Isotopes*. <http://dx.doi.org/10.1016/j.apradiso.2015.08.014>.
- Kubota, K., Ishiwata, K., Kubota, R., Yamada, S., Takahashi, J., Abe, Y., Fukuda, H., Ido, T., 1996. Feasibility of fluorine-18-fluorophenylalanine for tumor imaging compared with carbon-11-L-methionine. *J. Nucl. Med.* 37, 320–325.
- Kulvik, M., Vahatalo, J., Buchar, E., Farkkila, M., Jarviluoma, E., Jaaskelainen, J., Kriz, O., Laakso, J., Rasilainen, M., Ruokonen, I., Kallio, M., 2003. Clinical implementation of 4-dihydroxyborylphenylalanine synthesised by an asymmetric pathway. *Eur. J. Pharm. Sci.* 18, 155–163.
- Kulvik, M.E., Vahatalo, J.K., Benczik, J., Snellman, M., Laakso, J., Hermans, R., Jarviluoma, E., Rasilainen, M., Farkkila, M., Kallio, M.E., 2004. Boron biodistribution in beagles after intravenous infusion of 4-dihydroxyborylphenylalanine-fructose complex. *Appl. Radiat. Isot.* 61, 975–979.
- Laakso, J., Kulvik, M., Ruokonen, I., Vähätalo, J., Zilliacus, R., Färkkilä, M., Kallio, M., 2001. Atomic emission method for total boron in blood during neutron-capture therapy. *Clin. Chem.* 47, 1796–1803.
- Laakso, J., Ruokonen, I., Lapatto, R., Kallio, M., 2003. Inborn errors in metabolism and 4-boronophenylalanine-fructose-based boron neutron capture therapy. *Radiat. Res.* 160, 606–609.
- Laramore, G.E., Spence, A.M., 1996. Boron neutron capture therapy (BNCT) for high-grade gliomas of the brain: a cautionary note. *Int. J. Radiat. Oncol. Biol. Phys.* 36, 241–246.
- Linko, S., Revitzer, H., Zilliacus, R., Kortensniemi, M., Kouri, M., Savolainen, S., 2008. Boron detection from blood samples by ICP-AES and ICP-MS during boron neutron capture therapy. *Scand. J. Clin. Lab. Invest.* 68, 696–702.
- Linz, U., 2008. Boron neutron capture therapy for glioblastoma: is it worth pursuing? *Technol. Cancer Res. Treat.* 7, 83–88.
- Locher, G., 1936. Biological effects and therapeutic possibilities of neutrons. *Am. J. Roentgenol.* 36, 1–13.
- Nuutinen, J., Sonninen, P., Lehtikainen, P., Sutinen, E., Valavaara, R., Eronen, E., Norrgard, S., Kulmala, J., Teras, M., Minn, H., 2000. Radiotherapy treatment planning and long-term follow-up with [(11)C]methionine PET in patients with low-grade astrocytoma. *Int. J. Radiat. Oncol. Biol. Phys.* 48, 43–52.
- Nyberg, G., Bergstrom, M., Enblad, P., Lilja, A., Muhr, C., Langstrom, B., 1997. PET-methionine of skull base neuromas and meningiomas. *Acta Otolaryngol.* 117, 482–489.
- Philippon, J., 2003. Operability of intracranial meningiomas. *Bull. Acad. Natl. Med.* 187, 591–598 (Discussion 598–600).