

<https://helda.helsinki.fi>

Validation of 34betaE12 immunoexpression in clear cell papillary renal cell carcinoma as a sensitive biomarker

Martignoni, Guido

2017-01

Martignoni , G , Brunelli , M , Segala , D , Munari , E , Gobbo , S , Cima , L , Borze , I , Wirtanen , T , Sarhadi , V K , Atanesyan , L , Savola , S , Barzon , L , Masi , G , Fassan , M , Eble , J N , Bohling , T , Cheng , L , Delahunt , B & Knuutila , S 2017 , ' Validation of 34betaE12 immunoexpression in clear cell papillary renal cell carcinoma as a sensitive biomarker ' , Pathology , vol. 49 , no. 1 , pp. 10-18 . <https://doi.org/10.1016/j.pathol.2016.05.014>

<http://hdl.handle.net/10138/231346>

<https://doi.org/10.1016/j.pathol.2016.05.014>

publishedVersion

Downloaded from Helda, University of Helsinki institutional repository.

This is an electronic reprint of the original article.

This reprint may differ from the original in pagination and typographic detail.

Please cite the original version.

Validation of 34betaE12 immunoexpression in clear cell papillary renal cell carcinoma as a sensitive biomarker



GUIDO MARTIGNONI^{1,2}, MATTEO BRUNELLI¹, DIEGO SEGALA², ENRICO MUNARI¹, STEFANO GOBBO², LUCA CIMA¹, IOANA BORZE³, TINA WIRTANEN³, VIRINDER KAUR SARHADI³, LILIT ATANESYAN⁴, SUVI SAVOLA⁴, LUISA BARZON⁵, GIULIA MASI⁵, MATTEO FASSAN⁶, JOHN N. EBLE⁷, TOM BOHLING³, LIANG CHENG⁷, BRETT DELAHUNT⁸ AND SAKARI KNUUTILA³

¹Department of Pathology and Diagnostics, Anatomic Pathology, University and Hospital Trust of Verona, Verona, ²Pederzoli Hospital, Anatomic Pathology, Peschiera del Garda, Verona, Italy; ³Hartmann Institute and HUSLab, University of Helsinki, Department of Pathology, Helsinki, Finland; ⁴MRC-Holland, Amsterdam, Netherlands; ⁵Histology, Microbiology and Medical Biotechnologies, University of Padua, Padua, ⁶Department of Pathology, Anatomic Pathology, University of Padua, Padua, Italy; ⁷Department of Pathology and Laboratory Medicine, Indiana University School of Medicine, Indianapolis, Indiana, United States; and ⁸Wellington School of Medicine and Health Sciences, Department of Pathology and Molecular Medicine, University of Otago, Wellington, New Zealand

Summary

Clear cell papillary renal cell carcinoma (CCPRCC) is a recently recognised neoplasm with a broad spectrum of morphological characteristics, thus representing a challenging differential diagnosis, especially with the low malignant potential multicystic renal cell neoplasms and clear cell renal cell carcinoma. We selected 14 cases of CCPRCC with a wide spectrum of morphological features diagnosed on morphology and CK7 immunoreactivity and analysed them using a panel of immunohistochemical markers, focusing on 34βE12 and related CKs 1,5,10 and 14 and several molecular analyses such as fluorescence *in situ* hybridisation (FISH), array comparative genomic hybridisation (aCGH), VHL methylation, VHL and TCEB1 sequencing and multiplex ligation-dependent probe amplification (MLPA). Twelve of 13 (92%) CCPRCC tumours were positive for 34βE12. One tumour without 3p alteration by FISH revealed VHL mutation and 3p deletion at aCGH; thus, it was re-classified as clear cell RCC. We concluded that: (1) immunohistochemical expression of CK7 is necessary for diagnostic purposes, but may not be sufficient to identify CCPRCC, while 34βE12, in part due to the presence of CK14 antigen expression, can be extremely useful for the recognition of this tumour; and (2) further molecular analysis of chromosome 3p should be considered to support of CCPRCC diagnosis, when FISH analysis does not evidence the common loss of chromosome 3p.

Key words: Clear cell papillary renal cell carcinoma; CK7 immunoreactivity; 34βE12; CK14 antigen expression; FISH analysis; VHL mutation; chromosome 3p deletion; aCGH; biomarker.

Received 27 April, accepted 22 May 2016
Available online 4 December 2016

INTRODUCTION

Clear cell papillary renal cell carcinoma (CCPRCC) is a recently recognised neoplasm that occurs in patients with end-stage renal disease and acquired cystic kidney disease as well as in otherwise normal kidneys.^{1,2} It is estimated that these tumours constitute up to 3% of adult renal cell carcinomas (RCCs)³ and are the fourth most common histological type of RCC.⁴ These tumours were originally described as being multicystic, with a prominent papillary architecture. Initial reports indicated that these tumours were composed entirely of clear cells with nuclei usually arranged in a linear fashion away from the basement membrane having a superficial resemblance to the cells of early secretory endometrium.¹ Moreover, the neoplastic cells were initially reported to constantly and diffusely express cytokeratin (CK) 7 and to be predominantly negative for alpha-methylacyl-CoA racemase (P504S) and CD10. A characteristic genetic alteration has not yet been identified for CCPRCC;^{2,5–8} however, the majority of tumours do not show the gains of chromosome 7 and 17^{2,3,5,7} characteristic of papillary RCC.⁸ They similarly lack chromosome 3p deletion and mutation or methylation of the VHL gene, which characterises clear cell RCC. Rohan *et al.* reported a series of nine tumours showing co-expression of CAIX, HIF-1α, and GLUT-1 in the absence of VHL gene alterations, which suggests activation of the HIF pathway by non-VHL-dependent mechanisms.⁵ In this study the authors concluded that these tumours were easily separable from papillary RCC with clear cell changes and clear cell RCC with focal papillary architecture, based on morphological features. Moreover, they noted that in only rare instances was the support of immunohistochemical staining an absolute requirement for differentiating between these two tumour types.⁵ Williamson *et al.* have highlighted examples of CCPRCC in which the papillary component is relatively inconspicuous, with predominance of a cystic or prominent solid or dense tubular component. They also

showed 59% of these tumours to express CD10, especially in the cystic areas and thus to some degree mimic both low malignant potential multicystic renal cell neoplasms and conventional clear cell RCC.⁹ In addition to these findings, CCPRCC-like tumours have been reported in patients with or without Von Hippel–Lindau disease, underlining the difficulties in distinguishing CCPRCC from conventional clear cell RCC.^{10,11} More recently, Aron *et al.* and Deml *et al.* have reported a few cases of CCPRCC notably with VHL mutation^{12,13} and Hakimi *et al.* observed TCEB1 mutation in a series of tumours with morphological and immunohistochemical overlap with CCPRCC.¹⁴ In this study we performed a thorough immunophenotypical analysis of a total of 14 CCPRCC cases, paying special attention to the expression of 34BE12 and CK14. We also evaluated the expression of these markers in a set of tissue microarrays (TMAs) containing 150 cases of conventional clear cell RCCs. Moreover, we undertook a detailed genetic analysis of a subset of five cases with microscopic features representative of the morphological spectrum described so far in the literature in CCPRCC.

MATERIALS AND METHODS

Tissue samples

A total of 14 cases of CCPRCC were accessioned from the archives of the Department of Pathology and Diagnostics, University and Hospital Trust of Verona and Anatomic Pathology, Pederzoli Hospital of Peschiera del Garda, Verona (diagnosed from 2003 to 2012). In these cases the diagnosis was based on the presence of specific morphological features previously described in these tumours, including papillary, branching tubular, tubulo-glandular and cystic patterns. For each case, 1–12 (on average 5) paraffin-embedded tissue blocks were available. Sections 3 µm thick were cut from tissue blocks and stained with haematoxylin and eosin (H&E). The diagnosis was reviewed independently by three urological pathologists (MB, SG, GM). TMAs containing 150 cases of clear cell RCC were also used for immunostain evaluation as comparison with CCPRCC.

Immunohistochemical analysis

The immunohistochemical profile of each tumour was investigated using a panel of antibodies that consisted of: CD10 (clone 56C6, 1:10 dilution; Novocastra, USA); cytokeratin 7 (clone OV-TL 12/30, 1:400 dilution; Biogenex, USA); cytokeratin 34BE12 (clone 34BE12, 1:40 dilution; Dako, USA); cytokeratin 1 (clone 34BB4, 1:50 dilution; Novocastra); cytokeratin 5 (clone XM26, 1:100 dilution; Novocastra); cytokeratin 10 (clone 2HP1, 1:50 dilution; Novocastra); cytokeratin 14 (clone LL002, 1:50 dilution; Biogenex); cytokeratin AE1/AE3 (clone AE1/AE3, 1:100; Dako); parvalbumin (clone P19, 1:400 dilution; Sigma Chemical Company, USA); CAIX (polyclonal, 1:100 dilution; Abcam, UK); SLC2A1 (GLUT1; polyclonal, rabbit, 1:100 dilution; Dako); alpha-methylacyl-CoA racemase (P504S; clone 13H7, 1:50 dilution; Dako); S100A1 (clone M01, 1:800 dilution; Abnova, Taiwan); desmin (clone D33, 1:500 dilution; Dako); α -smooth muscle actin (clone 1A4, 1:250 dilution; Dako); oestrogen receptor (1:20 dilution; Dako), progesterone receptor (clone PgR 636, 1:20 dilution; Dako); HMB45 (clone HMB45, 1:300 dilution; Dako) and cathepsin K (clone 3F9, 1:2000 dilution; Abcam). Immunoreactions were developed using a non-biotin, highly sensitive system (Envision peroxidase detection system; Dako) designed to prevent possible false-positive staining resulting from endogenous biotin present in the tissue.

Protein extraction and western blot analysis

Proteins were extracted from neoplastic tissues of six CCPRCCs and 10 clear cell RCCs. For each sample 20 serial 10 µm sections were collected into an Eppendorf tube, and 150 µL Cell Lysis Buffer (Cell Signaling Technology, USA) was added prior to heating at 100°C for 5 min. Samples were cooled for 5 min on ice, centrifuged at 140,000 × g for 15 min and supernatants were transferred to a new collection tube and stored at –20°C. Protein

quantification was performed using the Bio-Rad protein assay kit (Bio-Rad, USA) according to the manufacturer's instructions. Twenty-five µg of extracted lysates was resolved in 10% polyacrylamide SDS-PAGE gel in a BioRad Mini Protean tetra cell system at 150V for 1 h. Electrophoresed proteins were transferred into a nitrocellulose membrane at 250 mA for 90 min. The membranes were blocked in TBST (Tris-Buffered saline and Tween 20) plus 5% non-fat dry milk for 1 h at RT with constant shaking. Subsequently, the blots were incubated overnight, washed three times with TBST and incubated with the specific secondary anti-mouse or anti-rabbit peroxidase-conjugated anti-IgG antibody (diluted 1:2000; Cell Signaling, USA). After three washes with TBST, the immunoblots were visualised with ECLplus Western Blotting Substrate (Amersham/GE Healthcare Europe, Germany). Expression levels of each marker were quantified with ImageJ (<https://imagej.nih.gov/ij/index.html>) densitometric analysis.

Array comparative genomic hybridisation (aCGH) and data analysis

Microdissection of formalin fixed, paraffin embedded (FFPE) kidney tumours was performed.

Genomic DNA was isolated using a QIAamp DNA mini kit (Qiagen Nordic, Finland) and quantified on the NanoDrop spectrophotometer (NanoDrop Technologies, USA). As a reference we used DNA from pooled peripheral blood leukocytes of normal males. We screened for copy number alterations in five tumours using the Agilent Human 244K array format containing ~240,000 oligonucleotide probes, covering both coding and non-coding genome regions (Agilent Technologies, USA). Briefly, 1.5 µg of tumour and reference DNA were digested, labelled and hybridised according to the Agilent protocols. The array images obtained after scanning (Agilent scanner G2565BA) were processed with Feature Extraction software (version 10.5), and the output data files were analysed with the Agilent Genomic Workbench. To identify copy number alterations we used the aberration detection method 2 (ADM-2) algorithm. To exclude small variances in the data we set up a custom aberration filter identifying alterations in copy number if a minimum of eight probes gained or lost were identified, with a minimum absolute average log ratio for the region being 0.5. Regions with small copy number variations were excluded by comparing and visualising the copy number variant regions of the Genomic Workbench software tool.

Fluorescence *in situ* hybridisation (FISH)

FISH analysis was performed using a centromeric-specific probe for the chromosome 3 centromere (SpectrumGreen CEP3; Abbott, Italy) and a subtelomeric probe for 3p25 (SpectrumGreen 3p-LSI; Abbott) in order to evaluate 3p deletion. Centromeric-specific probes for the chromosome 7 and 17 centromere were also used (SpectrumGreen, SpectrumOrange; Abbott). From the whole-tissue sections, 3 µm sections were cut from paraffin-embedded blocks. The paraffin was removed from the sections with two 10 min washes with xylene. After hydrating in 100%, 85%, and 70% ethanol solutions (10 min), rinsing in distilled water (10 min), and twice in phosphate-buffered solution (pH 7, 10 min each), the slides were fixed in methanol-acetic acid 3:1 for 10 min and air-dried. Next, the sections were treated in a 2X standard saline citrate solution for 15 min at 37°C, dehydrated in consecutive 70%, 85%, and 100% ethanol solution for 1 min each and then dried. Next, the sections were bathed in 0.1 mM citric acid (pH 6) solution at 85°C for 1 h. They were then dehydrated in a series of ethanol solutions and dried. The tissue was digested by applying 0.75 mL of pepsin (Sigma, USA) solution (4 mg/mL in 0.9% NaCl, pH 1.5) to each slide and incubating in a humidified box for 30 min at 37°C. Next, the slides were rinsed with distilled water for a few seconds, dehydrated in graded ethanol solutions, and dried. Centromeric probes for chromosomes 3 and the locus specific sub-telomeric probe 3p were used. Each probe was diluted 1:20 in t-DenHyb-2 buffer (LiStar-FISH, Italy).^{15,16} Ten µL of diluted probe was applied to each slide and cover slips were placed over the slides. Denaturation was achieved by incubating the slides at 80°C for 10 min in a humidified box, and then hybridisation was carried out at 37°C for 16 h. The cover slips were later removed and the slides were immersed at room temperature in 0.5X SSC for 2 min, in 50% formamide/1X SSC for 5 min, and in 2X SSC for 2 min. The slides were air-dried and counterstained with 10 mL DAPI/Antifade (DAPI in Fluoroguard, 0.5 mg/mL; Insitus, USA). The slides were examined using an Olympus BIX-61 microscope (Olympus, Germany) with filters for SpectrumGreen, and the UV Filter for the DAPI nuclear counterstain. The signals were recorded with a

CCD camera (Olympus Digital Camera). Fluorescent signals were evaluated as reported previously.^{2,16,17} Signals from 100–200 nuclei were counted, focusing only on neoplastic nuclei from the epithelial components. The control distribution of signals was assessed on non-neoplastic renal parenchyma adjacent to the tumours. The value of the ratio (3p/3) on the normal renal parenchyma + 3SD set to $1.03 + 3SD \ 0.05 = 1.19 + 3SD$ was used per each fluorescent score number. The percentage of neoplastic nuclei showing one, two or more than two fluorescent signals were respectively recorded as having monosomic, disomic or gains of chromosomes. Normal adjacent tissue was used as control.

VHL sequencing analysis

Five 10 µm thick sections of tumour tissue were cut from FFPE blocks. DNA was extracted. Polymerase chain reaction (PCR) for *VHL* gene analysis was performed using primer sequences as reported.^{18,19} Normal tissues from the same patients were used as a reference. The reaction conditions were as follows: 12.5 µL of HotStart Taq PCR Master Mix (Qiagen, Germany), 10 pmol of each primer, 100 ng of template DNA, and distilled water up to 25 µL. Amplification program for all fragments, except the marker D3S666, consisted of denaturation at 95°C for 15 min, then 40 cycles of denaturation at 95°C for 1 min, annealing at 55°C for 1 min, and extension at 72°C for 1 min. The program was finished by 72°C incubation for 7 min. Annealing temperature for fragment D3S666 was 58°C. PCR products of the *VHL* gene were purified with Montage PCR Centrifugal Filter Devices (Millipore, USA) and sequenced using a Big Dye Terminator Sequencing kit (PE/Applied Biosystems, USA). Samples were then run on an automated sequencer (ABI Prism 310; PE/Applied Biosystems) at a constant voltage of 11.3 kV for 20 min. PCR products of STR markers were mixed with a size marker and run on an automated sequencer (ABI Prism 310; PE/Applied Biosystems) at a constant voltage of 15 kV for 28 min.

Genomic DNA was isolated from three 5 µm thick paraffin sections of each renal carcinoma sample using the Ex-Wax DNA Extraction Kit (Chemicon International, USA) according to the manufacturer's instructions. Bidirectional sequencing of PCR products was performed using an ABI Prism BigDye terminators v3.1 cycle sequencing kit (Applied Biosystems), and sequences were run on an Applied Biosystems 3130 Genetic Analyzer and compared with the reference sequence CCDS 2597.1. The PCR amplicon carrying the mutation was subcloned into a pGEM-T Easy vector (Promega, USA), transformed in competent DH5α cells and plated onto LB agar with ampicillin and X-gal selection. Then, 12 distinct blank (white) colonies were chosen, plasmid DNA was extracted and submitted for amplification and sequencing of *VHL* exon 3 as described above.

Methylation-specific multiplex ligation-dependent probe amplification (MS-MLPA) and CpG methylation analysis

Microdissection of tissues from the five FFPE kidney tumours was performed manually. Genomic DNA extracted from the three samples was subjected to MS-MLPA using ME001-0808-C1 and ME002-0809-B1 probemixes (MRC-Holland, The Netherlands) with 20–100 ng of DNA per sample. The standard MS-MLPA-protocol was employed.²⁰ Both probemixes contained one specific MLPA probe for the exon 1 of *VHL* gene that has a recognition site for a CpG methylation-sensitive endonuclease HhaI. The MS-MLPA product fragments were analysed by an ABI model 3130 capillary sequencer (Applied Biosystems, The Netherlands) using Genescan-ROX 500 size standards. As the same probemixes are intended to detect both copy number and methylation changes of the target genes simultaneously, both methylation and copy number status was analysed using Coffalyser software (MRC-Holland). The data were first normalised by dividing the peak area of a single probe by a cumulative peak area of all control probes (not degraded by HhaI). Then, the normalised peaks from the HhaI digestion reaction were compared to the normalised peaks from the undigested control reaction. Final methylation value for each sample was obtained by subtracting the background methylation values of the control samples (male and female DNA samples; Promega). The following criteria were used for determining the methylation status: 0.00–0.25 (absent), 0.25–0.50 (mild), 0.50–0.75 (moderate), and >0.75 (extensive methylation). For copy number analysis the following cut-off values were used: <0.7 and >1.3 gain. One DNA sample (labelled 8656) was excluded from the analysis due to the low amount of DNA and for another sample (labelled 10684) we were able to include only results using

ME002-0809-B1 probemix as no DNA was available for the further analysis using the ME-001-0808 mix.

TCEB1 mutation analysis

TCEB1 gene Y79 and A100 hotspots were analysed by Sanger sequencing (Cases 1–5). PCR products were purified using Agencourt AMPure XP magnetic beads (Beckman Coulter, USA) and labelled with Big Dye Terminator v3.1 (Applied Biosystems, Italy). Agencourt CleanSEQ magnetic beads (Beckman Coulter) were used for post-labelling DNA fragment purification, and sequence analysis was performed on an Applied Biosystems 3130xl Genetic Analyzer.

RESULTS

Clinical and pathological findings

The patients were nine males and five females, with a mean age of 61 years (range 46–77 years). All tumours were well circumscribed, with a mean diameter of 2.4 cm (range 1.2–4.0 cm). All cases were pT1a. The clinical and pathological data of the cases are summarised in Table 1. Macroscopically, one tumour (Case 5) exhibited a predominantly solid and greyish appearance, while the other 13 showed a variable cystic and solid morphology (Fig. 1 and 2). No necrotic foci were seen. One tumour (Case 3) was yellow with a solid-microcystic appearance reminiscent of a conventional clear cell RCC. Microscopically, tumours showed encapsulation with differing architectural patterns as summarised in Table 2. The papillary pattern was unique in that it occurred secondarily within enlarged tubules and cysts. Other architectural patterns were also present. These consisted of branching tubules similar to benign prostatic acini, and tubulo-glandular structures of variable sizes and shape, sometimes with ill-formed lumina imparting a solid appearance. Variable sized cysts were also seen, predominantly at the periphery of the tumour. All tumour cells had clear cytoplasm with nuclei aligned circumferentially, resembling secretory endometrium (Fig. 2E–H). The nuclei of all cases were predominantly low grade (ISUP nucleolar grade 1 or 2) (Fig. 3A–D). The stroma was hyalinised although occasionally fibroelastomatous areas were also seen. Necrosis, mitotic activity, vascular invasion, or sarcomatoid change was not observed in any case.

Immunohistochemical findings

Immunohistochemical findings are summarised in Table 3 and Fig. 3. Half of the cases were positive for CD10, ranging from 5% to 70% of neoplastic cells, and there was diffuse positivity for CK7 in 70–100% of cells. CK AE1-AE3 expression was seen in 100% of the neoplastic cells in all cases. SLC2A1 (GLUT1) and CAIX displayed variable intensity of expression in all, and in all but one case, respectively (one case not available for CAIX). Cytokeratin 34βE12 and CK14 showed an equivalent pattern of staining as they were expressed in the same 12 cases (12/14, 86%); Cases 3 and 6 were completely negative for both markers (Fig. 3E–H). CK1 and CK10 were constantly negative while CK5 showed positivity in four cases (percentages variable from 10 to 80%). Alpha-methylacyl-CoA racemase (P504S), HMB-45, cathepsin k, and oestrogen and progesterone receptors were constantly negative. S100A1 was expressed in nine of 13 cases (one case was not available), while parvalbumin showed weak immunoreactivity in 20%

Table 1 Main clinical and pathological data of the 14 cases of clear cell papillary renal cell carcinoma

Case no.	Sex	Age	Surgery	Diameter, cm	Necrosis	Grade	Follow-up, months	pT
1	F	59	Left nephrectomy	2	Absent	2	48	pT1a
2	M	70	Enucleation	1.5	Absent	2	71	pT1a
3	M	55	Enucleation	4	Absent	1	83	pT1a
4	M	55	Right nephrectomy	3	Absent	2	122	pT1a
5	F	61	Enucleation	3.4	Absent	2	141	pT1a
6	F	64	Enucleation	1.6	Absent	1	54	pT1a
7	M	77	Enucleation	3	Absent	1	64	pT1a
8	M	72	Enucleation	1.8	Absent	1	106	pT1a
9	M	50	Enucleation	1.6	Absent	2	129	pT1a
10	M	61	Enucleation	3.8	Absent	1	137	pT1a
11	F	64	Enucleation	3.2	Absent	2	75	pT1a
12	M	68	Enucleation	2.1	Absent	2	24	pT1a
13	F	51	Enucleation	1.2	Absent	2	38	pT1a
14	M	46	Enucleation	1.5	Absent	2	27	pT1a

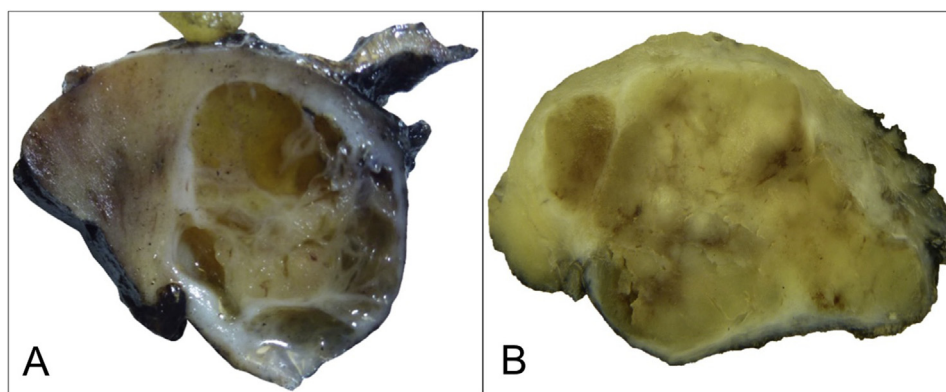

**Fig. 1** Macroscopically, (A) Case 4 showed cystic and focally solid morphology, whereas (B) Case 5 exhibited a predominantly solid and white-mahogany brown appearance.

and 10% of the neoplastic cells in Cases 10 and 13, respectively. The stroma of the tumours showed focal positivity for alpha-smooth muscle actin in 12 of 14 cases, whereas there was complete negativity in the remaining two tumours. Only two of 150 clear cell RCC cases (1%) of the TMAs stained weakly positive for 34βE12 and CK14. We previously stained the same 150 conventional clear cell RCCs for CK7 and found it positive in 36 of 150 (24%) of the cases.

Western blot results

Two cases (Cases 2 and 4) revealed the appropriate positive band referring to CK14, respectively positive at immunohistochemistry in 60% and 40% of neoplastic cells. One case (Case 3) did not express the protein band, and was negative at immunohistochemistry. One case (Case 5) did not show evidence of the protein band but expression was observed in up to 40% of neoplastic cells at immunohistochemistry. The remaining two cases showed faint protein bands (Cases 10 and 14). Eight of 10 conventional clear cell RCCs were negative and two tumours showed a weak positive band.

aCGH results

We did not observe any gene copy number alterations in four of five cases analysed. DNA copy number changes were found in one tumour (Case 3) that showed deletions in chromosomes 3 (3p26.3q23, 3q25.1q25.2 and 3q25.32q26.2) and 6 (6q15q27) (Fig. 4, Table 4).

FISH findings

We analysed five cases by FISH.

Locus specific sub-telomeric 3p probe

Single, double and three or more fluorescent signals, respectively, were shown in neoplastic epithelial nuclei as follows: Case 1, 33%, 58% and 9%; Case 2, 34%, 61% and 5%; Case 3, 31%, 65% and 3%; Case 4, 35%, 59% and 6%; Case 5, 39%, 55% and 6%.

Centromeric chromosome 3 probe

Single, double and three or more fluorescent signals, respectively, were shown in neoplastic epithelial nuclei as follows: Case 1, 29%, 61% and 10%; Case 2, 35%, 62% and 3%; Case 3, 11%, 69% and 20%; Case 4, 44%, 53% and 9%; Case 5, 35%, 60% and 5%. The value of the ratio of the normal renal parenchyma + 3SD set to 1.03 + 3SD 0.05 = 1.19. The ratio was 1.02 in Case 1 (not deleted), 1.09 in Case 2 (not deleted), 1.18 in Case 3 (not deleted), 1.12 in Case 4 (not deleted) and 1.02 in Case 5 (not deleted). All five tumours showed no gains of chromosomes 7 and 17 with single signals ranging from 33 to 43, double signals from 53 to 61 and more than two signals from 5 to 15, respectively.

VHL gene mutation

No mutation of coding sequence of the *VHL* gene was found in epithelial neoplastic components in four of five cases,

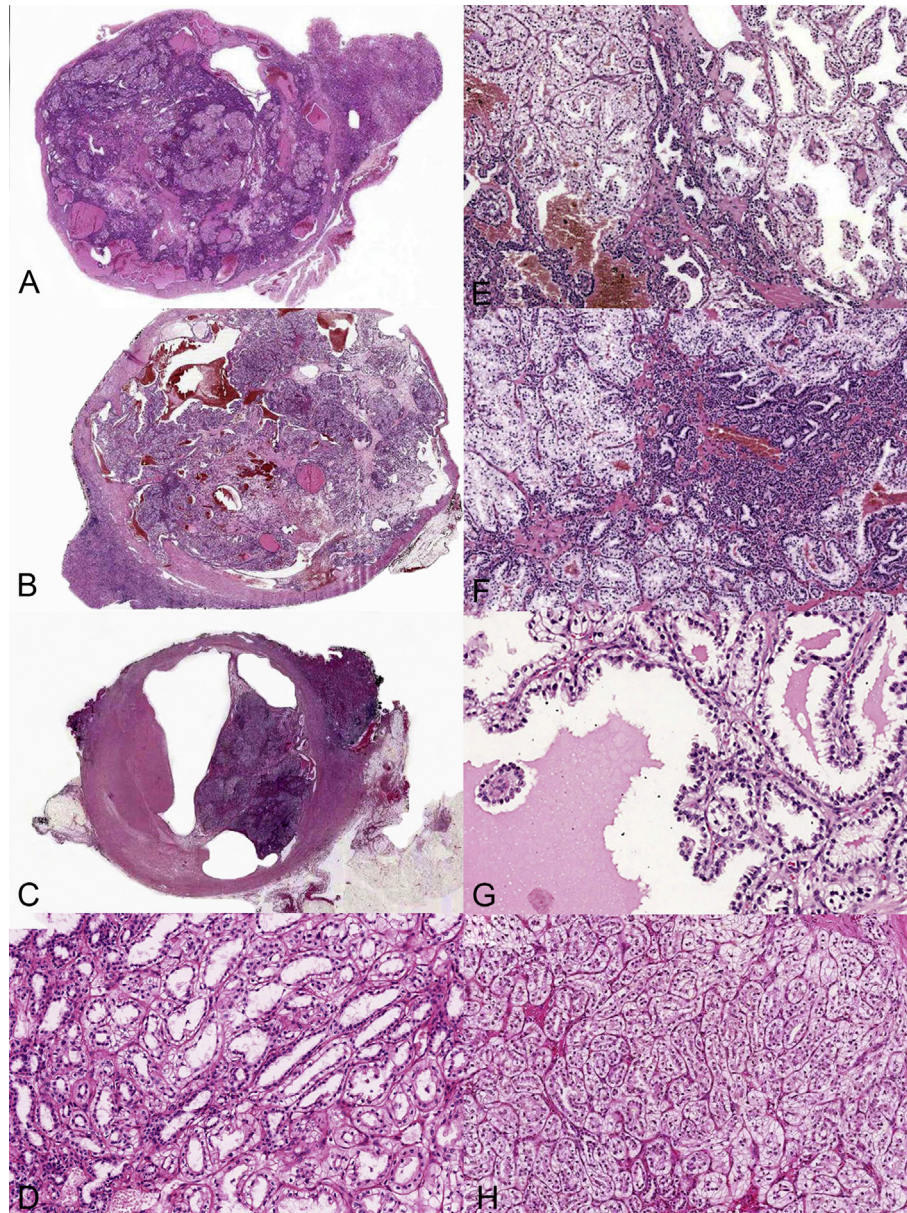

Fig. 2 The tumours show a variable cystic and solid morphology (A, Case 2; B, Case 3; C, Case 4; D, Case 5). They exhibit different architectural patterns, including tubulo-glandular structures intermixed with areas composed of branching tubules (E, Case 2; F, Case 3), cystic and papillary structures (G, Case 4) and homogeneous tubulo-glandular structures (H, Case 5).

whereas one tumour (Case 3) showed a deletion in exon 1 (c.213del) (Table 4).

MLPA findings on methylation and copy number status of *VHL*

MS-MLPA analysis of FFPE tissue DNA samples showed absent or mild methylation of *VHL* gene; the copy number of *VHL* gene was stable in all five analysed cases (Table 5).

***TCEB1* gene mutation**

No mutation of coding sequence of the *TCEB1* gene was found in any tumour.

DISCUSSION

In this study we have demonstrated that: (1) the distinction between CCPRCC and low malignant potential multicystic

RCC or conventional clear cell RCC, on the basis of morphological features, can be difficult; (2) the immunohistochemical expression of CK7 is necessary, but not sufficient to identify CCPRCC; (3) the immunoreactivity for 34 β E12, in part due to the presence of CK14 in the neoplastic cells, can be extremely useful for identifying this tumour; (4) FISH can verify the presence of gains of chromosome 7 and 17 to differentiate CCPRCC from papillary RCC with clear cell changes, but it is not discriminatory when evaluating 3p status in differentiating this tumour from low malignant potential multicystic RCC or conventional clear cell RCC; (5) mutational analysis is the single most reliable method to differentiate rare CK7 positive conventional clear cell RCCs from CCPRCC; (6) the characteristic immunoprofile, including 34 β E12 expression, and genomic signature, absence of 3p abnormalities, are observed in the entire morphological spectrum of CCPRCCs; (7) CCPRCC lacks

Table 2 Frequency of different architectural pattern in the five cases selected for molecular analysis

Case no.	Architectural patterns (%)			
	Papillary	Branching tubules	Tubulo-glandular	Cystic
1	60	0	10	30
2	30	50	10	10
3	20	30	45	5
4	40	10	0	50
5	10	0	90	0

TCEB1 mutation. Although CCPRCC was initially described as a multicystic neoplasm with a prominent papillary architecture and composed of cells with clear cytoplasm, subsequent series of this tumour have shown a broader spectrum of morphological features. Aydin *et al.* and Williamson *et al.*

highlighted that the papillary component is present only in 81% and 65% of cases, emphasising the branched tubular pattern, rather than the papillary pattern, as a distinctive morphological characteristic. This latter aspect, however, was often missing in tumours with a prominent cystic component.^{3,21} These data underscore the difficulties that may be encountered in distinguishing this tumour from papillary RCC with prominent clearing of cytoplasm,²¹ as well as low malignant potential multicystic clear cell and conventional clear cell RCC. Such difficulty has been clearly demonstrated by Williamson *et al.* who reported that 14 CCPRCCs were identified from 469 RCC resections performed from 2004 to 2006 and that the majority of these tumours were originally diagnosed as clear cell RCC.⁹ Their work reinforced the notion that there can be substantial morphological overlap between CCPRCC and conventional clear cell RCCs as only a single tumour with an original diagnosis of papillary RCC

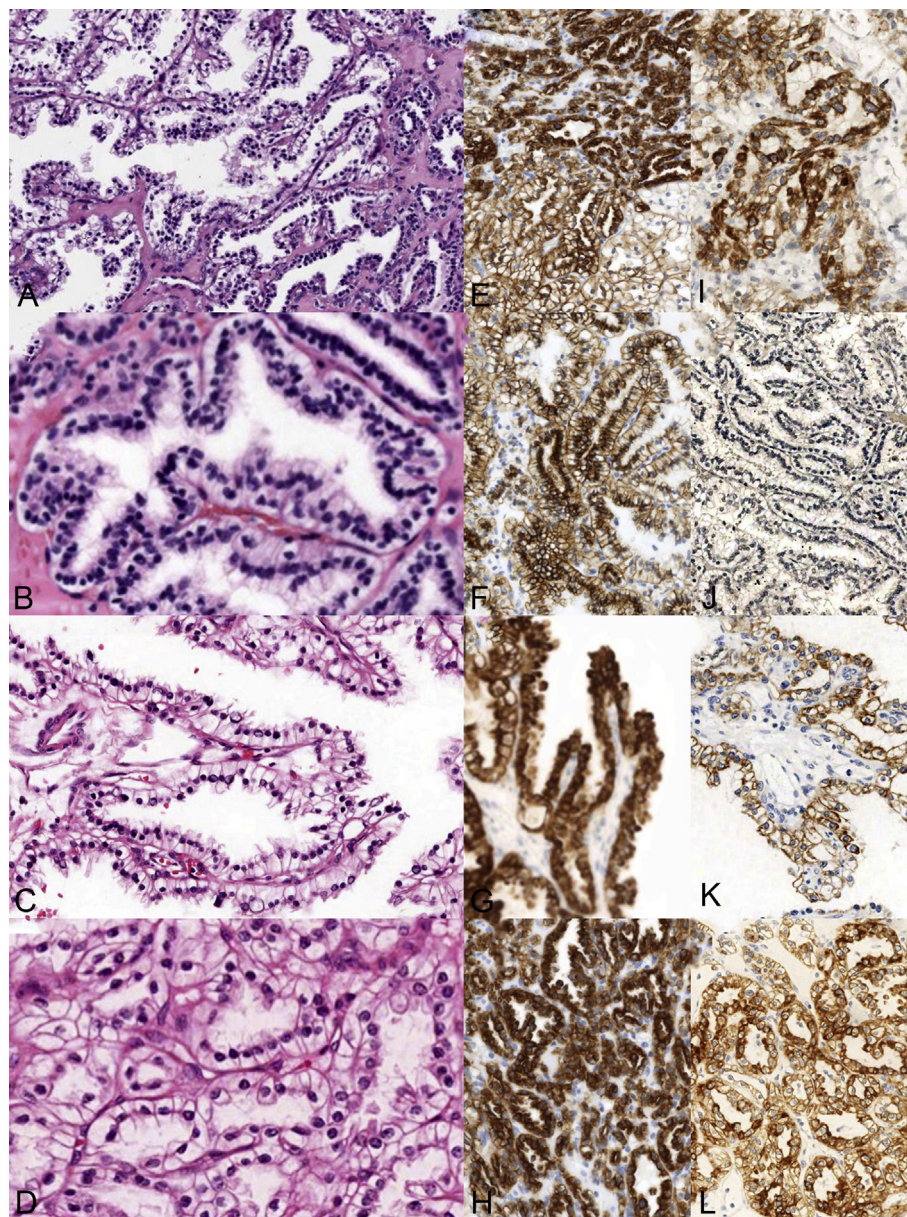

Fig. 3 The branching tubules display similar features to benign prostatic acini (A, Case 2; B, Case 3); all tumour cells show clear cytoplasm with nuclei aligned circumferentially, resembling secretory endometrium. The nuclei are predominantly low-grade (C, Case 4; D, Case 5). Diffuse expression of CK7 (E, Case 2; F, Case 3; G, Case 4; H, Case 5); 34βE12 positivity (I, Case 2) and negativity (J, Case 3); immunoreactivity of CK14 (K, Case 4; L, Case 5).

Table 3 Immunohistochemical findings of the 14 cases of clear cell papillary renal cell carcinoma

Case no.	CK7	CD10	AMACR	CAIX	GLUT-1	PV	S100A1	HMB45	CAT K	SMA	DES	AE1-AE3	34βE12	CK14	CK5	CK1	CK10	ER	PR
1	80	Neg	Neg	50	50	Neg	Neg	Neg	Neg	60	Neg	80	60	30	Neg	Neg	Neg	NA	NA
2	100	10	Neg	60	30	Neg	Neg	Neg	NA	70	Neg	80	100	60	80	Neg	Neg	Neg	Neg
3	70	70	Neg	10	80	Neg	10	Neg	Neg	10	Neg	70	Neg	Neg	Neg	Neg	Neg	Neg	Neg
4	80	Neg	Neg	90	90	Neg	30	NA	Neg	30	Neg	90	20	40	Neg	Neg	Neg	Neg	Neg
5	90	40	Neg	40	40	Neg	50	Neg	Neg	60	Neg	60	80	40	30	Neg	Neg	Neg	Neg
6	80	Neg	Neg	30	50	Neg	Neg	Neg	NA	10	Neg	70	Neg	Neg	Neg	Neg	Neg	Neg	Neg
7	100	Neg	Neg	50	70	NA	NA	Neg	NA	30	Neg	80	80	60	Neg	Neg	Neg	Neg	Neg
8	100	Neg	Neg	NA	NA	Neg	60	Neg	Neg	Neg	Neg	80	80	80	Neg	Neg	Neg	Neg	Neg
9	90	Neg	Neg	30	70	Neg	Neg	Neg	Neg	Neg	Neg	80	30	30	Neg	Neg	Neg	Neg	Neg
10	90	Neg	Neg	60	90	20	10	Neg	Neg	30	Neg	70	60	20	Neg	Neg	Neg	Neg	Neg
11	90	10	Neg	90	70	Neg	70	Neg	Neg	70	Neg	100	90	60	10	Neg	Neg	Neg	Neg
12	70	40	Neg	90	60	Neg	60	Neg	Neg	80	Neg	80	80	70	Neg	Neg	Neg	NA	NA
13	80	50	Neg	90	60	10	90	NA	Neg	40	Neg	70	80	50	10	Neg	Neg	Neg	Neg
14	70	10	Neg	90	50	Neg	80	NA	Neg	70	Neg	90	30	20	Neg	Neg	Neg	NA	NA

AMACR, alpha-methylacyl-CoA racemase (P504S); CAIX, carbonic anhydrase IX; CAT K, cathepsin K; CK, cytokeratin; DES, desmin; ER, oestrogen receptor; NA, not applicable; PR, progesteron receptor; PV, parvalbumin; SMA, smooth muscle actin.
Results of desmin and SMA are referred to the intratumoural stroma.

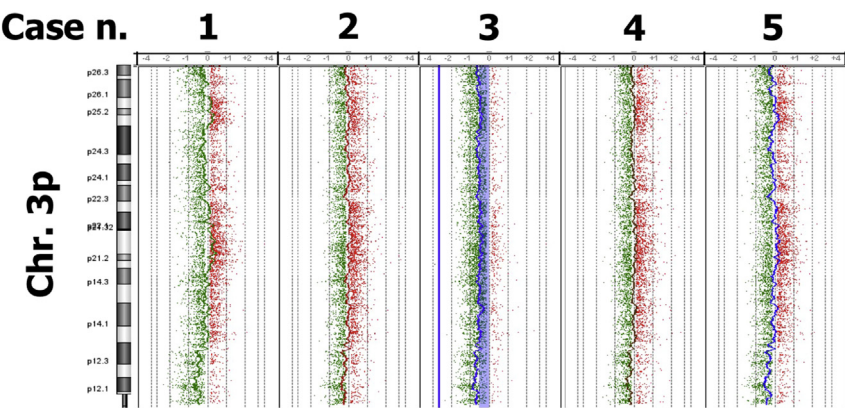

Fig. 4 Array CGH results in five cases initially diagnosed as clear cell papillary renal cell carcinoma with microscopic features representative of the morphological spectrum described so far in the literature. DNA copy number changes were found in only one tumour (Case 3) that presented deletions in chromosome 3 (3p26.3q23, 3q25.1q25.2 and 3q25.32q26.2) and 6 (6q15q27).

was reclassified, while only three were originally interpreted as multilocular cystic RCCs. Recently, CCPRCC-like tumours have been described in patients with or without von Hippel–Lindau disease unrelated to sporadic CCPRCC, highlighting once again the difficulties that one might encounter in distinguishing CCPRCC from conventional clear cell RCC.¹⁰ In support of the diagnostic difficulties mentioned above, one of the tumours (Case 3) that we selected as CCPRCC, based on morphological and immunophenotypical features (diffuse papillary architecture with a characteristic arrangement of the nuclei, as well as the presence of branched tubules and CK7 positivity), proved to be a conventional clear cell RCC with alterations of 3p identified by aCGH and *VHL* mutation. This tumour showed a strong and diffuse immunoreactivity for CK7 (70% of the neoplastic cells), a marker currently considered as extremely useful for differentiating CCPRCC from clear cell RCC.^{2,5} Although the majority of clear cell RCCs lack CK7 immunorexpression, some cases have been reported to be positive for this marker. We performed a literature search encompassing a total of 391 cases of clear cell RCC and found that 44 (12%) expressed CK7.^{22–25} Moreover, in our hands we have demonstrated this immunoreactivity in 24% of clear cell RCC. Finally, Williamson and Cheng have reported a group of clear cell

RCCs with borderline features of clear cell RCC, including cytokeratin 7 expression in 18 of 22 and 34βE12 in seven of 21.²⁶
As we demonstrated here, this might lead to misdiagnosis, even in the presence of morphological features typical of CCPRCC. 34βE12 is an antibody that recognises different high molecular weight cytokeratins including CK1, 5, 10 and 14; interestingly, we found 34βE12 to be positive in all but two cases (12/14), one of these being the CK7 positive clear cell RCC case. Of note, only in 2011 was it initially reported that 34βE12 immunorexpression was observed in CCPRCC, and only recently Brimo *et al.*²⁷ and Aron *et al.*¹² reported additional CCPRCC with such positivity (Table 6). Aron *et al.* showed 41 of 42 cases with immunorexpression of 34βE12.¹² Rohan *et al.* showed seven of nine (78%) of their CCPRCC cases to be positive for this marker; on the other hand, 34βE12 immunostain was not detected in any of their clear cell RCC tested (0/11).⁵ In our control group accounting for 150 clear cell RCCs, only two cases (1%) showed positivity for this marker. In order to better understand which specific cytokeratin is most responsible for the observed 34βE12 positivity in CCPRCC, we evaluated the immunorexpression of CK1, CK5, CK10 and CK14 separately. We found that, among these molecules, CK14 followed by CK5

Table 4 Synthesis of molecular findings of the five cases initially diagnosed as clear cell papillary renal cell carcinoma with microscopic features representative of the morphological spectrum described so far in the literature

Case no.	aCGH	Chr 3p	Ratio 3/3p	Chr 7	Chr 17	VHL status
1	Normal status	Disomy	1.02	Disomy	Disomy	WT
2	Normal status	Disomy	1.09	Disomy	Disomy	WT
3	3p26.3q23, 3q25.1q25.2, 3q25.32q26.2, 6q15q27	Disomy	1.18	Disomy	Disomy	Deletion in exon 1 (c.213del)
4	Normal status	Disomy	1.12	Disomy	Disomy	WT
5	Normal status	Disomy	1.02	Disomy	Disomy	WT

Findings from three different molecular methods investigating chromosomal imbalances: array comparative genomic hybridisation (aCGH), chromosomes 3p, 7 and 17 status (fluorescence *in situ* hybridisation; FISH) and *VHL* status (gene sequencing).

Table 5 Methylation status and gene copy number of the five cases initially diagnosed as clear cell papillary renal cell carcinoma with microscopic features representative of the morphological spectrum described so far in the literature

Case no.	Methylation status		Copy number	
	Gene (mapview position)			
	VHL (03-010158426)	VHL (03-010158544)	VHL (03-010158426)	VHL (03-010158544)
1	0.00	0.00	1.16	1.05
2	0.11	0.28	1.14	1.08
3	0.00	0.00	0.75	0.89
4	0.00	0.00	0.99	1.03
5	0.00	0.08	1.01	0.92

Table 6 CK34βE12 immunoexpression in clear cell papillary renal cell carcinoma

Authors	Year of publication	No. cases	CK34βE12 immunoprofiling
Tickoo <i>et al.</i>	2006	15	IHC not performed
Gobbo <i>et al.</i>	2008	5	CK34βE12 not performed
Mai <i>et al.</i>	2008	10	CK34βE12 not performed
Lopez <i>et al.</i>	2010	12	0/12
Aydin <i>et al.</i>	2010	33	CK34βE12 not performed
Adam <i>et al.</i>	2011	24	CK34βE12 not performed
Wolfe <i>et al.</i>	2011	1	CK34βE12 not performed
Rohan <i>et al.</i>	2011	9	7/9 (78%)
Park <i>et al.</i>	2012	15	CK34βE12 not performed
Bhatnagar <i>et al.</i>	2012	14	CK34βE12 not performed
Cui <i>et al.</i>	2013	20	CK34βE12 not performed
Williamson <i>et al.</i>	2013	34	CK34βE12 not performed
Shi <i>et al.</i>	2013	11	CK34βE12 not performed
Fisher <i>et al.</i>	2014	17	CK34βE12 not performed
Rao <i>et al.</i>	2014	3	CK34βE12 not performed
Zhou <i>et al.</i>	2014	12	CK34βE12 not performed
Alexiev <i>et al.</i>	2014	5	5/5 (100%)
Alexiev <i>et al.</i>	2014	28	28/28 (100%)
Leroy <i>et al.</i>	2014	42	CK34βE12 not performed
Lawrie <i>et al.</i>	2014	17	CK34βE12 not performed
Deml <i>et al.</i>	2015	27	CK34βE12 not performed
Yan <i>et al.</i>	2015	6	CK34βE12 not performed
Diolombi <i>et al.</i>	2015	58	CK34βE12 not performed
Brimo <i>et al.</i>	2015	9	9/9 (100%)
Aron <i>et al.</i>	2015	45	43/45 (96%)
Martignoni <i>et al.</i>	This study	14	12/13 (92%)

IHC, immunohistochemistry.

are the most highly immunoexpressed high molecular weight cytokeratins in CCPRCC; these results are more likely to be verified by western blot analysis rather than immunohistochemical analysis. We also evaluated the expression of CK14

in TMAs containing 150 cases of conventional clear cell RCC and only the two cases positive for 34βE12 expressed CK14. Therefore, we suggest that applying 34βE12 to the immunohistochemical panel for diagnosing CCPRCC might be useful for distinguishing the latter from conventional clear cell RCC. Although FISH analysis is an extremely valuable aid for discriminating the different RCC histotypes, this is not always the case for CCPRCC versus clear cell RCC.^{5,15} In fact, in the tumour that we reclassified as clear cell RCC, only aCGH and gene sequencing allowed us to detect chromosomal imbalances and *VHL* alteration. However, FISH analysis remains a precise tool for detection of chromosome 7 and 17 gains, thus permitting the distinction between CCPRCC and papillary RCC. Interestingly, after the reclassification of our Case 3 as clear cell RCC, we went back to the diagnostic report of this tumour where it was described as a solid and microcystic yellowish lesion typical of clear cell RCC, which was in contrast to the gross characteristics of the other tumours in our series. Finally, Hakimi *et al.*¹⁴ have recently reported that at least part of the so called RCC with angioleiomyoma-like stroma^{28,29} which shows overlapping morphological and immunophenotypical features with CCPRCC, carries mutations in *TCEB1*, a gene that contributes to the *VHL* complex to ubiquitinate hypoxia-inducible factor. We confirmed their data regarding the absence of *TCEB1* mutations in CCPRCC. Distinguishing CCPRCC from clear cell RCC is important, since the former has yet to be reported as having a malignant potential in cases with extensive genetic studies. As we noted above, despite having often distinctive morphological and immunohistochemical characteristics, these two entities can show overlapping features in few cases, resulting in diagnostic errors. In this study we have demonstrated that CK7 positivity and FISH evaluation for 3p deletion, although

frequently useful, might not be sufficient for distinguishing CCPRCC from conventional clear cell RCC in a minority cohort. In view of this we propose the use of 34 β E12 to improve diagnostic accuracy in this differential diagnosis. and *VHL* mutation analysis should be considered the gold standard to evaluate cases characterised by chromosome 3p deletion associated with both CK7 and 34 β E12 expression.

Conflicts of interest and sources of funding: Internal Funding from Department of Pathology and Diagnostics, Anatomic Pathology, University of Verona (GM, MB, FUR 2014) has been used in part for study-related facilities. The authors state there are no conflicts of interest to disclose.

Address for correspondence: Prof Guido Martignoni, Department of Pathology and Diagnostics, Anatomic Pathology, University and Hospital Trust of Verona, P. le L. Scuro n. 10, 37134, Verona, Italy. E-mail: guido.martignoni@univr.it

References

1. Tickoo SK, dePeralta-Venturina MN, Harik LR, *et al.* Spectrum of epithelial neoplasms in end-stage renal disease: an experience from 66 tumor-bearing kidneys with emphasis on histologic patterns distinct from those in sporadic adult renal neoplasia. *Am J Surg Pathol* 2006; 30: 141–53.
2. Gobbo S, Eble JN, Grignon DJ, *et al.* Clear cell papillary renal cell carcinoma: a distinct histopathologic and molecular genetic entity. *Am J Surg Pathol* 2008; 32: 1239–45.
3. Aydin H, Chen L, Cheng L, *et al.* Clear cell tubulopapillary renal cell carcinoma: a study of 36 distinctive low-grade epithelial tumors of the kidney. *Am J Surg Pathol* 2010; 34: 1608–21.
4. Zhou H, Zheng S, Truong LD, *et al.* Clear cell papillary renal cell carcinoma is the fourth most common histologic type of renal cell carcinoma in 290 consecutive nephrectomies for renal cell carcinoma. *Hum Pathol* 2014; 45: 59–64.
5. Rohan SM, Xiao Y, Liang Y, *et al.* Clear-cell papillary renal cell carcinoma: molecular and immunohistochemical analysis with emphasis on the von Hippel-Lindau gene and hypoxia-inducible factor pathway-related proteins. *Mod Pathol* 2011; 24: 1207–20.
6. Wolfe A, Dobin SM, Grossmann P, *et al.* Clonal trisomies 7,10 and 12, normal 3p and absence of *VHL* gene mutation in a clear cell tubulopapillary carcinoma of the kidney. *Virchows Arch* 2011; 459: 457–63.
7. Adam J, Couturier J, Molinie V, *et al.* Clear-cell papillary renal cell carcinoma: 24 cases of a distinct low-grade renal tumour and a comparative genomic hybridization array study of seven cases. *Histopathology* 2011; 58: 1064–71.
8. Cheng L, Williamson SR, Zhang S, *et al.* Understanding the molecular genetics of renal cell neoplasia: implications for diagnosis, prognosis and therapy. *Expert Rev Anticancer Ther* 2010; 10: 843–64.
9. Williamson SR, Eble JN, Cheng L, *et al.* Clear cell papillary renal cell carcinoma: differential diagnosis and extended immunohistochemical profile. *Mod Pathol* 2013; 26: 697–708.
10. Williamson SR, Zhang S, Eble JN, *et al.* Clear cell papillary renal cell carcinoma-like tumors in patients with von Hippel-Lindau disease are unrelated to sporadic clear cell papillary renal cell carcinoma. *Am J Surg Pathol* 2013; 37: 1131–9.
11. Petersson F, Grossmann P, Hora M, *et al.* Renal cell carcinoma with areas mimicking renal angiomyoadenomatous tumor/clear cell papillary renal cell carcinoma. *Hum Pathol* 2013; 44: 1412–20.
12. Aron M, Chang E, Herrera L, *et al.* Clear cell-papillary renal cell carcinoma of the kidney not associated with end-stage renal disease: clinicopathologic correlation with expanded immunophenotypic and molecular characterization of a large cohort with emphasis on relationship with renal angiomyoadenomatous tumor. *Am J Surg Pathol* 2015; 39: 873–88.
13. Deml KF, Schildhaus HU, Comperat E, *et al.* Clear cell papillary renal cell carcinoma and renal angiomyoadenomatous tumor: two variants of a morphologic, immunohistochemical, and genetic distinct entity of renal cell carcinoma. *Am J Surg Pathol* 2015; 39: 889–901.
14. Hakimi AA, Tickoo SK, Jacobsen A, *et al.* TCEB1-mutated renal cell carcinoma: a distinct genomic and morphological subtype. *Mod Pathol* 2015; 28: 845–53.
15. Brunelli M, Fiorentino M, Gobbo S, *et al.* Many facets of chromosome 3p cytogenetic findings in clear cell renal carcinoma: the need for agreement in assessment FISH analysis to avoid diagnostic errors. *Histol Histopathol* 2011; 26: 1207–13.
16. Cossu-Rocca P, Eble JN, Delahunt B, *et al.* Renal mucinous tubular and spindle carcinoma lacks the gains of chromosomes 7 and 17 and losses of chromosome Y that are prevalent in papillary renal cell carcinoma. *Mod Pathol* 2006; 19: 488–93.
17. Brunelli M, Eble JN, Zhang S, *et al.* Metanephric adenoma lacks the gains of chromosomes 7 and 17 and loss of Y that are typical of papillary renal cell carcinoma and papillary adenoma. *Mod Pathol* 2003; 16: 1060–3.
18. van Houwelingen KP, van Dijk BA, Hulsbergen-van de Kaa CA, *et al.* Prevalence of von Hippel-Lindau gene mutations in sporadic renal cell carcinoma: results from The Netherlands cohort study. *BMC Cancer* 2005; 5: 57.
19. Choueiri TK, Vaziri SA, Jaeger E, *et al.* von Hippel-Lindau gene status and response to vascular endothelial growth factor targeted therapy for metastatic clear cell renal cell carcinoma. *J Urol* 2008; 180: 860–5.
20. Nygren AO, Ameziane N, Duarte HM, *et al.* Methylation-specific MLPA (MS-MLPA): simultaneous detection of CpG methylation and copy number changes of up to 40 sequences. *Nucleic Acids Res* 2005; 33: e128.
21. Williamson SR, Halat S, Eble JN, *et al.* Multilocular cystic renal cell carcinoma: similarities and differences in immunoprofile compared with clear cell renal cell carcinoma. *Am J Surg Pathol* 2012; 36: 1425–33.
22. Skinnider BF, Folpe AL, Hennigar RA, *et al.* Distribution of cytokeratins and vimentin in adult renal neoplasms and normal renal tissue: potential utility of a cytokeratin antibody panel in the differential diagnosis of renal tumors. *Am J Surg Pathol* 2005; 29: 747–54.
23. Pan CC, Chen PC, Ho DM. The diagnostic utility of MOC31, BerEP4, RCC marker and CD10 in the classification of renal cell carcinoma and renal oncocytoma: an immunohistochemical analysis of 328 cases. *Histopathology* 2004; 45: 452–9.
24. Ohta Y, Suzuki T, Shiokawa A, *et al.* Expression of CD10 and cytokeratins in ovarian and renal clear cell carcinoma. *Int J Gynecol Pathol* 2005; 24: 239–45.
25. Kim MK, Kim S. Immunohistochemical profile of common epithelial neoplasms arising in the kidney. *Appl Immunohistochem Mol Morphol* 2002; 10: 332–8.
26. Williamson SR, Cheng L. Do clear cell papillary renal cell carcinomas occur in patients with von Hippel-Lindau disease? *Hum Pathol* 2015; 46: 340–1.
27. Brimo F, Atallah C, Li G, *et al.* Cystic clear cell papillary renal cell carcinoma: is it related to multilocular clear cell cystic neoplasm of low malignant potential? *Histopathology* 2016; 68: 666–72.
28. Williamson SR, Cheng L, Eble JN, *et al.* Renal cell carcinoma with angioleiomyoma-like stroma: clinicopathological, immunohistochemical, and molecular features supporting classification as a distinct entity. *Mod Pathol* 2015; 28: 279–94.
29. Martignoni G, Brunelli M, Segala D, *et al.* Renal cell carcinoma with smooth muscle stroma lacks chromosome 3p and *VHL* alterations. *Mod Pathol* 2014; 27: 765–74.