

Department of Surgery  
University of Helsinki  
Helsinki University Hospital  
Helsinki, Finland

Department of Pathology  
University of Helsinki  
Helsinki, Finland

Research Programs Unit  
Translational Cancer Biology  
University of Helsinki  
Helsinki, Finland

# **PROGNOSTIC BIOMARKERS IN GASTRIC CANCER**

**Alli Laitinen**

ACADEMIC DISSERTATION

To be presented, with the permission of the Faculty of Medicine of  
the University of Helsinki, for public examination in Lecture Room 2,  
Haartman Institute, on 5 December 2018, at 12 noon.

Helsinki 2018

**SUPERVISORS**

Professor Caj Haglund, MD, PhD  
Department of Surgery  
University of Helsinki and  
Helsinki University Hospital  
Helsinki, Finland

Camilla Böckelman, MD, PhD  
Department of Surgery  
University of Helsinki and  
Helsinki University Hospital  
Helsinki, Finland

**REVIEWERS**

Professor Tuomo Karttunen, MD, PhD  
Department of Pathology  
University of Oulu  
Oulu, Finland

Docent Vesa Koivukangas, MD, PhD  
Department of Gastrointestinal Surgery  
Oulu University Hospital  
Oulu, Finland

**OPPONENT**

Docent Paulina Salminen, MD, PhD  
Department of Surgery  
The Division of Digestive Surgery and Urology  
University of Turku  
Turku University Hospital  
Turku, Finland

ISBN 978-951-51-4640-3 (paperback)  
ISBN 978-951-51-4641-0 (PDF)  
<http://ethesis.helsinki.fi>

Unigrafia  
Helsinki 2018



# TABLE OF CONTENTS

Table of Contents .....	5
1 Original publications .....	9
2 Abstract .....	11
3 Tiivistelmä (Finnish abstract) .....	13
4 Abbreviations .....	15
5 Introduction .....	17
6 Review of the literature .....	19
6.1 Epidemiology and incidence .....	19
6.2 Etiology and risk factors .....	21
6.2.1 <i>Helicobacter pylori</i> .....	21
6.2.2 Epstein-Barr virus .....	21
6.2.3 Hereditary syndromes .....	21
6.2.4 Dietary and lifestyle factors .....	22
6.2.5 Earlier gastric surgery .....	22
6.3 Pathogenesis .....	23
6.4 Classifications .....	24
6.5 Clinical manifestations and diagnosis .....	26
6.5.1 Symptoms .....	26
6.5.2 Endoscopy .....	26
6.5.3 Preoperative staging .....	26
6.6 Treatment .....	27
6.6.1 Surgery .....	27
6.6.2 Oncological treatment .....	32
6.6.3 Early gastric cancer (EGC) and endoscopic techniques .....	33

6.7	Prognostic factors.....	34
6.7.1	TNM classification.....	34
6.7.2	Tumor location and histology .....	36
6.7.3	Biomarkers .....	36
6.8	Biomarkers in this thesis.....	36
6.8.1	PODXL.....	36
6.8.2	PROX1 .....	37
6.8.3	UCLH5 .....	38
6.8.4	MMP-8 .....	38
6.8.5	TIMP-1 .....	39
7	Aims of the study.....	41
8	Patients and methods .....	43
8.1	Patients (I-IV) .....	43
8.2	Tumor tissue specimens (I-IV) .....	44
8.3	Immunohistochemistry (I-IV).....	45
8.4	Scoring of samples (I-IV) .....	45
8.5	Serum samples (IV) .....	46
8.6	Statistical analysis (I-IV) .....	46
9	Results.....	47
9.1	Immunohistochemistry (I-IV).....	47
9.2	Association with clinicopathological characteristics (I-IV).....	48
9.3	Serum MMP-8 and TIMP-1 results (IV).....	49
9.4	Survival analysis (I-IV).....	49
9.5	Multivariable survival analysis (I-IV).....	54
10	Discussion.....	57
10.1	Biomarkers.....	57

10.1.1	PODXL .....	57
10.1.2	PROX1 .....	58
10.1.3	UCHL5 .....	59
10.1.4	MMP-8 and TIMP-1 .....	60
10.2	Strengths and limitations of study materials and methods .....	62
10.3	Future prospects .....	63
11	Conclusions .....	65
12	Acknowledgements .....	67
13	References .....	69
14	Original publications .....	93



# 1 ORIGINAL PUBLICATIONS

This thesis is based on the following original publications, which are referred to in the text by their Roman numerals (I-IV). These original publications are reprinted here with the kind permission of their copyright holders.

- I            Laitinen A, Böckelman C, Hagström J, Kokkola A, Fermér C, Nilsson O, Haglund C: Podocalyxin as a prognostic marker in gastric cancer. PLoS One 2015; 10: e0145079.
- II           Laitinen A, Böckelman C, Hagström J, Kokkola A, Kallio P, Haglund C: High PROX1 expression in gastric cancer predicts better survival. PLoS One 2017; 12: e0183868.
- III          Arpalahti L<sup>\*</sup>, Laitinen A<sup>\*</sup>, Hagström J, Mustonen H, Kokkola A, Böckelman C<sup>\*\*</sup>, Haglund C<sup>\*\*</sup>, Holmberg CI<sup>\*\*</sup>: Positive cytoplasmic UCHL5 tumor expression in gastric cancer is linked to improved prognosis. PLoS One 2018; 13: e0193125.
- IV          Laitinen A, Hagström J, Mustonen H, Kokkola A, Tervahartiala T, Sorsa T, Böckelman C<sup>\*\*</sup>, Haglund C<sup>\*\*</sup>: Serum MMP-8 and TIMP-1 as prognostic biomarkers in gastric cancer. Tumor Biology 2018; 40: 1010428318799266.

<sup>\*</sup> These authors contributed equally to the study and share equal first authorship.

<sup>\*\*</sup> These authors share equal last authorship.

Publication III is included in the doctoral thesis of PhD Leena Arpalahti (University of Helsinki, 2018).





## 2 ABSTRACT

### **Background and aims**

Gastric cancer is a highly malignant disease and one of the leading causes of cancer-related mortality worldwide. The course of the disease can vary, making the accurate prediction of its progression difficult. New biomarkers could help us assess cancer aggressiveness and behavior, which would be of value when evaluating the prognosis of each individual patient with gastric cancer. Podocalyxin-like protein (PODXL) is a cell-adhesion glycoprotein associated with an aggressive tumor phenotype and a poor prognosis in several forms of cancer. Prospero homeobox protein 1 (PROX1) is a transcription factor involved in the development of various organs, and also plays an important role in colorectal cancer progression. Ubiquitin carboxyl-terminal hydrolase L5 (UCHL5) is a cysteine protease being a part of the protein homeostasis network, and is found both in healthy and in cancer tissue. Matrix metalloproteinase-8 (MMP-8) belongs to the collagenase subgroup of MMPs and is capable of degrading the extracellular matrix (ECM). MMP-8 participates in the proteolytic processing of inflammatory mediators in a wide variety of biological processes and is also associated with various diseases including cancer. Tissue inhibitor of metalloproteinase-1 (TIMP-1) is an important regulator of MMPs and the extracellular environment. The aim of this study was to evaluate the expression and prognostic value of these potential biomarkers in gastric cancer.

### **Materials and methods**

A total of 650 gastric cancer patients underwent surgery at the Department of Surgery, Helsinki University Hospital, between 1983 and 2009 were included in this study. Survival data and death-causes came from patient records, the Population Register Centre of Finland, and Statistics Finland. Two separate tissue microarray (TMA) series prepared from tumor tissue specimens from these patients were the material for immunohistochemical staining of studied antibodies. PODXL immunostaining was studied in TMA series of 337 samples. TMA series of 313 samples were utilized in immunohistochemistry of PROX1 and MMP-8. UCHL5 staining was studied in TMA series of 650 samples. The expression of these markers were evaluated and compared to clinicopathological variables and patient survival. From preoperative blood samples from 233 patients, serum levels of MMP-8 underwent determination with an immunofluorometric assay (IFMA) and TIMP-1 with enzyme-linked immunosorbent assay (ELISA).

### **Results**

PODXL positivity indicated impaired gastric cancer-specific 5-year survival compared to that of patients with PODXL negativity. The result in multivariable analysis remained significant. Patients with high PROX1 expression had significantly better cancer-specific 5-year survival than did those with low expression, a result that remained significant in multivariable analysis. Patients with

positive cytoplasmic UCHL5 tumor expression showed increased survival in the subgroups of small (<5 cm) tumors, of disease stages I-II, and of age over 66. Patients with low (<31 ng/ml) or high (>131 ng/ml) serum MMP-8 level had an unfavorable prognosis compared to those with an intermediate (31-131 ng/ml) serum level. Those patients with high ( $\geq 170$  ng/ml) serum TIMP-1 levels also had a poor prognosis, and the latter remained significant in multivariable analysis. The molar ratio of serum MMP-8 and TIMP-1 levels with low (<0.07) or high (>0.30) molar ratios predicted a worse prognosis. The prognosis remained the same despite of MMP-8 tissue immunoreactivity.

## **Conclusions**

In gastric cancer tissue, positive PODXL expression is an independent marker of poor prognosis, high cytoplasmic PROX1 expression is an independent marker of better prognosis, and positive cytoplasmic UCHL5 is linked to better prognosis in certain subgroups. For prediction of prognosis in gastric cancer, serum MMP-8 and TIMP-1 are promising biomarkers.

### 3 TIIVISTELMÄ (FINNISH ABSTRACT)

#### **Taustat ja tavoitteet**

Mahasyöpä on maailmanlaajuisesti merkittävä syöpäkuolleisuuden aiheuttaja. Taudin kulku vaihtelee sen asteesta riippuen ja ennusteen määrittäminen yksilöllisesti voi olla vaikeaa. Uudet biomarkerit saattaisivat auttaa syövän potilaskohtaisen vaikeusasteen ja käyttäytymisen ennustamisessa. Podocalyxin-like protein (PODXL) on solukalvon glykoproteiini. Aikaisemmissa tutkimuksissa sen on osoitettu liittyvän aggressiivisiin syöpäkasvaimiin sekä muutamissa syöpätyypeissä myös huonoon ennusteeseen. Prospero homeobox protein 1 (PROX1) säätelee solun perimän kopiointia eli transkriptiota. PROX1-proteiinilla on merkittävä rooli eri elinten kehityksessä, mutta sen on havaittu myös osallistuvan ainakin paksusuolisyövän kehittymiseen. Ubiquitin carboxyl-terminal hydrolase L5 (UCHL5), solun proteiinien hajotusjärjestelmän entsyymi, liittyy solujen proteiinitasapainon ylläpitämiseen poistamalla ubikitiinia proteasomisubstraateista. Terveen kudoksen lisäksi sitä on löydetty myös vaihtelevia määriä syöpäkudoksista. Matrix metalloproteinase-8 (MMP-8), eli soluväliaineen endopeptidaasi, kuuluu soluväliaineen proteiineja hajottaviin entsyymeihin. Soluväliaineen tuhoamisen lisäksi sen on osoitettu säätelevän tulehduksellisia tekijöitä useissa tautiprosesseissa sekä myös syövässä. Tissue inhibitor of metalloproteinase-1 (TIMP-1) estää metalloproteiinaasien toimintaa soluväliaineessa. Väitöskirjatutkimuksen tavoitteena oli selvittää näiden uusien biomarkerien esiintymistä mahasyövässä sekä niiden mahdollista yhteyttä potilaiden ennusteeseen.

#### **Materiaali ja menetelmät**

Aineisto käsittää 650 Helsingin seudun yliopistollisessa keskussairaalassa (HYKS) vuosien 1983 ja 2009 välisenä aikana leikattua mahasyöpäpotilasta. Potilaiden elossaolo- ja kuolinsyytiedot on kerätty potilaskertomuksista, Väestörekisterikeskuksesta sekä Tilastokeskuksesta. Kudossirublokkitekniikassa kootaan useita kudospätkiä samalle kudospätkille. Potilaiden syöpäkudospätkistä valmistettiin kaksi sarjaa, joita hyödynnettiin värjäämällä niitä tutkittujen biomarkerien vasta-aineilla. Vasta-aineiden ilmentymä arvioitiin ja tuloksia verrattiin tiedossa olleisiin kliinispatologisiin muuttujiin sekä potilaiden ennusteeseen. Neljännessä osatyössä määritettiin myös 233 potilaan verinäytteistä MMP-8:n seerumipitoisuus immunofluorometrisellä (IFMA)-menetelmällä sekä TIMP-1:n seerumipitoisuus enzyme-linked immunosorbent assay (ELISA)-menetelmällä.

#### **Tulokset**

Mahasyöpäkudoksen positiivinen PODXL-värjäytyvyys ennusti potilaideiden heikompaa 5-vuotiselossaoloennustetta verrattuna potilaisiin, joiden PODXL-värjäys jäi negatiiviseksi. Tulos osoittautui merkitseväksi myös monimuuttuja-analyyseissä. Kohtalainen tai voimakas PROX1-värjäytyvyys ennusti potilaille merkittävästi

parempaa 5-vuotiselossaoloennustetta verrattuna potilaisiin joiden värjäysvoimakkuus oli heikko tai negatiivinen ja myös tämä tulos osoittautui tilastollisesti merkitseväksi monimuuttuja-analyysissä. Syöpäsolujen sytoplasman positiivinen UCHL5-värjäytyvyys liittyi parempaan ennusteeseen potilailla joilla oli pieni kasvainkoko (<5 cm), I-II asteen syöpä tai jotka olivat yli 65-vuotiaita. Mikäli seerumin MMP-8-pitoisuus oli matala (<31 ng/ml) tai korkea (>131 ng/ml), ennusti se potilaiden huonompaa ennustetta. Potilailla, joilla oli korkea TIMP-1-seerumipitoisuus ( $\geq 170$  ng/ml), oli myös huonompi ennuste ja tämä tulos osoittautui merkitseväksi myös monimuuttuja-analyysissä. Syöpäkudoksen MMP-8-värjäytyvyydellä ei ollut yhteyttä potilaiden ennusteeseen.

### **Johtopäätökset**

Positiivinen PODXL-värjäytyvyys potilaan syöpäkudoksessa on itsenäinen huonon ennusteen merkki mahasyövässä. Sen sijaan selkeä sytoplasminen PROX1-värjäytyvyys syöpäkudoksessa liittyy potilaan parempaan ennusteeseen. Positiivinen sytoplasman UCHL5-värjäytyvyys liittyy potilaiden parempaan ennusteeseen tietyissä alaryhmissä. Seerumin MMP-8 ja TIMP-1 ovat myös lupaavia ennusteellisia biomarkkereita mahasyövässä.

## 4 ABBREVIATIONS

AJCC	American Joint Committee on Cancer
CA	Carbohydrate antigen
CEA	Carcinoembryonic antigen
CI	Confidence interval
CIN	Chromosomal instability
CSS	Cancer-specific survival
CT	Computed tomography
DUB	Deubiquitinating enzyme
EBV	Epstein-Barr virus
ECM	Extracellular matrix
EGC	Early gastric cancer
EGD	Esophagogastroduodenoscopy
EGJ	Esophagogastric junction
ELISA	Enzyme-linked immunosorbent assay
EMR	Endoscopic mucosal resection
EMT	Epithelial-to-mesenchymal transition
ESD	Endoscopic submucosal dissection
EUS	Endoscopic ultrasound
GS	Genomic stability
HDGC	Hereditary diffuse gastric cancer
H&E	Hematoxylin and eosin
HER2	Human epidermal growth factor receptor 2
HIPEC	Hyperthermic intraperitoneal chemotherapy
<i>H. pylori</i>	<i>Helicobacter pylori</i>
HR	Hazard ratio
IARC	International Agency for Research on Cancer
IFMA	Immunofluorometric assay
IQR	Interquartile range
miRNA	MicroRNA
MMP-8	Matrix metalloproteinase-8
MRI	Magnetic resonance imaging
MSI	Microsatellite instability
PET	Positron emission tomography
PODXL	Podocalyxin-like protein
PROX1	Prospero homeobox protein 1
ROC	Receiver-operating characteristic
TCGA	The Cancer Genome Atlas
TGF- $\beta$	Transforming growth factor- $\beta$
TIMP-1	Tissue inhibitor of metalloproteinase-1
TMA	Tissue microarray
TNM	Tumor, node, metastasis

UCHL5	Ubiquitin carboxyl-terminal hydrolase L5
Uch37	Ubiquitin C-terminal hydrolase 37; UCHL5
UICC	Union for International Cancer Control
WHO	World Health Organization

## 5 INTRODUCTION

Cancer is a leading cause of death worldwide, and the number of new cancer cases and deaths is estimated to rapidly increase as the populations grow and live longer and at the same time adopt lifestyle behaviors that increase cancer risk. Globally, gastric cancer is the fifth most common cancer and the third leading cause of cancer-related deaths. Its geographic and socioeconomic diversity of incidence is considerable: about 70% of gastric cancer cases occur in developing countries and about half in eastern Asia (Torre 2015). In Finland, gastric cancer is rare nowadays being responsible of about 2% of all cancers and about 4% of cancer-related deaths (Finnish Cancer Registry).

The incidence and mortality rates of gastric cancer have been substantially declining during recent decades. These changes are assumed to be attributable to the declining prevalence of *Helicobacter pylori* infection due to improved sanitation and antibiotics, better availability of fresh food with less reliance on salt-preserved food (Parkin 2006). Decline in tobacco smoking in developed countries may also have contributed to the fall in gastric cancer rates (Ladeiras-Lopes 2008, Bertuccio 2009).

Despite developments in incidence, diagnostics, and therapeutic options in recent decades, the gastric cancer prognosis still remains poor, especially at advanced stages. The basis of curative treatment is radical surgery. The prognosis is highly TNM-stage-specific with 5-year survival of 57–71% for stage I disease, 33–46% for stage II, 9–20% for stage III, and 5-year survival falls to only 4% for stage IV patients (Edge 2010). Regardless of the new treatment options such as surgery combined with perioperative chemotherapy, gastric cancer remains very difficult to control and to cure. Undoubtedly the need is to identify biomarkers that can help to improve the individual patient's prognosis, and thereby improve choice of the best treatment options.

Gastric cancer is not a single disease, it is now clear that it is multifactorial and highly molecularly diverse. Recently, The Cancer Genome Atlas has described a new classification of four molecular subtypes of gastric cancer (Cancer Genome Atlas Research Network 2014). The subtypes are enriched for selected molecular abnormalities, potentially guiding patient stratification and targeting key pathways driving the tumor in each individual patient.

Biomarkers, particularly tumor markers, may be useful in the early detection of tumors, in assessment of the extent of tumor growth or spread, or in identification of tumor recurrence. They are expressed by the tumor itself or by the host in response to the tumor. Tumor markers may be reactive molecules detected from bodily fluids or tissues and ideally should be both sensitive and specific for the detection of cancer, with a methodology sufficient simple and cost-effective; they should identify



tumor recurrence after treatment and help to determine prognosis and an individual treatment plan for each cancer patient.

This thesis consists of studies on a set of novel, promising prognostic biomarkers in gastric cancer. The project includes immunohistochemical tumor tissue studies of podocalyxin-like protein (PODXL), prospero homeobox protein 1 (PROX1), ubiquitin carboxyl-terminal hydrolase L5 (UCHL5), and matrix metalloproteinase-8 (MMP-8), as well as detection of preoperative serum levels of MMP-8 and tissue inhibitor of metalloproteinase-1 (TIMP-1), in association with different clinicopathological variables and cancer-specific survival.

## 6 REVIEW OF THE LITERATURE

### 6.1 Epidemiology and incidence

The first documented cases of possible gastric cancer date back to 1600 BC when they were described in the Ebers Papyrus; later reports of Hippocrates included the words “cancer” and “carcinoma” for the very first time, but he believed that cancer was something attacking the human body from outside and penetrating through the skin to the internal organs. Much later, in 1881, Theodor Billroth performed the first successful gastric cancer operation, a subtotal resection with gastroduodenal anastomosis in Vienna (Santoro 2005).

Nowadays gastric cancer is the world’s fifth most common cancer type, with 952 000 new cases (6.8% of the total) and an age-adjusted incidence of 17.4/100 000 in men and 7.5/100 000 in women in 2012 (Ferlay 2014). The incidence has decreased dramatically in recent decades, especially in the Western and more developed world, since the era when it was the most common cancer worldwide, around 1975. Still, incidence rates vary widely across different countries. The highest incidences occur in men in eastern Asia (China, Japan, Korea) with up to 69 cases per 100 000 (Yamaoka 2008). Incidence rates are also high in central and eastern Europe, and in South America. Rates are lowest in North America and most parts of Africa (Torre 2015).

Worldwide, gastric cancer is the third most common cause of cancer-related death, with approximately 723 000 deaths (8.8% of the total) in 2012. Mortality rates are highest in eastern Asia (24/100 000 in men and 9.8/100 000 in women) and lowest in North America (2.8 and 1.5 respectively). Mortality rates are also high in eastern and central Europe, and in central and South America (Torre 2015).

In Finland, according to the Finnish Cancer Registry, the number of new gastric cancer cases has decreased considerably in recent decades. In 2015, new cases numbered 600, and gastric cancer age-adjusted incidence was 6.5/100 000 for men, 3.8/100 000 for women (Figure 1). The age-standardized 5-year survival of gastric cancer was 24% for men, 29% for women. In 2015, Finland had a total of 453 gastric cancer deaths (3.42/100 000).

Gastric cancer incidence increases with age, with the peak occurring at age 60-80. Among those under 30, gastric cancer is very rare (Theuer 1996, Nakamura 1999). The age-adjusted incidence rate is about twice as high among men as among women (Hartgrink 2009, Torre 2015). Nowadays, the overall number of distal tumors is declining at the same time as more proximal tumors are becoming more frequent, possibly linking the etiology of different tumors with their anatomic location. Increased rates of gastroesophageal reflux and overweight may play a role in the

rising incidence of more proximal gastric tumors, although no evidence exists of any causative relationship (Salvon-Harman 1994, Crew 2006).



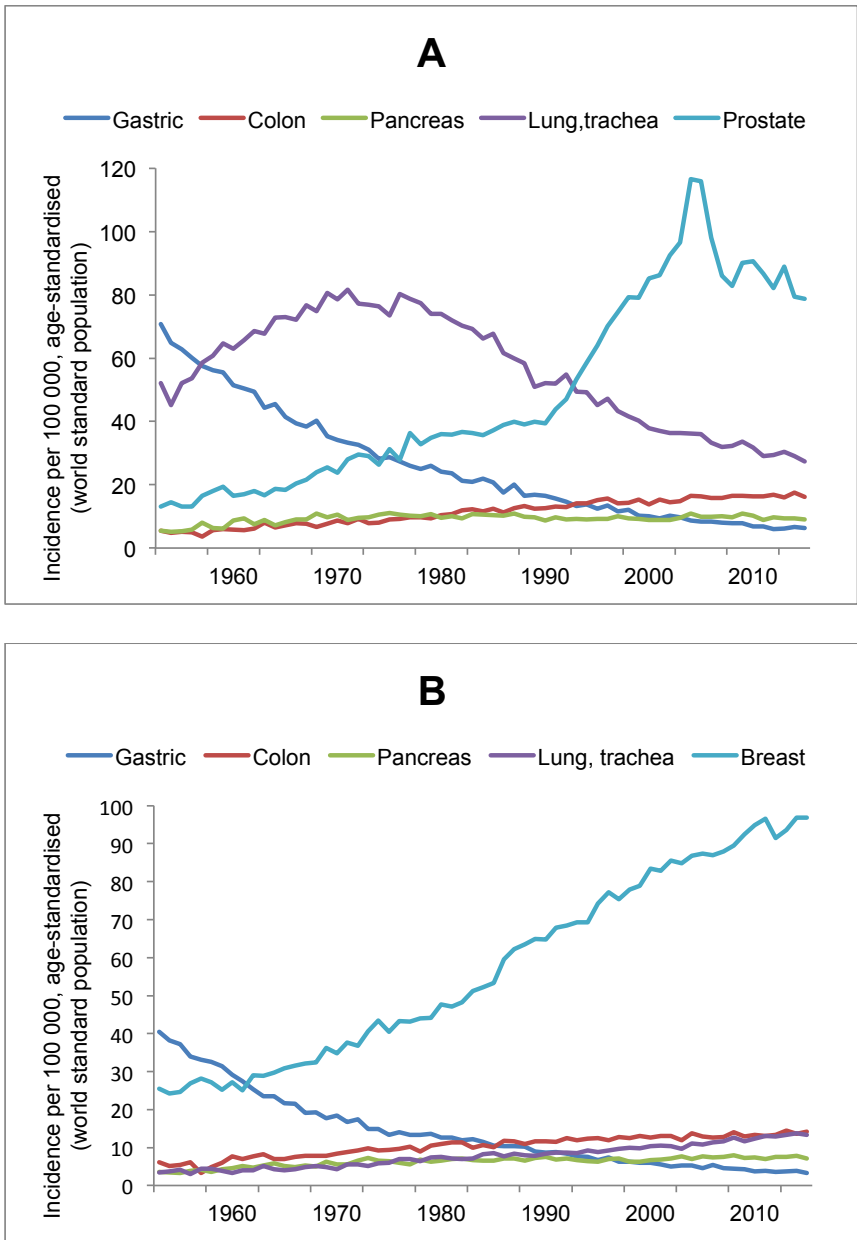

**Figure 1.** Gastric cancer, pancreatic cancer, and the present (2014) three most common cancer-site age-adjusted incidence in Finland for A) men and B) women. Adapted from the Finnish Cancer Registry, 2015.

## 6.2 Etiology and risk factors

### 6.2.1 *Helicobacter pylori*

Australian scientists Barry Marshall and Robin Warren identified the gram-negative bacterium *Helicobacter pylori* and its presence in a person with chronic gastritis and gastric ulcers, in 1982 (Marshall 1984). In recognition of their discovery, they received the 2005 Nobel Prize in Physiology or Medicine. Strong evidence from various epidemiological and prospective studies has shown that long-term *H. pylori* infection is closely linked to development of atrophic gastritis, which may induce intestinal metaplasia, dysplasia, and gastric cancer (Helicobacter and Cancer Collaborative Group 2001, Uemura 2001, Correa 2007). Atrophic gastritis and intestinal metaplasia then raise the relative risk for development of gastric cancer, ranging from 1.7 in moderate atrophy and 4.9 in severe atrophy, to 6.4 in intestinal metaplasia (Uemura 2001). *H. pylori* infection has been classified by the International Agency for Research on Cancer (IARC) as a type-I carcinogen in gastric cancer (The Eurogast Study Group 1993). The risk for gastric cancer is approximately six-fold higher in populations with 100% *H. pylori* infection than in populations without any infection (Helicobacter and Cancer Collaborative Group 2001). Still, among *H. pylori*-infected individuals only approximately 10% develop gastric ulcer, and only 1-3% gastric cancer (Wang 2014). In addition, differences in *H. pylori cagA* and *vacA* genotypes may explain geographical variations: why some populations have high rates of *H. pylori* infection but low incidences of gastric cancer, such as Africa and South Asia (Yamaoka 2008).

### 6.2.2 Epstein-Barr virus

The other microbe associated with gastric cancer, Epstein-Barr virus (EBV), is one of the most common viruses in humans and best known as the cause of mononucleosis. It is present in gastric-cancer tumor cells at a rate of approximately 9% of gastric cancers (Murphy 2009). Patients with EBV-positive cancer show a better outcome than do those with EBV-negative tumors (Camargo 2014). The mechanisms underlying this association are unclear, with several theories trying to explain it. A potential immunological basis could exist, in which cytotoxic CD8 lymphocytes may promote eradication of EBV-positive malignant cells (Saiki 1996). An alternative hypothesis is that genetic alterations potentially associated with better survival may be more common in EBV-positive tumors (Wang 2011).

### 6.2.3 Hereditary syndromes

About 10% of gastric cancers exhibit familial clustering, but only a small number, only 1% to 3%, result from inherited syndromes (Oliveira 2004, Lynch 2005). Hereditary diffuse gastric cancer (HDGC) is a rare and autosomal-dominant inherited form of gastric cancer which typically develops at a young age (Kaurah

2007). HDGC is characterized by a highly invasive diffuse-type tumor, delayed presentation, and poor prognosis. HDGC represents a prominent molecular abnormality with defective intercellular adhesions which may be the result of loss of expression of the cell adhesion protein E-cadherin (Guilford 1998, Richards 1999, Oliveira 2009). Approximately one-quarter of families with HDGC have an inactivating E-cadherin gene (*CDH1*) germline mutations. Estimated lifetime gastric cancer risk in *CDH1* carriers is in men, 67%, in women, 83%. The guidelines recommend *CDH1* testing for 1) families with two or more patients with gastric cancer at any age with one confirmed diffuse cancer type, 2) individuals with diffuse gastric cancer before the age of 40, and 3) families with both diffuse gastric cancer and lobular breast cancer (one diagnosis before the age of 50) (van der Post 2015). Other hereditary syndromes linked to gastric cancer are familial adenomatous polyposis, Lynch syndrome, juvenile polyposis syndrome, Peutz-Jeghers syndrome, Li-Fraumeni syndrome, and gastric hyperplastic polyposis (Varley 1995, Vasen 1996, Keller 1998, Shinmura 2005, Gylling 2007).

#### **6.2.4 Dietary and lifestyle factors**

Populations with diets rich in salted and smoked food containing nitrates and nitrites, rich in starch, and with no fresh fruits and vegetables, are at higher risk for gastric cancer. A diet like this may have an effect on acid-catalyzed nitrosation in the stomach and thus cause mechanical damage to the gastric mucosa (Ramón 1993, Tsugane 2007, Krejs 2010, Berretta 2012). In addition, refrigerator use, fruit intake, and gastric cancer mortality have a negative association (Bae 2008, Park 2011).

Smoking is also a reported risk factor for gastric cancer. In a meta-analysis covering 42 articles, current smokers had a relative risk of 1.53 developing gastric cancer comparing to never-smokers (González 2003, Ladeiras-Lopes 2008). The association of alcohol consumption and gastric cancer has been investigated in numerous studies with inconsistent results. Some evidence exists that heavy alcohol drinking may associate with a modestly increased risk for gastric cancer (Duell 2011, Tramacere 2012). Acetaldehyde is the first metabolite of ethanol oxidation and also the most carcinogenic compound of tobacco. It is classified as a carcinogen in humans (Secretan 2009). Aldehydedehydrogenase (ALDH2) and alcoholdehydrogenase (ADH) gene polymorphisms associating with alcohol drinkers enhanced acetaldehyde exposure cause increased cancer risk for gastric cancer (Salaspuro 2011).

#### **6.2.5 Earlier gastric surgery**

Gastric cancer risk increases in the gastric stump after earlier distal gastrectomy, even though the reason for surgery has been benign, such as in peptic ulcer disease. The incidence of gastric-stump cancer is estimated at 1-2%, but no prognostic

differences have emerged between stump and primary gastric cancer (Stalnikowicz 1990, Takeno 2014, Thorban 2000).

### 6.3 Pathogenesis

Intestinal-type gastric cancer develops through a sequence of precursor lesions: chronic gastritis, mucosal atrophy, intestinal metaplasia, dysplasia, and intestinal cancer (Correa 1992). These changes are induced by *H. pylori* infection (Forman 1991, Parsonnet 1991). Five years after diagnosis, the annual incidence of gastric cancer is 0.1% for atrophic gastritis, 0.25% for intestinal metaplasia, 0.6% for mild-to-moderate dysplasia, and 6% for severe dysplasia (de Vries 2008).

Precursors of gastric cancer are gastric adenomas with dysplastic epithelial cells. They can be solitary and occur anywhere in the stomach, but are commonly located in the antrum. Histologically, adenomas are classified into tubular, villous, and tubulovillous types, and they may arise after a history of atrophic gastritis and intestinal metaplasia typically associated with *H. pylori* infection. The risk for cancer development in adenomatous polyps also increases with age and with lesion size. Gastric adenomas occur with similar frequency in men and women (Cristallini 1992, Goddard 2010, Shaib 2013).

Gastric cancer arises as the result of accumulated genomic damage affecting cellular functions vital for cancer development. These hallmarks of cancer include sustaining proliferative signaling, evading growth suppressors, resisting cell death, enabling replicative immortality, inducing angiogenesis, and activating invasion and metastasis (Hanahan 2000, 2011). These genomic changes may arise from two different genomic instability pathways: microsatellite instability or chromosomal instability (Lengauer 1998).

About 15% of gastric cancers are associated with a defect in the mismatch repair system manifested as tumor microsatellite instability (MSI) (Bacani 2005). Throughout cell replication, this repair system notices base pair mismatches, which occur by addition or deletion of a base. Mismatch repair proteins excise the mismatched lesion and resynthesize the DNA before the cell cycle is ready. Silencing of mismatch repair proteins is the most frequent cause of microsatellite instability in sporadic gastric cancer, leading to increased mutation rate at the nucleotide stage (Fleisher 1999). This microsatellite instability has been associated with intestinal-type cancer, tumor location in the antrum, less frequent lymph node metastases, and better survival (Wu 2000, Beghelli 2006).

Roughly 85% of sporadic gastric cancers show chromosomal instability. This manifests in numerical or structural changes of large parts of, or even whole chromosomes, with an aneuploidy DNA pattern. The underlying mechanism of chromosomal instability is largely unknown. Mitotic chromosomal missegregation

and spindle checkpoint errors have been considered (Aguilera 2008, Hartgrink 2009).

Preceding the development of invasive gastric cancer is a stepwise evolution through a cascade of precancerous lesions. Sequential histopathological changes occur in the gastric mucosa including atrophic gastritis with loss of parietal cell mass, intestinal metaplasia, and dysplasia, all of which eventually leads to cancer. This metaplasia-dysplasia-carcinoma sequence is more relevant for the intestinal-type gastric cancer that develops by a cumulative series of genetic alterations similar to those in colorectal cancer (Correa 1992, 2012).

## 6.4 Classifications

Anatomically, the stomach is divided into several subsites: cardia, fundus, corpus, antrum, and pylorus. Cancers with a midpoint in the stomach situated more than 5 cm distal to the esophagogastric junction (EGJ), or those within 5 cm from the EGJ but not extending into the EGJ or esophagus, are classified as gastric cancers (Sobin 2009). The proximally situated cancers with a midpoint in the esophagus, EGJ, or cardia that extends into the EGJ or esophagus are classified as esophageal cancers. Anatomically, the medial and lateral curvatures are called the lesser and greater curvatures (Edge 2010). Histologically, the wall of the stomach has five layers: the mucosa, submucosa, muscularis propria, subserosa, and serosa. Approximately 95% of gastric tumors are epithelial in origin and classified as adenocarcinomas. Adenosquamous, squamous, and undifferentiated carcinomas are rare (Sarbia 2004).

The Laurén classification stratifies gastric adenocarcinoma into two major histologic types: intestinal and diffuse, describing tumors on the basis of their microscopic configuration and growth pattern (Laurén 1965). Intestinal carcinoma form glands that range from well to poorly differentiated tumors and which grow in expanding patterns and typically arise from chronic atrophic gastritis and intestinal metaplasia (Dicken 2005). Diffuse carcinoma consists of noncohesive tumor cells diffusely infiltrating the gastric wall with little or no gland formation. These cells are usually round and small and may look like signet rings when mucus-containing cells push the nucleus to the cell periphery; they can be arranged as separate single cells or in clusters. Linitis plastica is a morphologic variant of diffuse cancer in which the gastric wall thickens without clear tumor borders. A mixed carcinoma is a tumor that contains approximately equal quantities of intestinal and diffuse components.

These two histological types, intestinal and diffuse, differ in their histologic appearance but also differ in gender ratio, age at diagnosis, and other epidemiologic features (Henson 2004). The diffuse type gastric cancer is more often seen in women and young patients, and is typically situated in the proximal stomach (Laurén 1965). The intestinal type is more common in men and older patients. It tends to arise from precancerous lesions, it is often associated with intestinal metaplasia and *H. pylori*

infection, it is more often situated in the distal portion of the stomach, and it is linked to dietary factors (Kaneko 2001).

The World Health Organization (WHO) classifies gastric adenocarcinoma as tubular, papillary, mucinous, and poorly cohesive, including signet ring cell carcinoma, and uncommon histologic variants (Hamilton 2000). Despite tumors' histological variability, classification is based on the predominant histological pattern that often co-exists with less dominant elements of other histologic patterns.

The Cancer Genome Atlas (TCGA) has suggested a new molecular subtyping of gastric adenocarcinomas into four subtypes based on the presence of Epstein-Barr virus (EBV), microsatellite instability (MSI), genomic stability (GS), and chromosomal instability (CIN) (Cancer Genome Atlas Research Network 2014, Figure 2). These subtypes have distinct genomic features, providing a guide for patient stratification and trials of targeted therapies. This kind of classification offers valuable information about the variability in biological characteristics among gastric cancer but is not applicable for routine clinical diagnostics. Recently, some more straightforward methods may be able to reveal more useful classifications for clinics (Kim 2016, Park 2016, Setia 2016, Ahn 2017, Birkman 2017).



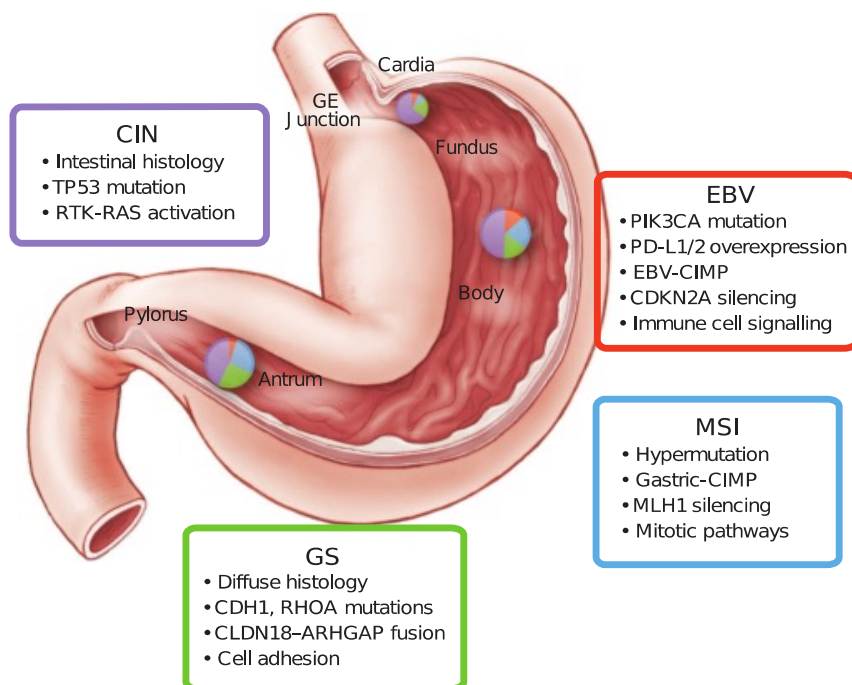

**Figure 2.** Key features of the new molecular subtyping of gastric adenocarcinoma by TCGA. Reprinted with permission of Springer Nature (Cancer Genome Atlas Research Network 2014).



## **6.5 Clinical manifestations and diagnosis**

### **6.5.1 Symptoms**

As early pathognomic symptoms are lacking, patients often already show advanced gastric cancer at diagnosis. Nonspecific early symptoms may be nausea, mild upper gastrointestinal distress or heartburn, flatulence, excessive belching, and abdominal pain or fullness after meals. Weight loss, vomiting, dysphagia, fatigue, gastrointestinal bleeding, and a palpable abdominal mass are usually signs of advanced cancer (Catalano 2009, Hartgrink 2009). Chronic anemia may correlate with ulcerated lesions. Distal tumors may cause obstructive symptoms, whereas proximal tumors typically manifest with nausea and vomiting (Dicken 2005).

Metastatic manifestations may be liver enlargement, presence of ascites, jaundice, and palpable lymph nodes in the supraclavicular region (Virchow's node), in the left axilla (Irish's node), or in the periumbilical region (Sister Mary Joseph node). Peritoneal spread may cause ovarian metastases (Krukenberg tumor) or a palpable pelvic mass (Blumer's shelf) (Dicken 2005, Catalano 2009). Paraneoplastic syndromes are rare, but include dermatomyositis, acanthosis nigricans, microangiopathic hemolytic anemia, and chronic intravascular coagulation leading to arterial and venous thrombi (Trousseau's syndrome) (Catalano 2009).

### **6.5.2 Endoscopy**

Esophagogastroduodenoscopy (EGD) is the method of choice for gastric cancer diagnosis, as it allows direct visualization of tumor appearance, size, location, and the extent of mucosal involvement, and at the same time enables to photography and biopsies from suspected lesions (Dicken 2005).

Endoscopic ultrasound (EUS) can help with tumor staging by providing information about depth of tumor invasion and allowing evaluation of perigastric lymphadenopathy (Willis 2000). EUS seems to be most effective method to differentiate stages T1 to T2 from stages T3 to T4 (Kwee 2007).

### **6.5.3 Preoperative staging**

The presence of possible metastases determines treatment, and computed tomography (CT) is the most frequent modality for gastric cancer staging (Halvorsen 1996, Angelelli 2001). CT can detect liver metastases and regional and distant lymphadenopathy, and can show signs of tumors' direct invasion into adjacent structures. Intravenous contrast aids in identifying solid-organ metastases and lymph-node spread.

For preoperative staging, what is vital to assess is whether the cancer is suitable for radical surgical resection. Even though improved imaging techniques enable staging more adequately than previously, CT alone is insufficiently sensitive to detect or exclude peritoneal metastases. In patients with gastric cancer, the sensitivity of CT to detect metastatic lymph nodes varies from 62.5% to 91.9% (Kwee 2009). Staging laparoscopy is an adjunct to imaging of patients being considered for curative surgery (Leake 2012, Burbidge 2013, Machairas 2017). Staging laparoscopy may change the surgical treatment plan even in 20 to 30% of cases, and may help to reduce perioperative mortality, eliminating nontherapeutic laparotomies (Smith 2007, Coburn 2010, Shelat 2012).

Magnetic resonance imaging (MRI), even though its accuracy in tumor staging is at least similar to that of CT, has limited use in the staging of the primary due to difficulties with motion artifact, cost, required time, and lack of an appropriate oral contrast agent (Sohn 2000, Motohara 2002).

Positron emission tomography (PET), despite its ability to visualize areas of enhanced metabolic activity within tissues, has been assumed to have a low detection rate for diagnosis of primary gastric cancer, especially in its early stage and in gastric-cancer types that are less metabolically active. PET appears, however, to be more specific for detection of metastatic lymph nodes, peritoneal lesions, and bone metastases as compared to CT alone (Gauthé 2015, Malibari 2015, Kawanaka 2016). PET-CT is a modality that combines these two techniques.

## **6.6 Treatment**

Treatment planning is always done individually and must take into account the stage of the disease, co-morbidities, performance status of the patient, and the patients' own wishes and expectations. An algorithm of different treatment options is in Figure 3. Multidisciplinary treatment planning is the recommendation before any treatment decision. The multidisciplinary team should include surgeons, medical and radiation oncologists, radiologists, and pathologists (Smyth 2016).

### **6.6.1 Surgery**

Surgery is the first-line therapy for curing gastric cancer. Subtotal gastrectomy is suitable for distal cancer if a macroscopic proximal margin of 5 cm can be achieved between the tumor and EGJ. For diffuse cancer, a margin of 8 cm is the recommendation. Otherwise, the choice is total gastrectomy. Evidence exists that both procedures, subtotal and total gastrectomy, show similar survival and mortality rates. Subtotal gastrectomy, associated with better nutritional status and quality of life, should be the procedure of choice, provided that the proximal margin of the resection is disease free (Gouzi 1989, Bozzetti 1999).



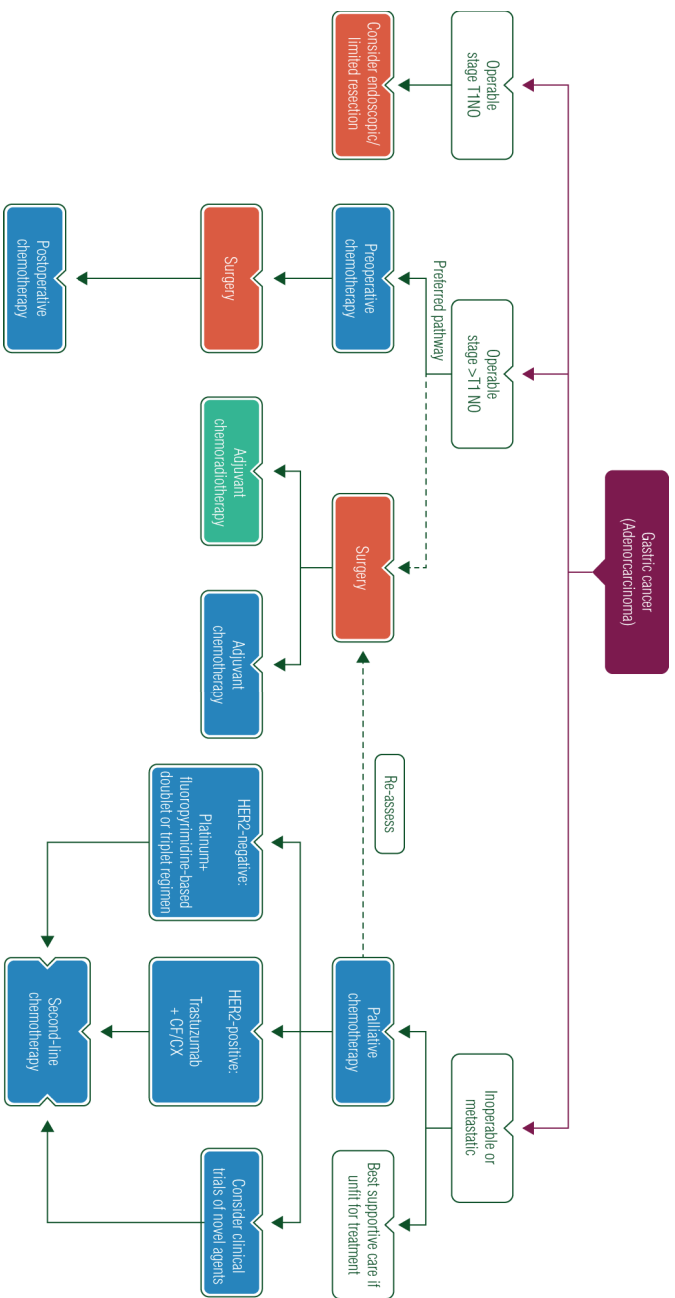

**Figure 3.** Gastric cancer treatment algorithm. Reprinted with permission of Oxford University Press (Smyth 2016).

The extent of gastric resection has classically been described based on the proximity of the dissected lymph nodes (Figure 4). D0 resection means no nodes are removed, and is typical in the case of palliative resection. In D1 resection, the perigastric nodes along the lesser and greater curvature are removed, together with the omentum. D2 dissection indicates the removal of nodal tissue along the left gastric, common hepatic, celiac, and splenic arteries. For D3 lymphadenectomy, nodes from the porta hepatis, the hepaticoduodenal ligament, and the periaortic and retropancreatic regions must be removed (Hartgrink 2009, Japanese Gastric Cancer Association 2011).

The suitable extent of lymphadenectomy for curative surgery has been the subject of considerable debate over recent decades (Tanizawa 2010). It is conceivable that removal of a large number of lymph nodes improves survival. A limited number of randomized controlled trials from the Western world have focused on this issue. The first results of the prospective randomized Dutch trial comparing D1 with D2 lymphadenectomy, indicated significantly higher mortality after a D2 dissection (10 vs. 4%) (Bonenkamp 1995). At the same time, The Medical Research Council Gastric Cancer trial demonstrated that the number of splenectomies and pancreatectomies, which have been shown to increase postoperative mortality, were also higher in the D2 group than in the D1 group (Cuschieri 1996). Similarly, a recent Italian study failed to demonstrate any survival advantage with D2 dissection, although they suggested a trend towards a benefit from D2 resection in disease-specific survival for patients with T2-T4 tumors with positive lymph nodes (Degiuli 2014). After 11 and 15 years of follow-up, the Dutch study group revealed no significant differences in overall survival. However, when they analyzed cause-specific survival at 15 years, gastric cancer-related death was significantly lower after D2 (37%) than after D1 (48%) dissection ( $p=0.01$ ), suggesting that when postoperative mortality can be avoided, D2 lymphadenectomy improves survival after gastric cancer resection (Hartgrink 2004, Songun 2010). Hereby, D2 dissection for a medically fit patient in experienced, high-volume centers should be the recommended type of surgery in advanced, resectable gastric cancer (Dikken 2011, Smyth 2016). Dissection more extended than D2 seem to have no survival benefit (Sasako 2008).

Since 1991, laparoscopic surgery has been adopted for gastric cancer treatment, starting in Asian countries. In its early years, only early and distal cancers were treated by a laparoscopic method. However, as surgeons gained more experience, more extensive procedures become more common. Laparoscopic surgery seems to be associated with quicker return of gastrointestinal function, faster ambulation, earlier discharge from hospital, and has comparable complications and recurrence rate to those of open surgery. However, the length of operating time for laparoscopy remains longer (Shehzad 2007, Chen 2014). Discussion of adequate lymph node dissection with a laparoscopic approach involves evidence that lymph node dissection for both approaches is comparable (Quan 2016, Chen 2017).

In gastric cancer surgery, avoiding postoperative mortality is a challenge, especially when performed in countries with lower incidence, leading naturally to lower exposure of hospitals and surgeons to resectable gastric cancer cases. Many studies have analyzed the relation between hospital volume and outcome, and found that increased surgeon's and hospital volumes are associated with lower postoperative mortality and higher survival rates, both in Western countries and in Asia (Begg 1998, Birkmeyer 2002, Dikken 2011,2013). For example, in Denmark, gastric cancer surgery centralization has led to a significant decrease in postoperative mortality and an increase in the number of patients with at least 15 lymph nodes examined (Jensen 2010). Centralization of gastric cancer surgery to five university hospitals is currently implemented also in Finland (Finnish Ministry of Social Affairs and Health, 2017).

In locally advanced or metastatic disease, palliative resection of the primary tumor or its metastases is not recommended in general (Smyth 2016). The primary goal in palliation is relieving symptoms and improving quality of life. Regardless, sometimes surgery is still needed to relieve difficult symptoms such as bleeding or obstruction. Possible procedures for palliative surgery are resection without lymph node dissection, gastrojejunostomy or other by-pass procedures, or endoscopically applied self-expanding metallic stents. However, some uncontrolled case series do suggest better survival for selected patients undergoing resection of lung or liver metastases or surgical removal of Krukenberg tumors; currently surgery of metastases remains experimental, however, until further evidence (Shiono 2013, Rosa 2016, Markar 2017). Similarly, few Asian studies have proposed a notable survival benefit for adjuvant hyperthermic intraperitoneal chemotherapy (HIPEC) in high-risk curatively resected gastric cancer patients (Fujimura 1994, Fujimoto 1999). Cytoreductive surgery together with HIPEC is also studied as a treatment for patients with advanced peritoneal metastases trying for a survival benefit (Glehen 2010, Yang 2011). Currently in Europe, HIPEC in treatment of gastric cancer is used only in the context of clinical research.



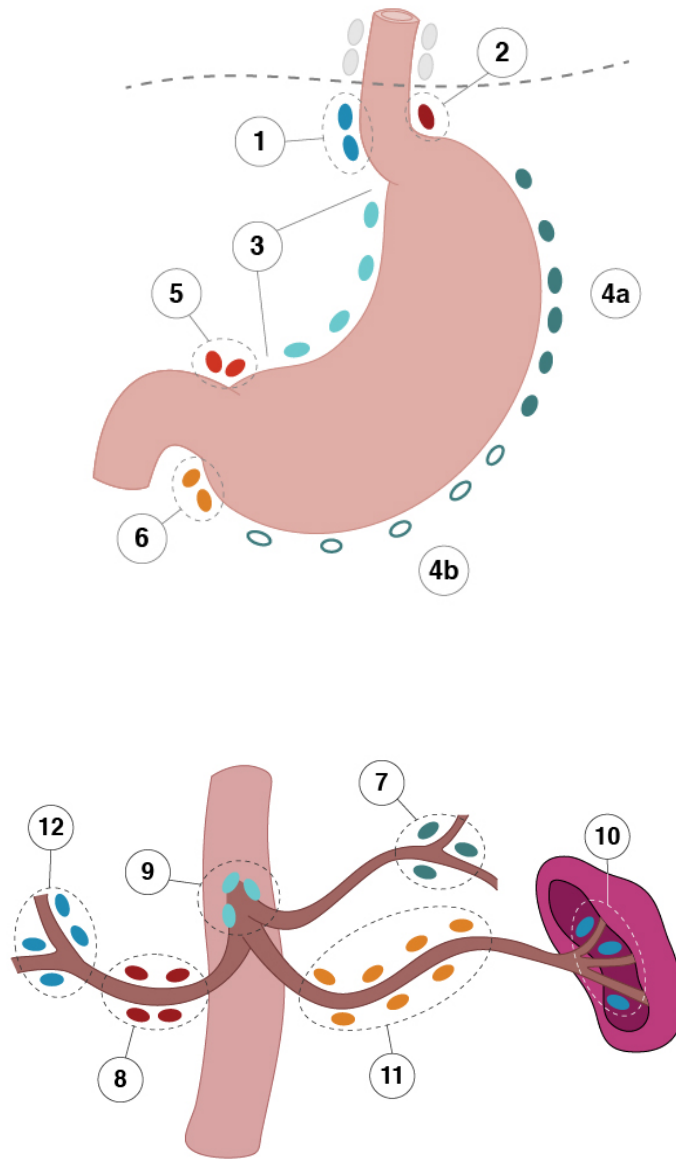

**Figure 4.** Regional lymph nodes of the stomach: right (1) and left (2) paracardial nodes, perigastric nodes of the lesser (3) and the greater (4a, 4b) curvatures, suprapyloric (5) and infrapyloric (6) nodes, nodes along the left gastric (7), the common hepatic (8), and the celiac (9) arteries, nodes of splenic hilum (10), nodes along the splenic artery, and hepatoduodenal (12) nodes. Figure drawn by Marja Ojala.

### 6.6.2 Oncological treatment

Surgeons have tried to improve the prognosis of gastric cancer by extending lymph node dissection in radical surgery, but without improved results. It is obvious that better survival can be achieved only by finding effective pre- and postoperative oncological modalities.

The present European guidelines recommend perioperative (pre- and postoperative) chemotherapy with a platinum/fluoropyrimidine combination for patients with stage IB or advanced resectable gastric cancer (Smyth 2016). This recommendation is based on randomized trials. The MAGIC trial showed a survival benefit from 23% to 36% in 5-year survival for patients treated with six cycles of perioperative chemotherapy (three pre- and three postoperative) in resectable stage II and III gastric cancer compared with surgery alone (Cunningham 2006). Another study has demonstrated a similar result, but a majority of the patients included, had proximal tumors, comprising cancers of the EGJ (Ychou 2011).

If gastric cancer has been operated on directly without preoperative chemotherapy, and is stage IB or advanced, postoperative chemoradiotherapy or adjuvant chemotherapy is the recommendation (Smyth 2016). Earlier, postoperative chemoradiotherapy was standard treatment, based on a trial that showed improved overall survival benefit compared to that of surgery alone (Macdonald 2001, Smalley 2012). Lack of adequate lymphadenectomy has inspired criticism of the trial, suggesting that the benefit of postoperative chemoradiotherapy may only compensate for this suboptimal surgery (Smyth 2016). The Dutch D1D2 trial also showed retrospectively that after D1 dissection, postoperative chemoradiotherapy improved survival, but not after optimal D2 resection (Dikken 2010). However, other studies also support postoperative chemoradiotherapy even after adequate surgery; this subject is under debate and requires further investigation (Kim 2005, Zhu 2012, Park 2015). The survival benefit of postoperative adjuvant chemotherapy has been demonstrated mainly in Asian studies (Sakuramoto 2007, Sasako 2011, Bang 2012, Noh 2014). A large, international meta-analysis of adjuvant chemotherapy confirmed a 6% benefit for chemotherapy compared with surgery alone (GASTRIC Group 2010).

A notable number of gastric cancer patients are diagnosed with already inoperable locally advanced or metastatic disease. Chemotherapy is the treatment of choice for them if co-morbidities, organ function, and performance status allow (Smyth 2016). Chemotherapy has improved survival and quality of life compared with results from supportive care only (Glimelius 1997, Bouché 2004). About 10% to 15% of gastric cancers overexpress human epidermal growth factor receptor 2 (HER2). Trastuzumab, a monoclonal antibody against HER2, is recommended for those patients with advanced disease as a target treatment, in combination with chemotherapy, for improved survival (Bang 2010, Smyth 2016).

### **6.6.3 Early gastric cancer (EGC) and endoscopic techniques**

EGC is confined to the mucosa or submucosa without lymph node metastases; it is more often discovered in Asian countries because of their more comprehensive screening programs. When it is more readily identified and treated, survival rates are correspondingly much better. Patients with EGC have an even more favorable prognosis after radical surgery, and because lymph node metastasis is relatively infrequent, less invasive surgery may be practical (Tanizawa 2010). Endoscopic resection techniques may be an option for curative treatment for patients with intestinal-type cancer less than 2 cm in diameter without submucosal invasion or lymph-angio invasion. Risk of lymph-node metastases in this group is minimal (Nakajima 2002, Smyth 2016). Careful preoperative staging, correct patient selection, and an accurate report by an experienced pathologist are required for successful resection. Endoscopically treated patients have shown a disease-specific survival at 5 years of more than 95% (Bennett 2009).

The two forms of endoscopic resection are endoscopic mucosal resection (EMR) and endoscopic submucosal dissection (ESD). EMR is suitable for lesions smaller than 10 to 15 mm with a polypoid or elevated form. However, ESD is the treatment of choice for most gastric superficial neoplastic lesions by European Society of Gastrointestinal Endoscopy Guidelines (Pimentel-Nunes 2015).



## 6.7 Prognostic factors

### 6.7.1 TNM classification

The most important factors that determine the prognosis of a patient with gastric cancer are radical surgery with adequate lymph-node dissection and stage of the disease at diagnosis. The Union for International Cancer Control (UICC)/the American Joint Committee on Cancer (AJCC) guidelines and their staging manual's tumor-node-metastasis (TNM) system is the most widely used and accepted staging classification system, continuously evolving because of periodic validation studies. At present, the seventh edition has been in clinical practice (Table 1 and 2, Figure 5) but the eighth edition is already published (Sobin 2009, Edge 2010, Brierley 2017). The classification recommends dissection of a minimum of 15 lymph nodes to allow reliable staging.

**Table 1.** TNM classification of gastric cancer. Adapted from TNM Classification of Malignant Tumours, 7<sup>th</sup> Edition (Sobin 2009).

Primary Tumor (T)	
<b>TX</b>	Primary tumor cannot be assessed
<b>T0</b>	No evidence of primary tumor
<b>Tis</b>	Carcinoma in situ: intraepithelial tumor without invasion of the lamina propria, high grade dysplasia
<b>T1</b>	Tumor invades lamina propria, muscularis mucosae ( <b>T1a</b> ), or submucosa ( <b>T1b</b> )
<b>T2</b>	Tumor invades muscularis propria
<b>T3</b>	Tumor invades subserosa
<b>T4</b>	Tumor perforates serosa ( <b>T4a</b> ) or invades adjacent structures ( <b>T4b</b> )
Regional Lymph Nodes (N)	
<b>NX</b>	Regional lymph nodes cannot be assessed
<b>N0</b>	No regional lymph node metastasis
<b>N1</b>	Metastasis in 1-2 regional lymph nodes
<b>N2</b>	Metastasis in 3-6 regional lymph nodes
<b>N3</b>	Metastasis in 7 or more regional lymph nodes ( <b>N3a</b> : 7-15, <b>N3b</b> : 16 or more)
Distant Metastasis (M)	
<b>M0</b>	No distant metastasis
<b>M1</b>	Distant metastasis

**Table 2.** TNM staging and 5-year survival for surgically resected gastric cancers. Adapted from TNM Classification of Malignant Tumours, 7<sup>th</sup> Edition and AJCC Cancer Staging Manual (Edge 2010, Sobin 2009).

Stage	T	N	M	5-year survival (%)
<b>0</b>	Tis	0	0	
<b>IA</b>	1	0	0	70.8
<b>IB</b>	2	0	0	57.4
	1	1	0	
<b>IIA</b>	3	0	0	45.5
	2	1	0	
	1	2	0	
<b>IIB</b>	4a	0	0	32.8
	3	1	0	
	2	2	0	
	1	3	0	
<b>IIIA</b>	4a	1	0	19.8
	3	2	0	
	2	3	0	
<b>IIIB</b>	4b	0,1	0	14.0
	4a	2	0	
	3	3	0	
<b>IIIC</b>	4a	3	0	9.2
	4b	2,3	0	
<b>IV</b>	Any	Any	1	4.0



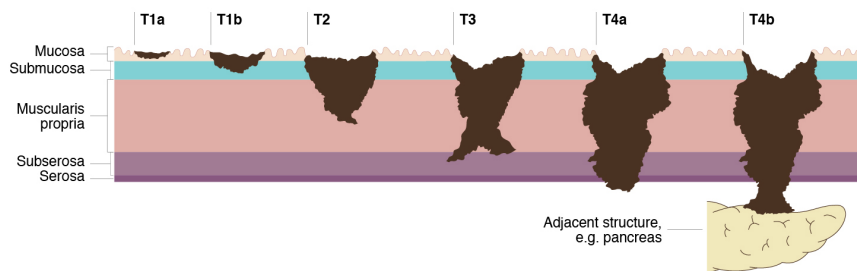

**Figure 5.** The extent of tumor (T) in TNM classification of gastric cancer (Sobin 2009). Figure drawn by Marja Ojala.

### **6.7.2 Tumor location and histology**

Proximally located tumors tend to have a worse prognosis than distal tumors. The lesser curve of the stomach harbors more gastric cancer tumors than does the greater curve. In addition, diffuse-type cancers typically have more peritoneal metastases, whereas the intestinal type favors blood-borne metastases. The diffuse type tends to develop metastases early and is associated with poor outcome (Laurén 1965, Archie 2006).

### **6.7.3 Biomarkers**

Besides the early detection and primary prevention of gastric cancer, the key to improving patient outcome may arise from finding more effective treatments and personalizing individual patient treatment based on prognostic and response-predictive factors such as biomarkers.

In clinical practice, human epidermal growth factor receptor 2 (HER2) is the only predictive biomarker for targeted therapy currently used for patient selection in gastric cancer. The mean frequency of HER2 overexpression in gastric and gastroesophageal cancer is 18%, and it is more common in intestinal type cancer. Studies indicate that positive HER2 is a negative prognostic factor, predicting more aggressive biological behavior and higher frequencies of recurrence (Tanner 2005, Abrahao-Machado 2016). Trastuzumab, a monoclonal antibody direct against HER2, was one of the first developed molecular-targeted drugs. It was first introduced for the treatment of HER2-positive advanced breast cancer. In HER2-expressing unresectable gastric and gastroesophageal cancers, trastuzumab together with chemotherapy causes an increase in overall survival compared to chemotherapy alone (Bang 2010).

The most extensively studied tumor markers in gastric cancer are serum carcinoembryonic antigen (CEA), and carbohydrate antigens 19-9 (CA 19-9) and 72-4 (CA 72-4). None of them is sensitive enough to stand alone as indicators of the presence of the disease or nor does either of them predict survival (Kodera 1996, Lai 2002, Huang 2014, Shimada 2014).

## **6.8 Biomarkers in this thesis**

### **6.8.1 PODXL**

Podocalyxin (PODXL) is a cell surface transmembrane protein belonging to the CD34 family, which is encoded on chromosome 7q32-q33. PODXL was first described in kidney podocytes as an anti-adhesive protein. It is a major component of the cell coat, glycocalyx of the glomerular podocytes, and thus this molecule was called podocalyxin (Kerjaschki 1984). PODXL is also expressed in vascular and

breast endothelium, in hematopoietic progenitors, and it is involved in neural development (Horvat 1986, Kerosuo 2004, Somasiri 2004, Vitureira 2010).

PODXL expression, reported in various cancers, has mostly been linked to poor prognosis, for example in breast, bladder, pancreatic, colorectal, and esophageal cancers, and in glioblastoma multiforme (Somasiri 2004, Larsson 2011,2012, Binder 2013, Boman 2013, Kaprio 2014, Heby 2015, Saukkonen 2015, Borg 2016). To the best of our knowledge, no earlier studies concern PODXL expression in gastric cancer.

The role of PODXL in tumorigenesis and cancer is not widely understood. PODXL has been thought to promote cancer cell invasion and migration, thus enhancing metastatic potential (Lin 2014, Flores-Téllez 2015, Snyder 2015). Other mechanisms are PODXL's evading the immune response by serving as an immunomodulatory molecule and maintaining and regulating glucose-transporters' surface expression (Schopperle 2010, Amo 2015). Interestingly, in cell lines of osteosarcoma, PODXL has shown resistance to cisplatin, an important cytotoxic drug also used in the treatment of gastric cancer (Huang 2015).

### **6.8.2 PROX1**

Prospero homeobox protein 1 (PROX1) is a transcription factor that binds DNA and promotes transcriptional regulation of other genes. It belongs to a family of homeobox transcription factors, and the gene is localized on chromosome 1q32.2–q32.3. PROX1 protein contains 737 amino acids with a molecular mass of 82.3 kDa (Zinovieva 1996, Elsir 2012). PROX1 has appeared as a key regulatory protein in neurogenesis and organ development. It is important in embryonic development of the lens, retina, liver, pancreas, and lymphatic vasculature; PROX1 knockout mice have multiple developmental defects leading them to die before birth (Oliver 1993, Wigle 1999, Elsir 2012).

As a transcriptional regulator, varying levels of PROX1 expression have been reported in several cancer types, with the role of PROX1 apparently varying from tumor-suppressive to oncogenic. PROX1 is able to both activate and inhibit transcription of genes, and in many cancers, what is unclear is whether the role of PROX1 lies more in tumor initiation or in progression (Abate-Shen 2002, Elsir 2012).

Varying levels of PROX1 protein occur in various cancers, and its clinical significance is controversial depending on the cancer tissue. PROX1 expression has been associated with inferior patient outcome and cancer progression in colorectal and hepatocellular cancers, and in malignant gliomas (Shimoda 2006, Petrova 2008, Elsir 2010, Skog 2011, Liu 2013). Other malignancies that PROX1 is involved in included neuroblastoma, breast cancer, pancreatic cancer, esophageal cancer, carcinomas of the biliary system, hematologic malignancies, and Kaposi's sarcoma

(Nagai 2003, Schneider 2006, Laerm 2007, Versmold 2007, Yoshimoto 2007, Yoo 2010, Foskolou 2013, Saukkonen 2016).

In gastric cancer, PROX1 may play a role in tumor progression by enhancing cancer-cell proliferation and lymphangiogenesis, serving as a potential prognostic factor and target for treatment (Park 2017). Park et al. also studied the prognostic role of PROX1 in gastric cancer patients by immunohistochemistry, finding that the prognosis with PROX1-positive tumors was significantly worse than with negative tumors. In addition, dysregulation of microRNAs (miRNAs) are linked to tumorigenesis and tumor progression, and miR-489 has been downregulated in gastric cancer tissue. PROX1 is a direct miR-489 target serving, for this miR-489/PROX1 axis, as a potential therapeutic target in gastric cancer (Zhang 2016).

### **6.8.3 UCHL5**

In the cell, the proteasome plays an important role in proteostasis by carrying out controlled protein degradation. Ubiquitin carboxyl-terminal hydrolase L5 (UCHL5), also called ubiquitin C-terminal hydrolase 37 (Uch37), is a cysteine protease belonging to the family of ubiquitin C-terminal hydrolases. It is one of three known human proteasome-associated deubiquitinating enzymes (DUBs), with a molecular mass of 37 kDa; it consists of 329 amino acids (Yao 2006, Jiao 2014). UCHL5 binds to its proteasome subunit Admr1/Rpn13 via reversible association, which activates its DUB activity (Matilainen 2013, Tian 2014). The function of UCHL5 is crucial, as UCHL5 knockout in mice is embryonically lethal (Al-Shami 2010).

In human tissues, expression level and cellular location of UCHL5 vary. It occurs in both healthy and cancerous tissues and has been associated with Alzheimer's disease and pulmonary fibrosis (Kikuchi 2013, Nan 2016). Proteasome inhibitors, for example bortezomib, serve as therapeutics for refractory multiple myeloma and mantle cell lymphoma (Schmidt 2014, Selvaraju 2015).

The ubiquitin-proteasome system, and UCHL5 as a part of it, is linked to cancer partly due to its capability to regulate many cell cycle proteins and apoptotic molecules (Mani 2005, Kitagawa 2009). High UCHL5 expression associates with cancer recurrence and poor survival in esophageal squamous cell, hepatocellular, and epithelial ovarian cancers (Chen 2012, Fang 2013, Wang 2014). In contrast, patients with high UCHL5 expression in pancreatic ductal adenocarcinoma and lymph-node-positive rectal cancer tend to have better prognosis (Arpalahti 2017). To the best of our knowledge, no studies concerning UCHL5 and gastric cancer exist.

### **6.8.4 MMP-8**

Matrix metalloproteinase-8 (MMP-8) is part of the genetically distinct but structurally similar family of zinc-dependent metalloendopeptidases. Up to now, 24 different vertebrate MMPs have been recognized, of which 23 are identified in

humans. MMPs play an important role in many biological processes, such as embryogenesis, tissue remodeling, wound healing, and angiogenesis. MMPs can be classified based on their primary structures and substrate specificities. The key feature of MMP-8 enzyme, also called collagenase-2, is its ability to cleave interstitial collagens and other molecules. MMP-8 is mainly produced by neutrophils and encoded on chromosome 11q21-q22 (Nagase 1999, Egeblad 2002, Visse 2003). Elevated MMP-8 levels have been detectable in different inflammatory diseases such as periodontitis and *H.pylori* gastritis, and also in cardiovascular diseases (Sorsa 2004, Tuomainen 2007, Rautelin 2009, Pradhan-Palikhe 2010).

The extracellular matrix (ECM) of tumors and the non-cancerous, stromal cells within tumors also have an effect on tumor progression (Bissell 2001). MMPs have an ability to hydrolyze components of the ECM and also significantly to influence in all six steps, or hallmarks, of cancer development by promoting the growth and survival of cancer cells, regulating invasion by degrading structural ECM, by promoting angiogenesis and the epithelial-to-mesenchymal transition (EMT), and by inhibiting immune reactions against cancer cells (Hanahan 2000, Egeblad 2002). Increased expression of certain MMPs have been detectable in various cancer types, and their over-expression is often associated with poor prognosis. Some synthetic pharmaceutical MMP inhibitors have been developed for anticancer drugs, but the results in clinical trials have been disappointing because of major adverse effects or lack of benefits (Egeblad 2002).

The role of MMP-8 in cancer is more complex. MMP-8 may have protective properties in cancer through its capability to regulate the inflammatory response (Balbín 2003). In tongue cancer, MMP-8 has shown antitumor activity, and in breast cancer it may protect against lymph-node metastasis (Decock 2008, Korpi 2008, Soria-Valles 2014). In contrast, in hepatocellular carcinoma, in melanoma, and in colorectal cancer, increased levels of MMP-8 have been associated with an unfavorable course of the disease (Vihinen 2008, Väyrynen 2012, Lempinen 2013).

#### **6.8.5 TIMP-1**

Tissue inhibitor of metalloproteinase-1 (TIMP-1) is a specific inhibitor that binds MMPs in 1:1 stoichiometry. In vertebrates, thus far four different TIMPs have been identified, and they are expressed during development and tissue remodeling at various levels. TIMP-1 is capable of inhibiting all known MMPs except MT1-MMP, and has a crucial function in maintaining a balance between ECM deposition and degradation under differing physiological conditions (Will 1996, Gomez 1997, Brew 2000). When MMP activities are unbalanced under pathological conditions, varying levels of TIMPs are considered important, because of their ability to directly affect MMP activity levels (Visse 2003).

Despite the major function of TIMP-1 as an inhibitor of MMPs, it takes part in tumor invasion and metastasis in a more complex, and sometimes even paradoxical, way.

Because overexpression of MMPs is considered to promote tumor progression, it would be expected that elevated levels of TIMP-1 would then inhibit this process. Paradoxically, several studies, first in colorectal cancer, have associated elevated levels of TIMP-1 with the most aggressive tumors and worse prognosis (Urbanski 1993, Zeng 1995). Investigations have suggested that TIMP-1 may have other proteinase-independent activities, including upregulation of anti-apoptotic proteins and vascular endothelial growth factors, affecting tumor angiogenesis and direct stimulation of cell proliferation (Hayakawa 1992, Yoshiji 1998, Egeblad 2002, Jiang 2002, Kessenbrock 2010).

High levels of TIMP-1 seem to correlate with poor prognosis in many cancers, so TIMP-1 has been under study as a potential prognostic biomarker, for example in breast and colon cancers, but it is not yet in clinical use (Egeblad 2002, Schrohl 2004, Würtz 2008, Birgisson 2010). In gastric cancer, several studies consider TIMP-1 as a prognostic biomarker for worse prognosis (Joo 2000, Yoshikawa 2001). Grunnet et al. reviewed TIMP-1 in gastric cancer and found 17 articles fulfilling the criteria; they concluded that elevated levels of TIMP-1 protein in either tumor tissue or in plasma associates with reduced survival in gastric cancer (Grunnet 2013).

## 7 AIMS OF THE STUDY

The purpose of the study was to evaluate the expression and prognostic significance of potential biomarkers in gastric cancer.

The specific aims were to study the prognostic value of

- PODXL immunohistochemical expression in relation to clinicopathological parameters by two different antibodies.
- PROX1 immunohistochemical expression in relation to clinicopathological parameters.
- UCHL5 immunohistochemical expression in relation to clinicopathological parameters.
- MMP-8 serum levels and immunohistochemical expression in relation to clinicopathological parameters.
- TIMP-1 serum levels in relation to clinicopathological parameters.





## 8 PATIENTS AND METHODS

### 8.1 Patients (I-IV)

A total of 650 gastric cancer patients underwent surgery for histologically verified gastric adenocarcinoma at the Department of Surgery, Helsinki University Hospital between 1983 and 2009. These studies are based on two tissue microarray (TMA) series. The first TMA series includes tissue samples from 337 patients operated on between 1983 and 1999 and is the material in Study I. The second TMA series includes 313 patients operated on from 2000 to 2009 and is the material in Studies II and IV. In Study III, both series (650) were combined.

The clinicopathological characteristics of the two study populations are presented in Table 3. Overall, 371 (57.1%) were operated on for curative intent, whereas 261 (40.2%) underwent palliative surgery. Data on cancer resectability was missing in 18 (2.7%) cases. Extended lymphadenectomy (D2-D2+) was done for 237 (36.5%). Preoperative treatment received 15 (2.3%), 157 (24.2%) received post-operative adjuvant treatment (101 chemotherapy, 4 radiotherapy, and for 52 both). Median age was 66.9 (interquartile range (IQR) 57.0-75.0). Median follow-up time was 1.6 years (IQR 0.6-4.7). The 5-year overall survival rate for the whole cohort was 36.2% (95% confidence interval (CI) 31.7-40.7%).

Survival data and cause of death for Studies I-IV came from patient records, the Population Register Centre of Finland, and Statistics Finland. The studies were approved by the Surgical Ethics Committee of Helsinki University Hospital (Dnro HUS 226/E6/06, extension TMK02 §66 17.4.2013), and the National Supervisory Authority of Welfare and Health gave permission to use the tissue samples without individual consent in these retrospective studies (Valvira Dnro 10041/06.01.03.01/2012).

**Table 3.** Clinicopathological characteristics of the two study populations.

	Study population 1983–1999	Study population 2000–2009
n (%)	337	313
<b>Age, years</b>		
< 66	165 (49.0)	148 (47.3)
≥ 66	172 (51.0)	165 (52.7)
<b>Gender</b>		
Male	174 (51.6)	152 (48.6)
Female	163 (48.4)	161 (51.4)
<b>Stage</b>		
I	100 (29.7)	62 (19.8)
II	41 (12.2)	72 (23.0)
III	96 (28.5)	115 (36.7)
IV	100 (29.7)	63 (20.1)
<b>Primary tumor, T</b>		
T1	59 (17.5)	49 (15.7)
T2	61 (18.1)	44 (14.1)
T3	154 (45.7)	98 (31.3)
T4	63 (18.7)	122 (39.0)
<b>Lymph node metastases, N</b>		
N0	152 (45.1)	104 (33.2)
N1	95 (28.2)	44 (14.1)
N2	89 (26.4)	72 (23.0)
N3		82 (26.2)
<b>Distant metastases, M</b>		
M0	244 (72.4)	250 (79.9)
M1	93 (27.6)	63 (20.1)
<b>Laurén classification</b>		
Intestinal	142 (42.1)	124 (39.6)
Diffuse	195 (57.9)	179 (57.2)
<b>Tumor size, cm</b>		
< 5	185 (54.9)	115 (36.7)
≥ 5	146 (43.3)	190 (60.7)

## 8.2 Tumor tissue specimens (I-IV)

Formalin-fixed and paraffin-embedded tumor samples were collected from the archives of the Department of Pathology, Helsinki University Hospital. The patient tissues were de-identified and analyzed anonymously. An experienced pathologist marked representative tumor areas for microarrays on hematoxylin- and eosin (H&E)-stained slides. In the first TMA series (Studies I and III) three 0.6-mm cores and in the second TMA series (Studies II-IV) four 1.0-mm cores were punched with

a semiautomatic tissue microarray instrument (Beecher Instruments, Silver Spring, MD, USA). The cores were embedded in paraffin as tissue-array blocks (Kononen 1998).

### 8.3 Immunohistochemistry (I-IV)

The tumor tissue microarrays blocks were freshly cut into 4- $\mu$ m thick sections, fixed on slides, and dried for 12 to 24 hours at 37°C. After deparaffinization in xylene, and rehydration through a gradually decreasing concentration of ethanol to distilled water, slides were treated in a PreTreatment module (Lab Vision Corp., Fremont, CA, USA) in antibody-specific buffer for 20 minutes at 98°C for antigen retrieval. Section staining was performed in an Autostainer 480 (Lab Vision) by the Dako REAL EnVision Detection system, Peroxidase/DAB+, Rabbit/Mouse (Dako, Glostrup, Denmark). Slides were incubated with the chosen antibody for one hour at room temperature. For a descriptive list of antibodies used (I-IV) see Table 4.

In Study I, we used two PODXL antibodies against different epitopes. The polyclonal antibody (HPA2110, Atlas Antibodies, Stockholm, Sweden) recognizes amino acid residues 278–415 of PODXL, and the monoclonal in-house antibody HES9 (produced by our collaborators at Fujirebio Diagnostics Ab, Gothenburg, Sweden) recognizes the amino acid residues 189–192 of PODXL. Both of these epitopes are located in the extracellular part of PODXL (Uhlén 2005, Pontén 2008, Kaprio 2014).

**Table 4.** Antibodies for immunohistochemistry

Antibody	Company	Dilution	Control tissue	Study
<b>PODXL HES9 mAb</b>	In-house	1:500	Kidney	I
<b>PODXL HPA2110 pAb</b>	Atlas Antibodies	1:250	Kidney	I
<b>PROX1 pAb</b>	R&D Systems	1:1800	Colon	II
<b>UCHL5 pAb</b>	Sigma Aldrich	1:800	Colon	III
<b>MMP-8 pAb</b>	In-house	1:400	Colon, breast	IV

Abbreviations: mAb = monoclonal antibody, pAb = polyclonal antibody

### 8.4 Scoring of samples (I-IV)

Tumor specimens were scored independently by two, and in Study III, by three researchers blinded to clinical status and outcome data. Samples with discordant scores were re-evaluated until consensus. There were three (Studies I and III) or four (Studies II-IV) distinct tumor cores per patient, with the highest score of each sample serving for further analysis. All antibodies (I-IV) stained mainly cytoplasmic in gastric cancer cells, with their intensity of staining graded from 0 to 3. Negative

immunoreactivity was scored as 0, weakly positive as 1, moderately positive as 2, and strongly positive as 3.

## **8.5 Serum samples (IV)**

Blood samples, in total from 233 patients, were collected within 24 days prior to the gastric cancer surgery. The majority of the samples (95.7%) were taken within 3 days (range 0-24 days) before the operation. The blood samples were centrifuged, and plasma and serum components stored as aliquots at -80°C until analysis. Serum MMP-8 concentrations were determined by time-resolved immunofluorometric assay (IFMA) (Medix Biochemica, Espoo, Finland) according to manufacturer's instructions; the detection limit for MMP-8 was 0.08 ng/ml (Tuomainen 2007). Serum levels of TIMP-1 were determined with a commercially available enzyme-linked immunosorbent assay (ELISA) kit according to manufacturer's instructions (Biotrak ELISA System; Amersham Biosciences, Buckinghamshire, UK) with a detection limit of 1.25 ng/ml (Lauhio 2016). For the calculation of MMP-8/TIMP-1 molar ratios, concentrations (ng/ml) were converted to molarities (mol/l) by use of the molecular weights of MMP-8 and TIMP-1 (Visse 2003).

## **8.6 Statistical analysis (I-IV)**

Immunohistochemical expressions were dichotomized for statistical purposes: PODXL, UCHL5, and MMP-8 as negative (score 0) vs. positive (scores 1-3), and PROX1 as low (0-1) vs. high (2-3) immunostaining. Associations between various immunoexpression and clinicopathological variables were assessed by the chi-square and Fisher's exact tests. Correlations between the two PODXL antibodies (Study I) were assessed by Spearman's correlation test. In Study IV, the Mann-Whitney U-test and Kruskal-Wallis test allowed determination of the significance of difference in biomarker median serum concentrations among gastric cancer subgroups. For serum biomarkers MMP-8 and TIMP-1 and for the MMP-8/TIMP-1 molar ratio (Study IV), we determined optimal cut-offs by the aid of receiver-operating characteristic (ROC) curves and found them to identify groups suitable for survival analyses. Cancer-specific survival was calculated from date of surgery to death from gastric cancer or until follow-up. Patients who died from causes other than gastric cancer were censored at the date of their death. Survival curves were constructed according to the Kaplan-Meier method and compared with the log-rank test. Uni- and multivariate survival analyses were performed with the Cox proportional hazard model according to the backward stepwise method. All statistical tests were two-sided. A p-value below 0.05 was considered statistically significant. Statistical analyses were performed using SPSS 20.0-25.0 software (IBM SPSS Statistics, Chicago, IL, USA).

## 9 RESULTS

### 9.1 Immunohistochemistry (I-IV)

The score distribution by the various antibodies studied is presented in Table 5.

In Study I, both PODXL antibodies stained evenly throughout the cytoplasm without nuclear nor cell membranous staining. Weak to strongly positive scores (1-3) were regarded as positive expression for the following analysis. Expression of PODXL by these two different antibodies correlated ( $r_s=0.455$ ,  $p<0.001$ , Spearman's rank correlation test).

In Study II, cytoplasmic PROX1 expression was negative or weakly positive in 217 (79.5%) cases and was regarded as low expression for final analysis. The other group, high expression, included 56 (20.5%) moderately or strongly positive tumor samples. The staining occurred mainly in the cytoplasm, but also, in some strongly stained samples, a little nuclear immunopositivity was detectable.

In Study III, cytoplasmic and nuclear UCHL5 staining occurred, but due to an overlap in a large number of samples, no separate evaluation of nuclear staining was possible. Cytoplasmic UCHL5 expression was negative in 111 (22.7%) and positive in 379 (77.3%) samples.

In Study IV, MMP-8 immunoexpression was also cytoplasmic, and neutrophils also showed MMP-8 immunopositivity. MMP-8 expression was negative in 157 (56.9%) and positive (scores 1-3) in 119 (43.1%) cases.

**Table 5.** Score distribution of immunohistochemical markers in Studies I-IV.

Tumor marker	Cytoplasmic expression score, n (%)				Total
	0	1	2	3	
<b>PODXL HES9</b>	67 (24.0)	137 (49.1)	54 (19.4)	21 (7.5)	279
<b>PODXL HPA2110</b>	113 (42.5)	120 (45.1)	29 (10.9)	4 (1.5)	266
<b>PROX1</b>	118 (43.2)	99 (36.3)	39 (14.3)	17 (6.2)	273
<b>UCHL5</b>	111 (22.7)	217 (44.3)	119 (24.3)	43 (8.8)	490
<b>MMP-8</b>	157 (56.9)	85 (30.8)	30 (10.9)	4 (1.4)	276

## 9.2 Association with clinicopathological characteristics (I-IV)

Associations of different biomarkers with clinicopathologic characteristics were analyzed by the chi-square test.

In Study I, positive PODXL staining by both antibodies (HPA2110 and HES9) associated with intestinal cancer type ( $p<0.001$  for both). Positive HES9 staining also associated with age 66 or over ( $p=0.001$ ) and with small-sized ( $\leq 5$  cm) tumors ( $p=0.024$ , Table 6).

In Study II, low PROX1 immunostaining associated with diffuse cancer type ( $p=0.002$ , Table 6).

In Study III, positive immunostaining of UCHL5 associated with intestinal cancer type ( $p=0.004$ , Table 6), but not with any other parameters studied.

In Study IV, negative MMP-8 immunoexpression associated with patient under 67 ( $p=0.007$ ), stage I cancer ( $p=0.022$ ), tumor classification T1 ( $p=0.005$ ), cancer without lymph node metastasis ( $p=0.016$ ), and with diffuse cancer type ( $p<0.001$ , Table 6).

**Table 6.** Association of tissue biomarkers with clinicopathological variables, NS= not significant ( $p\geq 0.05$ ).

	PODXL HPA2110	PODXL HES9	PROX1	UCHL5	MMP-8
<b>Age</b>	NS	$p=0.001$	NS	NS	$p=0.007$
<b>Gender</b>	NS	NS	NS	NS	NS
<b>TNM stage</b>	NS	NS	NS	NS	$p=0.022$
<b>pT-classification</b>	NS	NS	NS	NS	$p=0.005$
<b>pN-classification</b>	NS	NS	NS	NS	$p=0.016$
<b>pM-classification</b>	NS	NS	NS	NS	NS
<b>Laurén classification</b>	$p<0.001$	$p<0.001$	$p=0.002$	$p=0.004$	$p<0.001$
<b>Tumor size</b>	NS	$p=0.024$	NS	NS	NS

### 9.3 Serum MMP-8 and TIMP-1 results (IV)

Median MMP-8 serum level was 54.8 ng/ml (IQR 30.8-105 ng/ml) and for TIMP-1, 156 ng/ml (IQR 132-187 ng/ml). Median molar ratio of MMP-8/TIMP-1 was 0.153 (IQR 0.082-0.280). Serum levels of MMP-8 and TIMP-1 were higher in patients with the intestinal cancer type ( $p=0.044$ ,  $p=0.021$ , Mann-Whitney U-test). TIMP-1 serum levels were also higher among patients over age 67 ( $p<0.001$ ), with metastasized disease ( $p=0.035$ ), and in samples with positive MMP-8 immunohistochemistry ( $p=0.008$ ). Moreover, the MMP-8/TIMP-1 molar ratio was higher among patients under 67 years ( $p=0.034$ , Table 1 in Study IV).

### 9.4 Survival analysis (I-IV)

In Study I, Kaplan-Meier analysis showed significantly worse cancer-specific survival for patients with positive PODXL expression. Gastric cancer-specific 5-year survival, by polyclonal antibody HPA2110, was 24% (95% CI 16.9-31.1) for positive expression, compared to 43% (95% CI 33.7-52.9) for patients with negative expression ( $p=0.001$  log-rank test, Figure 6, Table 7). The 5-year survival rate of patients with PODXL-positive tumors by monoclonal HES9 antibody was 30% (95% CI 23.1-36.1), and with negative expression, 40% (95% CI 27.7-52.1;  $p=0.130$  log-rank test, Table 7). Positive PODXL was a marker of worse prognosis in the subgroups of younger ( $< 66$  years) patients ( $p=0.006$ ), for men ( $p=0.002$ ), diffuse cancer ( $p=0.001$ ), and TNM stage I ( $p=0.048$ ).

In Study II, the gastric cancer-specific survival for patients with high PROX-1 expression was significantly better than for patients with low immunoexpression. The 5-year survival rate for patients with high expression was 65.6% (95% CI 52.7–78.5), compared to 37.1% (95% CI 30.2–44.0) for patients with low expression ( $p=0.004$ , log-rank test, Figure 7, Table 7). In subgroup analysis, high PROX1 expression was a marker of better prognosis in subgroups of younger ( $< 66$  years) patients ( $p=0.007$ ), men ( $p=0.019$ ), patients with small ( $< 5$  cm) tumors ( $p=0.030$ ), and in the subgroup of intestinal cancer ( $p=0.025$ ).

In Study III, no significant difference emerged in cumulative survival between patients with UCHL5-negative or -positive immunostaining. The 5-year cancer-specific survival rate for the negative group was 31.3% (95% CI 22.5-40.4), and 37.7% (95% CI 32.5-42.8) for the positive group ( $p=0.107$ , log-rank test, Table 7). Positive UCHL5 was a marker of better prognosis in the subgroups of patients aged 66 or older ( $p=0.037$ ), in TNM stage I-II ( $p=0.025$ ), and in patients with small ( $< 5$ cm) tumors ( $p=0.001$ ).

In Study IV, for serum biomarkers MMP-8, TIMP-1, and the MMP-8/TIMP-1 molar ratio, we determined optimal cut-offs by the aid of receiver-operating characteristic (ROC) curves. The patients with serum MMP-8 lower than 31 ng/ml or over 131 ng/ml had a prognosis considerably worse than did patients with an intermediate (31-131 ng/ml) MMP-8 serum level ( $p=0.002$ , log-rank test, Figure 8A). The 5-year survival rate for patients with low serum MMP-8 was 29.7% (95% CI 17.2-42.2), 37.2% (95% CI 21.9-52.5) for high MMP-8 level, and 53.1% (95% CI 44.3-61.9) for intermediate level (Table 7). Patients with high ( $\geq 170$  ng/ml) serum TIMP-1 concentration had a poor prognosis and a 5-year survival rate of 30.6% (95% CI 20.2-41.0) compared to those of patients with low ( $<170$  ng/ml) level with a 5-year survival rate of 52.3% (95% CI 43.9-60.7) ( $p<0.001$ , log-rank test, Figure 8B, Table 7). The molar ratio of serum MMP-8/TIMP-1 had also two cut-offs, and patients with a low ( $< 0.07$ ) or high ( $> 0.30$ ) molar ratio had a worse prognosis than did those with an intermediate ratio ( $p=0.020$ , log-rank test, Figure 8C, Table 7). Differences in tissue MMP-8 immunoeexpression had no significant influence on gastric-cancer-specific survival of patients ( $p=0.178$ , Table 7).

In subgroup analysis, intermediate MMP-8 serum level (31-131 ng/ml) was a marker of better prognosis in subgroups of patients aged 67 or over ( $p=0.015$ ), in men ( $p=0.004$ ), in TNM stages I-II ( $p=0.003$ ), in pT2 ( $p<0.001$ ) and pT3 ( $p=0.011$ ) tumors, in lymph-node-positive cancers ( $p=0.037$ ), in cancers without distant metastasis ( $p<0.001$ ), in both intestinal ( $p=0.022$ ) and diffuse ( $p=0.038$ ) cancer, and in small ( $\leq 6$  cm) tumors ( $p=0.001$ ). Patients with low TIMP-1 concentration ( $< 170$  ng/ml) had a better prognosis in the subgroups of both age categories:  $< 67$  years ( $p=0.012$ ) and  $\geq 67$  ( $p=0.038$ ), in both genders: men ( $p=0.024$ ) and women ( $p=0.003$ ), in stages III-IV ( $p<0.001$ ), in pT4 tumors ( $p<0.001$ ), tumors with lymph-node metastasis ( $p<0.001$ ), tumors both without ( $p=0.018$ ) and with ( $p=0.016$ ) distant metastasis, and in both intestinal ( $p=0.002$ ) and diffuse ( $p=0.005$ ) type cancers, and in both size categories:  $\leq 6$  cm ( $p=0.024$ ) and  $> 6$ cm ( $p=0.002$ ). Negative tissue immunostaining of MMP-8 was a marker of better prognosis in women ( $p=0.026$ ) and among those with serum MMP-8 lower than 31 ng/ml ( $p=0.018$ ). When MMP-8 immunostainings were analyzed as two subgroups: negative and positive, we found that intermediate serum MMP-8 level (31-131 ng/ml) was a significant marker of better prognosis in both subgroups. In addition, low TIMP-1 level ( $< 170$  ng/ml) was a significant marker of better prognosis solely in the subgroup of MMP-8-positive immunostaining.



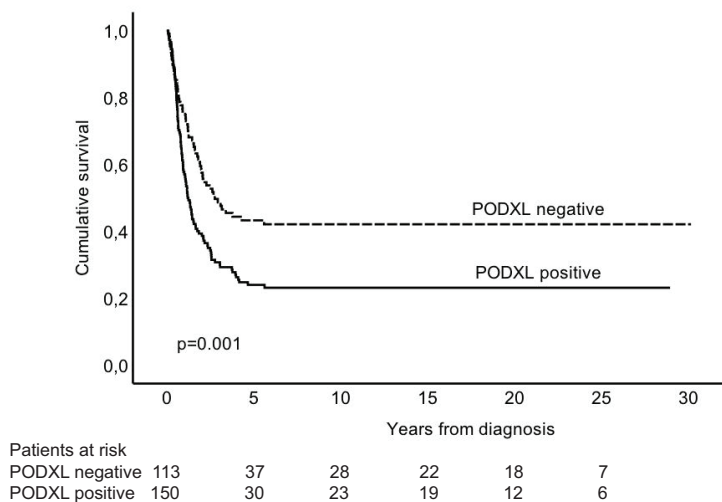

**Figure 6.** PODXL expression with polyclonal HPA2110 antibody and cancer-specific survival according to the Kaplan-Meier method, p-value for log-rank test.



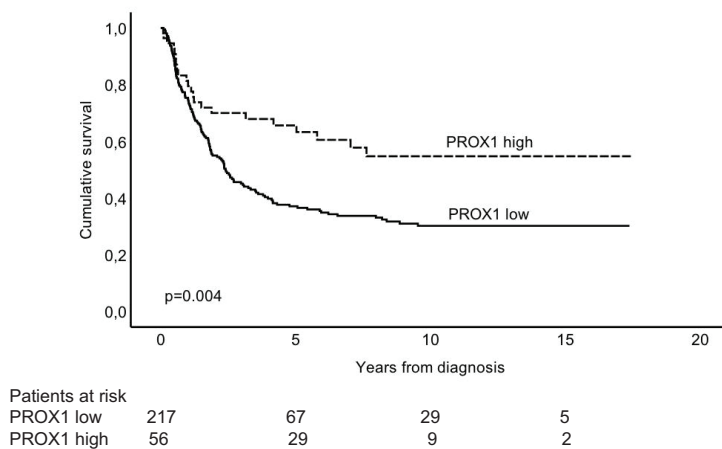

**Figure 7.** PROX1 expression and cancer-specific survival according to the Kaplan-Meier method p-value for log-rank test.



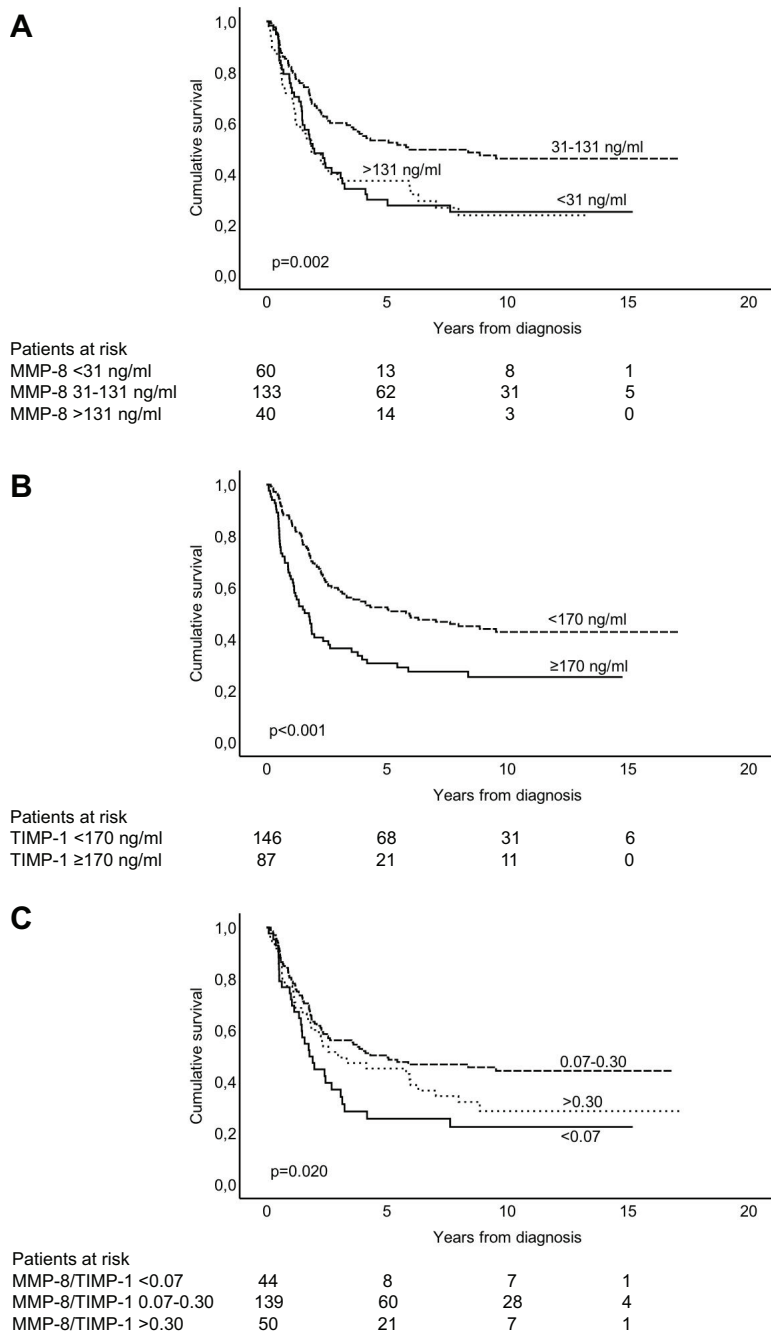

**Figure 8.** Serum levels of A) MMP-8, B) TIMP-1, and C) MMP-8/TIMP-1 molar ratio and cancer-specific survival according to the Kaplan–Meier method, p-value for log-rank test.

**Table 7.** Kaplan-Meier analysis for cancer-specific survival (CSS) stratified for different clinicopathological variables and biomarkers in gastric cancer patients; p-value for log-rank test.

	5-year CSS %	95% CI	p-value
<b>Gender</b>			
Male	46.3	37.7-54.9	0.461
Female	40.9	33.1-48.7	
<b>Age</b>			
< 67	47.2	39.2-55.2	0.053
≥ 67	39.3	31.1-47.5	
<b>Stage</b>			
I	93.0	86.3-99.7	<0.001
II	64.5	52.5-76.5	
III	23.6	15.4-31.8	
IV	5.70	0-12.0	
<b>Laurén classification</b>			
Intestinal	52.0	42.6-61.4	0.020
Diffuse	37.9	30.7-45.2	
<b>Tumor size</b>			
≤ 6 cm	59.1	51.5-66.7	<0.001
> 6 cm	21.5	13.9-29.1	
<b>PODXL HPA2110</b>			
Negative	24.0	16.9-31.1	<0.001
Positive	43.3	33.7-52.9	
<b>PODXL HES9</b>			
Negative	30.0	23.1-36.1	0.130
Positive	40.0	27.7-52.1	
<b>PROX1</b>			
Low	37.1	30.2-44.0	0.004
High	65.6	52.7-78.5	
<b>UCHL5</b>			
Negative	31.3	22.5-40.4	0.107
Positive	37.7	32.5-42.8	
<b>MMP-8</b>			
Negative	46.3	38.1-54.5	0.178
Positive	36.3	27.1-45.5	
<b>Serum MMP-8 (ng/ml)</b>			
< 31	29.7	17.2-42.2	0.002
31-131	53.1	44.3-61.9	
> 131	37.2	21.9-52.5	
<b>Serum TIMP-1 (ng/ml)</b>			
< 170	52.3	43.9-60.7	<0.001
≥ 170	30.6	20.2-41.0	
<b>Serum MMP-8/TIMP-1 molar ratio</b>			
< 0.07	25.5	11.6-39.4	0.020
0.07-0.30	50.2	41.6-58.8	
> 0.30	45.1	30.8-59.4	

## 9.5 Multivariable survival analysis (I-IV)

Cox regression analysis for different clinicopathological variables and markers studied in the study population undergoing surgery between 2000 and 2009 is in Table 8. Age, stage, Laurén classification, tumor size, PROX1, and serum TIMP-1 level served as independent prognostic factors in multivariable survival analysis. Separate multivariable models were calculated in each study, utilizing current study populations and survival data.

In Study I, PODXL expression of the polyclonal antibody HPA2110 was a significant independent prognostic factor (hazard ratio (HR) 3.17, 95% CI 1.37–7.34,  $p=0.007$ ). Other independent factors in multivariable analysis were tumor stage, grade, and DNA ploidy.

In Study II, PROX1 expression remained significant (HR 0.56, 95% CI 0.35–0.90,  $p=0.017$ ) in multivariable analysis, together with patient age, metastasized disease, and tumor size.

In Study III, UCHL5 expression did not fulfill the Cox assumption of proportional hazard ratios over time with all patients included for a multivariable model. Nevertheless, UCHL5 expression was a significant prognostic factor in multivariable analysis in subgroups of patients at disease stages I-II (HR 0.35, 95% CI 0.19–0.65,  $p=0.001$ ) and in patients with small ( $< 5$  cm) tumors (HR 0.39, 95% CI 0.23–0.66,  $p<0.001$ ).

In Study IV, high TIMP-1 serum level ( $\geq 170$  ng/ml) was an independent prognostic factor (HR 1.85, 95% CI 1.26–2.72,  $p=0.002$ ) in multivariable analysis. Patient age, TNM stage, and Laurén classification also served as independent factors. Serum level or tissue expression of MMP-8 were not performed by multivariable survival analysis.

**Table 8.** Cox regression analysis for cancer-specific survival of gastric cancer patients undergoing surgery between 2000 and 2009.

	Univariable survival analysis			Multivariable survival analysis		
	HR	95% CI	p-value	HR	95% CI	p-value
<b>Gender</b>						
Male	1.00			1.00		
Female	1.12	0.83-1.50	0.461	1.04	0.70-1.56	0.842
<b>Age</b>						
< 67	1.00			1.00		
≥ 67	1.33	1.00-1.79	0.054	1.87	1.24-2.81	0.003
<b>Stage</b>						
I	1.00			1.00		
II	5.44	2.25-13.1	<0.001	4.75	1.57-14.3	0.006
III	15.7	6.85-36.1	<0.001	15.2	5.38-42.7	<0.001
IV	46.2	19.6-109	<0.001	60.0	20.1-179	<0.001
<b>Laurén classification</b>						
Intestinal	1.00			1.00		
Diffuse	1.45	1.06-1.98	0.020	1.68	1.09-2.59	0.018
<b>Tumor size</b>						
≤ 6 cm	1.00			1.00		
> 6 cm	2.71	2.00-3.68	<0.001	1.66	1.10-2.49	0.015
<b>PROX1</b>						
Low	1.00			1.00		
High	0.52	0.33-0.81	0.004	0.57	0.33-0.96	0.036
<b>UCL5</b>						
Negative	1.00			1.00		
Positive	0.69	0.50-0.96	0.027	0.92	0.60-1.41	0.689
<b>MMP-8</b>						
Negative	1.00			1.00		
Positive	1.24	0.91-1.69	0.179	1.06	0.69-1.61	0.801
<b>Serum MMP-8 (ng/ml)</b>						
< 31	1.00			1.00		
31-131	0.56	0.38-0.84	0.004	0.69	0.44-1.09	0.114
> 131	0.92	0.57-1.48	0.724	1.03	0.59-1.78	0.927
<b>Serum TIMP-1 (ng/ml)</b>						
< 170	1.00			1.00		
≥ 170	1.93	1.37-2.72	<0.001	1.71	1.13-2.58	0.011



## 10 DISCUSSION

To the best of our knowledge, Studies I-IV show for the first time the prognostic significance of PODXL, PROX1, UCHL5, and MMP-8 expression in relation to clinicopathological variables in gastric cancer. In addition, TIMP-1 has proven to be a marker of poor prognosis, and we validated such a result in this gastric cancer cohort.

### 10.1 Biomarkers

#### 10.1.1 PODXL

Study I showed PODXL to be an independent marker of unfavorable prognosis in gastric cancer, because patients with PODXL-negative tumors survived significantly better; actually, among stage-I patients with a PODXL-negative tumor, only one died from cancer. After our study, Borg et al. validated this result by also showing that PODXL is an independent marker of reduced survival in their TMA series of both gastric cancer and esophageal adenocarcinoma (Borg 2016).

The staining of the two antibodies, commercially available polyclonal antibody HPA2110 and in-house monoclonal antibody HES9, differed in their intensity. Both stained throughout the cytoplasm, but the staining intensity and distribution of the monoclonal antibody was stronger than that of the polyclonal antibody. PODXL is a transmembrane protein, but this TMA series of gastric cancer showed no staining in cell nuclei or cell membranes. The explanation for this cytoplasmic, non-membranous, expression is unknown. Borg et al. used the same polyclonal antibody, and the staining was also mainly in the cytoplasm, sometimes in a granular pattern, and they observed some strong membranous component in a few samples (Borg 2016). Membranous staining has been detectable and has served as a prognostic cut-off (membranous vs. non-membranous) at least in colorectal and pancreatic cancers (Larsson 2012, Heby 2015, Saukkonen 2015). In pancreatic cancer, the staining was membranous by both of these same antibodies that we used (Saukkonen 2015).

Results by use of these two antibodies were not identical, and case-by-case expressions differed. The antibodies are known to recognize different epitopes in the extracellular part of the PODXL molecule, and it is possible that they describe a distinct biological phases of PODXL explaining why their results differed in this study. Earlier, in colorectal cancer, these same two antibodies revealed an interesting finding, in which the polyclonal antibody stained membranously, whereas monoclonal antibody positivity was mainly cytoplasmic. Strong positivity of both antibodies revealed a subgroup of colorectal cancer patients with even worse prognosis (Kaprio 2014). In gastric cancer, we found no similar relationship. The



number of positive immunostainings was much higher among colorectal cancer patients than in this gastric cancer material (94% vs. 58%). In addition, the PODXL positivity in gastric cancer was close to that seen in breast (40%) and ovarian cancer (67%), and lower than in the other study, involving gastric cancer (78%) (Somasiri 2004, Cipollone 2012, Borg 2016). Several reasons could explain this discrepancy, for example, an observer-dependent explanation such as setting the cut-off between negative and weak-positive staining scores. Further studies should determine optimal prognostic cut-offs, which may, of course, differ among cancer types.

The function of PODXL in carcinogenesis is largely unknown. One theory is that PODXL enhances cancer cell invasion and migration, and promotes metastatic potential. Other theories propose its evasion of natural killer cell-mediated cytotoxicity and regulation of glucose transporter surface expression (Schopperle 2010, Lin 2014, Amo 2015, Flores-Téllez 2015, Snyder 2015). One in vitro study of gastric cancer tissues showed that migration and invasion abilities were tightly associated with PODXL expression. This offers a promising possibility to design a novel target agent that could block PODXL, resulting in inhibition of gastric cancer cell migration and invasion (Zhang 2017). In future, we need more research focused on the biological role of PODXL in various malignancies.

A recent systematic review and meta-analysis summarized studies related to the prognostic significance of PODXL expression among cancers. These 12 studies, comprising totally 5309 patients, concluded that high PODXL expression is an effective predictor of cancer and could be utilized as a promising prognostic biomarker (Wang 2016).

### **10.1.2 PROX1**

Study II demonstrated that PROX1 is an independent marker of better prognosis in gastric cancer. This was the first study utilizing our new TMA series comprising gastric cancer tissue samples from patients operated on between 2000 and 2009 at Helsinki University Hospital. This series contains one additional tumor spot and the width of each spot is also greater than in our earlier TMA series.

PROX1 expression was visible throughout the cytoplasm, and some nuclear positivity was noted in a few strongly stained samples. Other studies have reported both cytoplasmic and nuclear immunostaining in gastric cancer (Taban 2014, Park 2017). Among cancers, staining pattern tends to differ. Nuclear staining is observable in colonic and hepatocellular cancers and in gliomas, whereas mainly cytoplasmic staining occurs in pancreatic cancer (Shimoda 2006, Elsir 2010, Skog 2011, Saukkonen 2016). The purpose of cytoplasmic expression is unknown. One theory is that PROX1 is enriched and activated in the cytoplasm before its translocation to the nucleus to become functionally active (Skog 2011).

As a transcription factor, PROX1 is a key regulatory protein in the development of various organs and is involved in many biological processes concerning cell-fate determination and progenitor-cell regulation. PROX1 may also exhibit tumor-suppressive or tumor-promoting effects, depending on tissue context, as is evident in several cancers studied. Positive PROX1 expression is associated with favorable prognosis, at least in pancreatic and hepatocellular cancers, and in carcinoma of the biliary system (Shimoda 2006, Laerm 2007, Saukkonen 2016). However, high PROX1 levels are associated in many cancer types with poor patient outcome, for example, in colorectal cancer, in rectal neuroendocrine tumors, and in renal cell carcinoma (Petrova 2008, Skog 2011, Lv 2014, Jernman 2015). This diversity of expression makes PROX1 an interesting and challenging molecule as a potential biomarker in cancers.

Few studies have concerned PROX1 in gastric cancer, and the results have been interestingly different from ours. Park et al. analyzed PROX1 by silencing its expression in gastric cancer cell lines and found this to inhibit cell proliferation. They suggested that PROX1 may regulate cell fate by reducing apoptosis as well as by promoting proliferation in gastric cancer cell lines. In the same study, they also studied the prognostic influence of PROX1 in gastric cancer patient samples by immunohistochemistry, finding that positive PROX1 expression associated with poor prognosis (Park 2017). Reasons for these contradicting results may be several. Their patient material differed from ours, as they did not include metastatic cancer at all, the antibodies were not the same, and the staining and scoring methods also differed from ours. Zhang et al. studied microRNA, specifically miR-489 in gastric cancer tissue and cell lines. They suggest that PROX1 is a direct target for miR-489, and PROX1 depletion would then suppress cell proliferation. Based on these findings, they hypothesized that low PROX1 expression would correlate with better patient prognosis (Zhang 2016). This fascinating discrepancy intrigues researchers considering on the role of PROX1 in gastric cancer and its effects on patient prognosis.

### **10.1.3 UCHL5**

Positive UCHL5 expression revealed better survival in subgroups of stages I-II cancer, small tumor size (< 5cm), and age 66 or older. In our whole patient cohort of gastric cancer, the difference between positive and negative staining remained nonsignificant in survival analysis.

Our immunohistochemical staining pattern was mainly cytoplasmic, with some nuclear staining. Because of overlapping of cytoplasmic and nuclear staining in a large number of samples, only cytoplasmic staining was evaluated. In other immunohistochemical studies, the staining in colorectal cancer, was cytoplasmic, but in pancreatic cancer, mainly nuclear (Arpalahti 2017).

Earlier, high UCHL5 expression was associated with poor survival and cancer recurrence in hepatocellular carcinoma, esophageal cell carcinoma, and epithelial ovarian cancer (Chen 2012, Fang 2013, Wang 2014). Our opposite result in gastric cancer is more in concordance with results in colorectal and pancreatic cancers achieved by a similar immunohistochemical staining method with the same antibody (Arpalahti 2017). Reasons for the differences are unknown. Study methods were different, for example Western blot in hepatocellular and ovarian cancers, and importantly, UCHL5 has high tissue-specificity in expression pattern and may play a different role in different cancer tissues.

Several studies have focused on the potential mechanism of UCHL5 in cancer. Thus far, UCHL5 and upregulation of transforming growth factor- $\beta$  (TGF- $\beta$ ) signaling in tumors are quite clear (Wicks 2005, 2006, Cutts 2011). UCHL5 and TGF- $\beta$  signaling studies have showed that UCHL5-selective knockdown reduces the levels of certain TGF- $\beta$ -dependent target genes, which are vital proteins in promoting tumor migration and invasion (Fang 2017). Other potential roles of UCHL5 have been studied, for example, by functional proteomic analyses aiming to screen proteins interacting with UCHL5 in cancer cells. UCHL5 promotes migration and invasion of hepatocellular carcinoma cells (Fang 2013). Thus far, the knowledge of the effects of UCHL5 in cancer is limited. Additional studies will lead to understanding of the deeper mechanism behind the effects of UCHL5 in cancer.

#### **10.1.4 MMP-8 and TIMP-1**

Gastric cancer patients with either low or high preoperative serum MMP-8 had a significantly more unfavorable prognosis. This study also showed that elevated serum TIMP-1 level serves as an independent marker of poor prognosis, as earlier demonstrated. Knowing how these two, MMP-8 and TIMP-1, interact with each other, it was interesting to calculate the molar ratio of these two molecules. Patients with low or high MMP-8/TIMP-1 molar ratios had a considerably worse prognosis. We also studied tissue MMP-8 by immunohistochemistry but found it to have no influence on gastric cancer prognosis.

Traditionally, tumor markers have used only one cut-off, separating the patients into those with good or with poor prognosis. Otherwise, some linear model would show what happens to survival when concentration of tumor marker changes. Our nonlinear serum MMP-8 results indicate a need for a physiological balance of MMP-8. A physiological level of MMP-8 is most favorable for the patient with gastric cancer, because as either excess or lack of MMP-8 favors cancer aggressiveness.

MMP-8 is an intriguing molecule with its immunoregulating and also antitumor properties. Its role in cancer has not been studied extensively. MMP-8 substrates include collagen, protease inhibitors, proteases, growth factors, cell-adhesion proteins, and cytokines, and it is expressed by a wide range of different cells, for example, neutrophils, macrophages, and plasma cells (Van Lint 2006, López-Otín

2009). Based on this knowledge that MMP-8 takes part in many biological processes, its antitumor properties do not cause surprise. As MMP-8 has an ability to modulate tumor cell adhesion and invasion and participate in inflammatory mediator processing, MMP-8-deficient mice can develop skin tumors and tongue cancer more often than do wild-type mice (Balbín 2003, Gutiérrez-Fernández 2008, Korpi 2008). In breast-cancer cells, MMP-8 expression causes a decrease in tumor growth and lung metastasis formation, providing evidence of MMP-8 antitumor function in cancer and metastasis (Soria-Valles 2014). Korpi et al. showed also that in a clinical tongue-cancer patient cohort, MMP-8 expression is significantly associated with better survival (Korpi 2008). However, the opposite findings exist, as with elevated MMP-8 expression is also linked to advanced cancer type and poor patient outcome in hepatocellular carcinoma, in colorectal cancer, and in ovarian cancer (Stadlmann 2003, Väyrynen 2012, Lempinen 2013). This phenomenon, that patients with intermediate MMP-8 survive best, has not yet been described. The role of MMP-8 in gastric cancer seems more complex than that of other MMPs.

Unexpectedly, tissue MMP-8, studied by immunohistochemistry, had no effect on patient survival. MMP-8 immunostaining was mainly cytoplasmic, and neutrophils showed MMP-8 immunopositivity, as well. Approximately half the samples were negative (57%). MMP-8 immunoexpression in malignant diseases has been studied to a lesser extent, but the cytoplasmic staining pattern tended to be similar, at least in ovarian and colorectal cancers (Stadlmann 2003, Väyrynen 2012). This result shows that the same biomarker's serum level and tissue expression do not necessarily correlate, as would have been expected. Peripheral blood MMP levels are thought to reflect local MMP concentrations in the tumor microenvironment, but differences appear in tumor tissue expression and amounts of active MMP-8 in the circulation. The active serum MMP-8 we detected may also originate from different sources related to cancer, such as from stroma, rather than from the tumor cells.

High TIMP-1 level predicted worse prognosis as expected on the basis of earlier studies (Joo 2000, Yoshikawa 2001, Wang 2006, Mroczko 2009, Kemik 2011, Grunnet 2013). TIMP-1 is one of the naturally occurring inhibitors of MMPs, and the balance between expression of MMPs and TIMPs during tumor progression is interesting. High TIMP-1 level would thus associate with tumor progression and unfavorable patient outcome, but would not cause it (Egeblad 2002). However, TIMP-1 tends to have also an independent role in cancer progression by its ability to inhibit apoptosis, to induce angiogenesis, and to stimulate cell proliferation (Yoshiji 1998, Jiang 2001,2002, Egeblad 2002, Liu 2005, Kessenbrock 2010). These independent effects may lead to cancer cell spread and cause metastasized disease.

TIMP-1 is a biomarker evaluated mostly for prognostics, but also for a predictive and diagnostic purpose in a few cases (Grunnet 2013). In gastric cancer, reports concerning serum levels of TIMP-1 show elevated TIMP-1 levels to associate with poor prognosis (Wang 2006, Mroczko 2009, Kemik 2011). One earlier study showed the prognostic value of tissue TIMP-1 as an independent factor of poor prognosis

(Mimori 1997). Apart from that, only one study, used disease-specific survival as an endpoint when calculating survival, as we did (Joo 2000). Based on these, this study strengthens knowledge of TIMP-1 as an independent prognostic biomarker in gastric cancer.

TIMP-1 binds MMPs in a 1:1 stoichiometry, and we calculated the molar ratio of these two molecules, as we already had measured the serum levels of both. We found two cut-offs for MMP-8/TIMP-1 molar ratio, and patients with a low or high molar ratio had worse prognosis than did those with an intermediate ratio, as expected after the nonlinear MMP-8 result.

## **10.2 Strengths and limitations of study materials and methods**

The study material consists of two TMA series collected from tumor tissue samples from patients operated on during a period of 26 years (1983 to 1999 and 2000 to 2009). During these years, TNM classification, surgical techniques, and oncological treatments have, of course, developed. Based on this, one aim of this thesis project was to construct the later TMA series, collect the needed patient data, and apply it to biomarker studies. During this project, survival data and cause of death have been updated regularly. Thus one notable strength of this work is its large and well-characterized patient cohort with reliable and long clinical follow-up and survival data.

Oncological treatment of gastric cancer has changed greatly. Nowadays, guidelines recommend perioperative (pre- and postoperative) chemotherapy for patients with resectable ( $\geq$  stage IB) gastric cancer (Smyth 2016). This implies effects from chemotherapy already evident in surgical tumor-tissue samples. The behavior of antibodies in this kind of tissue may differ from that in untreated tissue. In the first TMA series, none of the patients, and in the later series only 15 patients (2.3%) received preoperative therapy; we did not exclude those.

The TMA technique, used in all four studies, is suitable to analyze large patient cohorts with a homogenous staining method, but allows analysis of only a small portion of each tumor. When considering tumor heterogeneity and the surrounding stroma, this could cause misinterpretation. With adequate sampling of at least three histologically representative spots, the TMA method allows results in concordance with those from whole-tissue samples (Kononen 1998, Kallioniemi 2001, Torhorst 2001).

## 10.3 Future prospects

None of the biomarkers studied in this thesis have sufficient evidence to support clinical practice as yet. More studies should examine the markers' behavior in healthy and malignant tissues as well as ways to finally apply that information to clinical practice and for the benefit of patients. Some fascinating specific questions for future prospects arose in the writing of this thesis.

PODXL would also provide promising help as a diagnostic tool. It would be interesting to investigate whether serum PODXL would also prove useful in the diagnosis of gastric cancer as it is in pancreatic cancer. One recent study showed that actually serum levels of PODXL were higher in pancreatic cancer patients than in healthy controls, and the authors suggest that increased expression of serum PODXL is more accurate for the diagnosis of pancreatic cancer than serum CA19-9 (Taniuchi 2018).

Both tissue- and blood biomarkers should ideally predict the effect of an oncological treatment such as KRAS and cetuximab in colorectal cancer, as well as HER-2 and trastuzumab in breast and gastric cancers (Ross 2003, Lièvre 2008, Okines 2012). In addition to the prognostic value of TIMP-1, it has been studied also as a promising biomarker to predict its effect on chemotherapy. In breast cancer, what has been shown is that low TIMP-1 is associated with better response to anthracycline-based chemotherapy (Ejlertsen 2010). In colorectal cancer, TIMP-1 plasma levels are associated with response to treatment and with survival benefit when treatment is with irinotecan and 5-fluorouracil, but not when 5-fluorouracil is combined with oxaliplatin (Sørensen 2007, Frederiksen 2011). These chemotherapy agents are treatment options also for gastric cancer; similar studies would thus be interesting and useful in gastric cancer as well.

Studies comparing expression of certain biomarkers and differences between their tissue and blood levels would be beneficial. Discrepancies can be notable, as we noticed with MMP-8. For example, in colorectal and breast cancers, no correlation exists between plasma or serum levels of TIMP-1 when compared to their tissue levels (Schrohl 2008, Sørensen 2008). These reports suggest that cancer-related factors other than only marker concentration in tissue may influence its level in plasma or serum.

The use of different combinations or even larger panels of biomarkers would enhance their reliability and value. One proposal is to combine the promising new markers with ones already in clinical practice, as a Danish study found that when combining plasma TIMP-1 and CEA protein measurements; that combination was noted as of potential aid in early detection of colorectal cancer (Nielsen 2011).



## 11 CONCLUSIONS

- PODXL expression in tumor tissue is an independent marker in gastric cancer of poor prognosis.
- High cytoplasmic PROX1 tumor expression is an independent marker in gastric cancer of better prognosis.
- In subgroups of stage I-II, small (< 5 cm) tumor size, and age 66 or older, cytoplasmic UCHL5 expression in tumor tissue is linked to better gastric cancer prognosis.
- Patients with either low or high preoperative serum MMP-8 have a significantly unfavorable gastric cancer prognosis.
- High preoperative serum TIMP-1 is an independent prognostic factor of worse prognosis in gastric cancer.





## 12 ACKNOWLEDGEMENTS

This study was carried out at the Department of Surgery and at the Department of Pathology, University of Helsinki and Helsinki University Hospital, and at the Research Programs Unit, Translational Cancer Biology, University of Helsinki during 2013 to 2018. I am thankful for the excellent research facilities. The Doctoral Programme in Clinical Research receives my acknowledgement for the educational opportunities provided.

I am grateful to Faculty of Medicine, University of Helsinki and Helsinki University Hospital for the privilege of working as a doctoral candidate position during 2016 to 2017 providing me both financial support and valuable time for research work. Finska läkaresällskapet, the Kurt och Doris Palander Foundation, and the Professor Martti I. Turunen Foundation have financially supported this work; all are sincerely acknowledged.

*Professor Pauli Puolakkainen* and my superiors at the Department of Gastrointestinal Surgery, Helsinki University Hospital, *Docents Esko Kemppainen, Leena Halme, and Leena Kylänpää* deserve sincere thanks for making it possible to combine clinical work and research, and for creating scientific and encouraging atmosphere in our department.

I express my warmest gratitude to my supervisors *Professor Caj Haglund and Camilla Böckelman, MD, PhD*. You together have been such a great combination of true experience and knowledge with a fresh and ambitious attitude towards science; the best I could have wished for. Caj, I want to thank you for your always positive and encouraging approach. Whenever I faced problems or setbacks during this project I was confident for finding better solutions with you. Camilla, you have been such a precious support for me with your hands-on advices and even with the best and fastest IT help I have ever met. Thank you for your friendship and sharing the experience as a resident surgeon.

I warmly thank the reviewers of this thesis, *Professor Tuomo Karttunen and Docent Vesa Koivukangas*, for their efficient work and all the valuable and constructive comments.

My co-authors and collaborators are sincerely acknowledged for their valuable contributions. *Jaana Hagström* has played an irreplaceable role in my research work with her very effective and at the same time high-quality expertise in pathology. *Arto Kokkola* deserves warm appreciation for providing clinical materials. *Harri Mustonen* I warmly thank for all the help with statistics. *Timo Sorsa, Taina Tervahartiala, Leena Arpalahti, Carina Holmberg-Still, Pauliina Kallio, Christian Fermér, and Olle Nilsson* receive my greatest thanks.

*Carol Norris* is acknowledged for the fast and high-quality review of the language.

*Elina Aspiala* has provided an enormous support with practical advices and with such an optimistic encouragement to my work. *Päivi Peltokangas* provided excellent technical assistance.

The research life would have not been the same without the great research fellows *Heini, Kaisa, Nora, Mira*, and all the other members of our Whatsapp-group called “Cajn tyypit”. Thank you for your friendship and company at our office in Terkko, and for sharing the setbacks and success during this project.

I thank all senior and resident colleagues at the Department of Gastrointestinal Surgery in Helsinki University Hospital, at Department of Surgery in Päijät-Häme Central Hospital, and at Department of Surgery in Porvoo Hospital for your support and for teaching me to grow as a surgeon during my surgical residency. I am grateful to *Aleksi Lähdesmäki* who originally introduced Caj and his research project to me. *Mia Rainio* deserves a big hug for being a great tutor for me and for originally inspiring me to specialize to gastrointestinal surgery.

My dear colleagues and friends from medical school are all warmly thanked. I owe special thanks to *Karo, Riitta*, and *Mimmi* for your friendship and support during this project.

I want to thank all my friends outside of work; especially *Hanna, Sini-Maaria, Annaliina*, and *Emma* for your true and long-lasting friendship. Sometimes, you have believed in me more than I, and reminded me how important our shared joyful moments are. *Marja* is also acknowledged for the top-level artwork for this thesis.

My family deserves my deepest thanks for love and support. I am grateful to my parents *Riitta* and *Tapio*, for your always unselfish help in spite of the subject or moment, and for your unconditional love during my life. You have raised me up to follow my dreams and reach for them by encouraging me to study the subjects I am interested in. My brother *Eino* and your family *Ulla, Lilja*, and *Lauri* you have always been there for me. *Arimo*, I am ultimately grateful and lucky for having you beside me. Your positive and hard-working attitude has inspired me to finish this thesis. Thank you for sharing your life and sailing with me.

Helsinki, October 2018

*Alli Laitinen*

## 13 REFERENCES

- Abate-Shen C. 2002. Deregulated homeobox gene expression in cancer: cause or consequence? *Nat Rev Cancer* 2:777-85.
- Abraham-Machado LF, Scapulatempo-Neto C. 2016. HER2 testing in gastric cancer: An update. *World J Gastroenterol* 22:4619-25.
- Aguilera A, Gómez-González B. 2008. Genome instability: a mechanistic view of its causes and consequences. *Nat Rev Genet* 9:204-17.
- Ahn S, Lee S, Kim Y, Kim A, Shin N, Choi K, Lee C, Huh G, Kim K, Setia N, Lauwers G, Park D. 2017. High-throughput protein and mRNA expression-based classification of gastric cancers can identify clinically distinct subtypes, concordant with recent molecular classifications. *Am J Surg Pathol* 41:106–15.
- Al-Shami A, Jhaveri KG, Vogel P, Wilkins C, Humphries J, Davis JJ, Xu N, Potter DG, Gerhardt B, Mullinax R, Shirley CR, Anderson SJ, Oravec T. 2010. Regulators of the proteasome pathway, Uch37 and Rpn13, play distinct roles in mouse development. *PLoS One* 5:e13654.
- Amo L, Tamayo-Orbegozo E, Maruri N, Buqué A, Solaun M, Riñón M, Arrieta A, Larrucea S. 2015. Podocalyxin-like protein 1 functions as an immunomodulatory molecule in breast cancer cells. *Cancer Lett* 368:26-35.
- Angeles G, Ianora AA, Scardapane A, Pedote P, Memeo M, Rotondo A. 2001. Role of computerized tomography in the staging of gastrointestinal neoplasms. *Semin Surg Oncol* 20:109-21.
- Archie V, Kauh J, Jones DV Jr, Cruz V, Karpeh MS Jr, Thomas CR Jr. 2006. Gastric cancer: standards for the 21st century. *Crit Rev Oncol Hematol* 57:123-31.
- Arpalahti L, Hagström J, Mustonen H, Lundin M, Haglund C, Holmberg CI. 2017. UCHL5 expression associates with improved survival in lymph-node-positive rectal cancer. *Tumour Biol* 39:1010428317716078.
- Arpalahti L, Saukkonen K, Hagström J, Mustonen H, Seppänen H, Haglund C, Holmberg CI. 2017. Nuclear ubiquitin C-terminal hydrolase L5 expression associates with increased patient survival in pancreatic ductal adenocarcinoma. *Tumour Biol* 39:1010428317710411.
- Bacani J, Zwingerman R, Di Nicola N, Spencer S, Wegrynowski T, Mitchell K, Hay K, Redston M, Holowaty E, Huntsman D, Pollett A, Riddell R, Gallinger S. 2005. Tumor microsatellite instability in early onset gastric cancer. *J Mol Diagn* 7:465-77.
- Bae JM, Lee EJ, Guyatt G. 2008. Citrus fruit intake and stomach cancer risk: a quantitative systematic review. *Gastric Cancer* 11:23-32.

- Balbín M, Fuego A, Tester AM, Pendás AM, Pitiot AS, Astudillo A, Overall CM, Shapiro SD, López-Otín C. 2003. Loss of collagenase-2 confers increased skin tumor susceptibility to male mice. *Nat Genet* 35:252-7.
- Bang YJ, Kim YW, Yang HK, Chung HC, Park YK, Lee KH, Lee KW, Kim YH, Noh SI, Cho JY, Mok YJ, Kim YH, Ji J, Yeh TS, Button P, Sirzén F, Noh SH: CLASSIC trial investigators. 2012. Adjuvant capecitabine and oxaliplatin for gastric cancer after D2 gastrectomy (CLASSIC): a phase 3 open-label, randomised controlled trial. *Lancet* 379:315-21.
- Bang YJ, Van Cutsem E, Fevereislova A, Chung HC, Shen L, Sawaki A, Lordick F, Ohtsu A, Omuro Y, Satoh T, Aprile G, Kulikov E, Hill J, Lehle M, Rüschoff J, Kang YK: ToGA Trial Investigators. 2010. Trastuzumab in combination with chemotherapy versus chemotherapy alone for treatment of HER2-positive advanced gastric or gastro-oesophageal junction cancer (ToGA): a phase 3, open-label, randomised controlled trial. *Lancet* 376:687-97.
- Beghelli S, de Manzoni G, Barbi S, Tomezzoli A, Roviello F, Di Gregorio C, Vindigni C, Bortesi L, Parisi A, Saragoni L, Scarpa A, Moore PS. 2006. Microsatellite instability in gastric cancer is associated with better prognosis in only stage II cancers. *Surgery* 139:347-56.
- Begg CB, Cramer LD, Hoskins WJ, Brennan MF. 1998. Impact of hospital volume on operative mortality for major cancer surgery. *JAMA* 280:1747-51.
- Bennett C, Wang Y, Pan T. 2009. Endoscopic mucosal resection for early gastric cancer. *Cochrane Database Syst Rev* 4:CD004276.
- Berretta M, Cappellani A, Lleshi A, Di Vita M, Lo Menzo E, Bearz A, Galvano F, Spina M, Malaguarnera M, Tirelli U, Berretta S. 2012. The role of diet in gastric cancer: still an open question. *Front Biosci* 17:1640-7.
- Bertuccio P, Chatenoud L, Levi F, Praud D, Ferlay J, Negri E, Malvezzi M, La Vecchia C. 2009. Recent patterns in gastric cancer: a global overview. *Int J Cancer* 125:666-73.
- Binder ZA, Siu IM, Eberhart CG, Ap Rhys C, Bai RY, Staedtke V, Zhang H, Smoll NR, Piantadosi S, Piccirillo SG, Dimeco F, Weingart JD, Vescovi A, Olivi A, Riggins GJ, Gallia GL. 2013. Podocalyxin-like protein is expressed in glioblastoma multiforme stem-like cells and is associated with poor outcome. *PLoS One* 8:e75945.
- Birgisson H, Nielsen HJ, Christensen IJ, Glimelius B, Brünner N. 2010. Preoperative plasma TIMP-1 is an independent prognostic indicator in patients with primary colorectal cancer: a prospective validation study. *Eur J Cancer* 46:3323-31.
- Birkman EM, Mansuri N, Kurki S, Ålgars A, Lintunen M, Ristamäki R, Sundström J, Carpén O. 2017. Gastric cancer: immunohistochemical classification of molecular subtypes and their association with clinicopathological characteristics. *Virchows Arch* doi: 10.1007/s00428-017-2240-x.

- Birkmeier JD, Siewers AE, Finlayson EV, Stukel TA, Lucas FL, Batista I, Welch HG, Wennberg DE. 2002. Hospital volume and surgical mortality in the United States. *N Engl J Med* 346:1128-37.
- Bissell MJ, Radisky D. 2001. Putting tumours in context. *Nat Rev Cancer* 1:46-54.
- Boman K, Larsson AH, Segersten U, Kuteeva E, Johannesson H, Nodin B, Eberhard J, Uhlén M, Malmström PU, Jirstrom K. 2013. Membranous expression of podocalyxin-like protein is an independent factor of poor prognosis in urothelial bladder cancer. *Br J Cancer* 108:2321-8.
- Bonenkamp JJ, Songun I, Welvaart K, van de Velde CJH, Hermans J, Sasako M, Plukker JTM, van Elk P, Obertop H, Gouma DJ, Taat CW, van Lanschot J, Mever S, de Graaf PW, von Mevenfeldt MF, Tilanus H. 1995. Randomised comparison of morbidity after D1 and D2 dissection for gastric cancer in 996 Dutch patients. *Lancet* 345:745-8.
- Borg D, Hedner C, Nodin B, Larsson A, Johnsson A, Eberhard J, Jirstrom K. 2016. Expression of podocalyxin-like protein is an independent prognostic biomarker in resected esophageal and gastric adenocarcinoma. *BMC Clin Pathol* 16:13.
- Bouché O, Raoul JL, Bonnetain F, Giovannini M, Etienne PL, Lledo G, Arsène D, Paitel JF, Guérin-Meyer V, Mitry E, Buecher B, Kaminsky MC, Seitz JF, Rougier P, Bedenne L, Milan C; Fédération Francophone de Cancérologie Digestive Group. 2004. Randomized multicenter phase II trial of a biweekly regimen of fluorouracil and leucovorin (LV5FU2), LV5FU2 plus cisplatin, or LV5FU2 plus irinotecan in patients with previously untreated metastatic gastric cancer: a Federation Francophone de Cancerologie Digestive Group Study--FFCD 9803. *J Clin Oncol* 22:4319-28.
- Bozzetti F, Marubini E, Bonfanti G, Miceli R, Piano C, Gennari L. 1999. Subtotal versus total gastrectomy for gastric cancer: five-year survival rates in a multicenter randomized Italian trial. Italian Gastrointestinal Tumor Study Group. *Ann Surg* 230:170-8.
- Brew K, Dinakarandian D, Nagase H. 2000. Tissue inhibitors of metalloproteinases: evolution, structure and function. *Biochim Biophys Acta* 1477:267-83.
- Brierley J, Gospodarowicz MK, Wittekind C (eds). 2017. *TNM Classification Of Malignant Tumours*, 8<sup>th</sup> Edition. Wiley-Blackwell, Chichester, West Sussex, UK.
- Burbidge S, Mahady K, Naik K. 2013. The role of CT and staging laparoscopy in the staging of gastric cancer. *Clin Radiol* 68:251-5.
- Cancer Genome Atlas Research Network. 2014. Comprehensive molecular characterization of gastric adenocarcinoma. *Nature* 513: 202–209.
- Camargo MC, Kim WH, Chiaravalli AM, Kim KM, Corvalan AH, Matsuo K, Yu J, Sung JJ, Herrera-Goepfert R, Meneses-Gonzalez F, Kijima Y, Natsugoe S, Liao

## References

- LM. Lissowska J, Kim S, Hu N, Gonzalez CA, Yatabe Y, Korivama C, Hewitt SM, Akiba S, Gullev ML, Taylor PR, Rabkin CS. 2014. Improved survival of gastric cancer with tumour Epstein-Barr virus positivity: an international pooled analysis. *Gut* 63:236-43.
- Catalano V, Labianca R, Beretta GD, Gatta G, de Braud F, Van Cutsem E. 2009. Gastric cancer. *Crit Rev Oncol Hematol* 71:127-64.
- Chen K, Pan Y, Cai JQ, Xu XW, Wu D, Mou YP. 2014. Totally laparoscopic gastrectomy for gastric cancer: a systematic review and meta-analysis of outcomes compared with open surgery. *World J Gastroenterol* 20:15867-78.
- Chen K, Pan Y, Zhai ST, Yu WH, Pan JH, Zhu YP, Chen OL, Wang XF. 2017. Totally laparoscopic versus open total gastrectomy for gastric cancer: A case-matched study about short-term outcomes. *Medicine (Baltimore)* 96:e8061.
- Chen Y, Fu D, Xi J, Ji Z, Liu T, Ma Y, Zhao Y, Dong L, Wang Q, Shen X. 2012. Expression and clinical significance of UCH37 in human esophageal squamous cell carcinoma. *Dig Dis Sci* 57:2310-7.
- Cipollone JA, Graves ML, Köbel M, Kalloger SE, Poon T, Gilks CB, McNagny KM, Roskelley CD. 2012. The anti-adhesive mucin podocalyxin may help initiate the transperitoneal metastasis of high grade serous ovarian carcinoma. *Clin Exp Metastasis* 29:239-52.
- Coburn NG. 2010. Improving survival for gastric cancer patients--the role of the surgeon. *J Surg Oncol* 101:103-4.
- Correa P. 1992. Human gastric carcinogenesis: a multistep and multifactorial process - First American Cancer Society Award Lecture on Cancer Epidemiology and Prevention. *Cancer Res* 52:6735-40.
- Correa P, Houghton J. 2007. Carcinogenesis of *Helicobacter pylori*. *Gastroenterology* 133:659-72.
- Correa P, Piazuelo MB. 2012. The gastric precancerous cascade. *J Dig Dis* 13:2-9.
- Crew KD, Neugut AI. 2006. Epidemiology of gastric cancer. *World J Gastroenterol* 12:354-62.
- Cristallini E, Ascani S, Bolis G. 1992. Association between histologic type of polyp and carcinoma in the stomach. *Gastrointest Endosc* 38:481-4.
- Cunningham D, Allum WH, Stenning SP, Thompson JN, Van de Velde CJ, Nicolson M, Scarffe JH, Lofts FJ, Falk SJ, Iveson TJ, Smith DB, Langley RE, Verma M, Weeden S, Chua YJ, MAGIC Trial Participants. 2006. Perioperative chemotherapy versus surgery alone for resectable gastroesophageal cancer. *N Engl J Med* 355:11-20.

- Cuschieri A, Fayers P, Fielding J, Craven J, Bancewicz J, Joypaul V, Cook P. 1996. Postoperative morbidity and mortality after D1 and D2 resections for gastric cancer: preliminary results of the MRC randomised controlled surgical trial. The Surgical Cooperative Group. *Lancet* 347:995-9.
- Cutts AJ, Soond SM, Powell S, Chantry A. 2011. Early phase TGF $\beta$  receptor signalling dynamics stabilised by the deubiquitinase UCH37 promotes cell migratory responses. *Int J Biochem Cell Biol* 43:604-12.
- Decock J, Hendrickx W, Vanleeuw U, Van Belle V, Van Huffel S, Christiaens MR, Ye S, Paridaens R. 2008. Plasma MMP1 and MMP8 expression in breast cancer: protective role of MMP8 against lymph node metastasis. *BMC Cancer* 8:77.
- Degiuli M, Sasako M, Ponti A, Vendrame A, Tomatis M, Mazza C, Borasi A, Capussotti L, Fronda G, Morino M; Italian Gastric Cancer Study Group. 2014. Randomized clinical trial comparing survival after D1 or D2 gastrectomy for gastric cancer. *Br J Surg* 101:23-31.
- de Vries AC, van Grieken NC, Looman CW, Casparie MK, de Vries E, Meijer GA, Kuipers EJ. 2008. Gastric cancer risk in patients with premalignant gastric lesions: a nationwide cohort study in the Netherlands. *Gastroenterology* 134:945-52.
- Dicken BJ, Bigam DL, Cass C, Mackey JR, Jov AA, Hamilton SM. 2005. Gastric Adenocarcinoma: Review and Considerations for Future Directions. *Ann Surg* 241:27-39.
- Dikken JL, Jansen EP, Cats A, Bakker B, Hartgrink HH, Kranenburg EM, Boot H, Putter H, Peeters KC, van de Velde CJ, Verheij M. 2010. Impact of the extent of surgery and postoperative chemoradiotherapy on recurrence patterns in gastric cancer. *J Clin Oncol* 28:2430-6.
- Dikken JL, van Sandick JW, Allum WH, Johansson J, Jensen LS, Putter H, Coupland VH, Wouters MW, Lemmens VE, van de Velde CJ, van der Geest LG, Larsson HJ, Cats A, Verheij M. 2013. Differences in outcomes of oesophageal and gastric cancer surgery across Europe. *Br J Surg* 100:83-94.
- Dikken JL, Verheij M, Cats A, Jansen EP, Hartgrink HH, van de Velde CJ. 2011. Extended lymph node dissection for gastric cancer from a European perspective. *Gastric Cancer* 14:396-8.
- Duell EJ, Travier N, Lujan-Barroso L, Clavel-Chapelon F, Boutron-Ruault MC, Morois S, Palli D, Krogh V, Panico S, Tumino R, Sacerdote C, Quirós JR, Sánchez-Cantalejo E, Navarro C, Gurrea AB, Dorronsoro M, Khaw KT, Allen NE, Kev TJ, Bueno-de-Mesquita HB, Ros MM, Numans ME, Peeters PH, Trichopoulou A, Naska A, Dilis V, Teucher B, Kaaks R, Boeing H, Schütze M, Regner S, Lindkvist B, Johansson I, Hallmans G, Overvad K, Egeberg R, Tjønneland A, Lund E, Weiderpass E, Braaten T, Romieu I, Ferrari P, Jenab M, Stenling R, Aune D, Norat T, Riboli E, González CA. 2011. Alcohol consumption and gastric cancer risk in the European Prospective Investigation into Cancer and Nutrition (EPIC) cohort. *Am J Clin Nutr* 94:1266-75.



## References

- Edge S, Byrd DR, Compton CC, Fritz AG, Greene FL, Trotti A. AJCC Cancer Staging Manual. Springer cop., New York, USA, 2010.
- Egeblad M, Werb Z. 2002. New functions for the matrix metalloproteinases in cancer progression. *Nat Rev Cancer* 2:161-74.
- Ejlertsen B, Jensen MB, Nielsen KV, Balslev E, Rasmussen BB, Willemoe GL, Hertel PB, Knoop AS, Mouridsen HT, Brünner N. 2010. HER2, TOP2A, and TIMP-1 and responsiveness to adjuvant anthracycline-containing chemotherapy in high-risk breast cancer patients. *J Clin Oncol* 28:984-90.
- Elsir T, Eriksson A, Orrego A, Lindström MS, Nistér M. 2010. Expression of PROX1 is a common feature of high-grade malignant astrocytic gliomas. *J Neuropathol Exp Neurol* 69:129-38.
- Elsir T, Smits A, Lindström MS, Nistér M. 2012. Transcription factor PROX1: its role in development and cancer. *Cancer Metastasis Rev* 31:793-805.
- The Eurogast Study Group. 1993. An international association between *Helicobacter pylori* infection and gastric cancer. *Lancet* 341:1359-62.
- Fang Y, Fu D, Tang W, Cai Y, Ma D, Wang H, Xue R, Liu T, Huang X, Dong L, Wu H, Shen X. 2013. Ubiquitin C-terminal Hydrolase 37, a novel predictor for hepatocellular carcinoma recurrence, promotes cell migration and invasion via interacting and deubiquitinating PRP19. *Biochim Biophys Acta* 1833:559-72.
- Fang Y, Shen X. 2017. Ubiquitin carboxyl-terminal hydrolases: involvement in cancer progression and clinical implications. *Cancer Metastasis Rev* 36:669-682.
- Ferlay J, Soerjomataram I, Dikshit R, Eser S, Mathers C, Rebelo M, Parkin DM, Forman D, Bray F. 2014. Cancer incidence and mortality worldwide: Sources, methods and major patterns in GLOBOCAN 2012. *Int J Cancer* 136:359-386.
- Finnish Cancer Registry, [www.syoparekisteri.fi](http://www.syoparekisteri.fi), Cancer Society of Finland, Helsinki.
- Finnish Ministry of Social Affairs and Health, [www.stm.fi](http://www.stm.fi), Ministry of Social Affairs and Health, Helsinki, Finland.
- Fleisher AS, Esteller M, Wang S, Tamura G, Suzuki H, Yin J, Zou TT, Abraham JM, Kong D, Smolinski KN, Shi YO, Rhvu MG, Powell SM, James SP, Wilson KT, Herman JG, Meltzer SJ. 1999. Hypermethylation of the hMLH1 gene promoter in human gastric cancers with microsatellite instability. *Cancer Res* 59:1090-5.
- Flores-Téllez TN, Lopez TV, Vásquez Garzón VR, Villa-Treviño S. 2015. Co-Expression of Ezrin-CLIC5-Podocalyxin Is Associated with Migration and Invasiveness in Hepatocellular Carcinoma. *PLoS One* 10:e0131605.

- Forman D, Newell DG, Fullerton F, Yarnell JW, Stacey AR, Wald N, Sitas F. 1991. Association between infection with *Helicobacter pylori* and risk of gastric cancer: evidence from a prospective investigation. *BMJ* 302:1302-5.
- Foskolou IP, Stellas D, Rozani I, Lavigne MD, Politis PK. 2013. Prox1 suppresses the proliferation of neuroblastoma cells via a dual action in p27-Kip1 and Cdc25A. *Oncogene* 32:947-60.
- Frederiksen C, Ovortrup C, Christensen IJ, Glimelius B, Berglund A, Jensen BV, Nielsen SE, Keldsen N, Nielsen HJ, Brünner N, Pfeiffer P. 2011. Plasma TIMP-1 levels and treatment outcome in patients treated with XELOX for metastatic colorectal cancer. *Ann Oncol* 22:369-75.
- Fujimoto S, Takahashi M, Mutou T, Kobayashi K, Toyosawa T. 1999. Successful intraperitoneal hyperthermic chemoperfusion for the prevention of postoperative peritoneal recurrence in patients with advanced gastric carcinoma. *Cancer* 85:529-34.
- Fujimura T, Yonemura Y, Muraoka K, Takamura H, Hirono Y, Sahara H, Ninomiya I, Matsumoto H, Tsugawa K, Nishimura G. 1994. Continuous hyperthermic peritoneal perfusion for the prevention of peritoneal recurrence of gastric cancer: randomized controlled study. *World J Surg* 18:150-5.
- GASTRIC (Global Advanced/Adjuvant Stomach Tumor Research International Collaboration) Group, Paoletti X, Oba K, Burzvkowski T, Michiels S, Ohashi Y, Pignon JP, Rougier P, Sakamoto J, Sargent D, Sasako M, Van Cutsem E, Buvse M. 2010. Benefit of adjuvant chemotherapy for resectable gastric cancer: a meta-analysis. *JAMA* 303:1729-37.
- Gauthé M, Richard-Molard M, Cacheux W, Michel P, Jouve JL, Mitry E, Alberini JL, Lièvre A; Fédération Francophone de Cancérologie Digestive (FFCD). 2015. Role of fluorine 18 fluorodeoxyglucose positron emission tomography/computed tomography in gastrointestinal cancers. *Dig Liver Dis* 47:443-54.
- Glehen O, Gillv FN, Arvieux C, Cotte E, Boutitie F, Mansvelt B, Bereder JM, Lorimier G, Ouenet F, Elias D; Association Francaise de Chirurgie. 2010. Peritoneal carcinomatosis from gastric cancer: a multi-institutional study of 159 patients treated by cytoreductive surgery combined with perioperative intraperitoneal chemotherapy. *Ann Surg Oncol* 17:2370-7.
- Glimelius B, Ekström K, Hoffman K, Graf W, Sjöden PO, Haglund U, Svensson C, Enander LK, Linné T, Sellström H, Heuman R. 1997. Randomized comparison between chemotherapy plus best supportive care with best supportive care in advanced gastric cancer. *Ann Oncol* 8:163-8.
- Goddard AF, Badreldin R, Pritchard DM, Walker MM, Warren B; British Society of Gastroenterology. 2010. The management of gastric polyps. *Gut* 59:1270-6.
- Gomez DE, Alonso DF, Yoshiji H, Thorgeirsson UP. 1997. Tissue inhibitors of metalloproteinases: structure, regulation and biological functions. *Eur J Cell Biol* 74:111-22.

- González CA, Pera G, Agudo A, Palli D, Krogh V, Vineis P, Tumino R, Panico S, Berglund G, Simán H, Nvrén O, Agren A, Martinez C, Dorronsoro M, Barricarte A, Tormo MJ, Quiros JR, Allen N, Bingham S, Dav N, Miller A, Nagel G, Boeing H, Overvad K, Tionneland A, Bueno-De-Mesquita HB, Boshuizen HC, Peeters P, Numans M, Clavel-Chapelon F, Helen I, Agapitos E, Lund E, Fahey M, Saracci R, Kaaks R, Riboli E. 2003. Smoking and the risk of gastric cancer in the European Prospective Investigation Into Cancer and Nutrition (EPIC). *Int J Cancer* 107:629-34.
- Gouzi JL, Huguier M, Fagniez PL, Launois B, Flamant Y, Lacaine F, Paquet JC, Hav JM. 1989. Total versus subtotal gastrectomy for adenocarcinoma of the gastric antrum. A French prospective controlled study. *Ann Surg* 209:162-6.
- Grunnet M, Mau-Sørensen M, Brünner N. 2013. Tissue inhibitor of metalloproteinase 1 (TIMP-1) as a biomarker in gastric cancer: a review. *Scandinavian Journal of Gastroenterology* 48:899-905.
- Guilford P, Hopkins J, Harraway J, McLeod M, McLeod N, Harawira P, Taite H, Scoular R, Miller A, Reeve AE. 1998. E-cadherin germline mutations in familial gastric cancer. *Nature* 392:402-5.
- Gutiérrez-Fernández A, Fuego A, Folgueras AR, Garabaya C, Pennington CJ, Pilgrim S, Edwards DR, Holliday DL, Jones JL, Span PN, Sweep FC, Puente XS, López-Otín C. 2008. Matrix metalloproteinase-8 functions as a metastasis suppressor through modulation of tumor cell adhesion and invasion. *Cancer Res* 68:2755-63.
- Gylling A, Abdel-Rahman WM, Juhola M, Nuorva K, Hautala E, Järvinen HJ, Mecklin JP, Aarnio M, Peltomäki P. 2007. Is gastric cancer part of the tumour spectrum of hereditary non-polyposis colorectal cancer? A molecular genetic study. *Gut* 56:926-33.
- Halvorsen RA Jr, Yee J, McCormick VD. 1996. Diagnosis and staging of gastric cancer. *Semin Oncol* 23:325-35.
- Hamilton SR, Aaltonen LA. World Health Organization Classification of Tumours. Pathology and Genetics of Tumours of the Digestive System. IARC Press, Lyon, France, 2000.
- Hanahan D, Weinberg RA. 2000. The hallmarks of cancer. *Cell* 100:57-70.
- Hanahan D, Weinberg RA. 2011. Hallmarks of cancer: the next generation. *Cell* 144:646-74.
- Hartgrink HH, Jansen EP, van Grieken NC, van de Velde CJ. 2009. Gastric cancer. *Lancet* 374:477-90.
- Hartgrink HH, van de Velde CJ, Putter H, Bonenkamp JJ, Klein Kranenbarg E, Songun I, Welvaart K, van Krieken JH, Meijer S, Plukker JT, van Elk PJ, Obertop H, Gouma DJ, van Lanschot JJ, Taat CW, de Graaf PW, von Meyenfeldt

- MF, Tilanus H, Sasako M. 2004. Extended lymph node dissection for gastric cancer: who may benefit? Final results of the randomized Dutch gastric cancer group trial. *J Clin Oncol* 22:2069-77.
- Hayakawa T, Yamashita K, Tanzawa K, Uchijima E, Iwata K. 1992. Growth-promoting activity of tissue inhibitor of metalloproteinases-1 (TIMP-1) for a wide range of cells. A possible new growth factor in serum. *FEBS Lett* 298:29-32.
- Hebv M, Elebro J, Nodin B, Jirström K, Eberhard J. 2015. Prognostic and predictive significance of podocalyxin-like protein expression in pancreatic and periampullary adenocarcinoma. *BMC Clin Pathol* 15:10.
- Helicobacter and Cancer Collaborative Group. 2001. Gastric cancer and *Helicobacter pylori*: a combined analysis of 12 case control studies nested within prospective cohorts. *Gut* 49:347-53.
- Henson DE, Dittus C, Younes M, Nguyen H, Albores-Saavedra J. 2004. Differential trends in the intestinal and diffuse types of gastric carcinoma in the United States, 1973-2000: increase in the signet ring cell type. *Arch Pathol Lab Med* 128:765-70.
- Horvat R, Hovorka A, Dekan G, Poczewski H, Kerjaschki D. 1986. Endothelial cell membranes contain podocalyxin--the major sialoprotein of visceral glomerular epithelial cells. *J Cell Biol* 102:484-91.
- Huang Z, Huang Y, He H, Ni J. 2015. Podocalyxin promotes cisplatin chemoresistance in osteosarcoma cells through phosphatidylinositol 3-kinase signaling. *Mol Med Rep* 12:3916-22.
- Huang ZB, Zhou X, Xu J, Du YP, Zhu W, Wang J, Shu YQ, Liu P. 2014. Prognostic value of preoperative serum tumor markers in gastric cancer. *World J Clin Oncol* 5:170-6.
- Japanese Gastric Cancer Association. 2011. Japanese gastric cancer treatment guidelines 2010 (ver. 3). *Gastric Cancer* 14:113-23.
- Jensen LS, Nielsen H, Mortensen PB, Pilegaard HK, Johnsen SP. 2010. Enforcing centralization for gastric cancer in Denmark. *Eur J Surg Oncol* 36:S50-4.
- Jernman J, Kallio P, Hagström J, Välimäki MJ, Haapasalo H, Alitalo K, Arola J, Haglund C. 2015. PROX1 is involved in progression of rectal neuroendocrine tumors, NETs. *Virchows Arch* 467:279-84.
- Jiang Y, Goldberg ID, Shi YE. 2002. Complex roles of tissue inhibitors of metalloproteinases in cancer. *Oncogene* 21:2245-52.
- Jiang Y, Wang M, Celiker MY, Liu YE, Sang OX, Goldberg ID, Shi YE. 2001. Stimulation of mammary tumorigenesis by systemic tissue inhibitor of matrix metalloproteinase 4 gene delivery. *Cancer Res* 61:2365-70.

## References

- Jiao L, Ouyang S, Shaw N, Song G, Feng Y, Niu F, Oiu W, Zhu H, Hung LW, Zuo X, Eleonora Shtvkova V, Zhu P, Dong YH, Xu R, Liu ZJ. 2014. Mechanism of the Rpn13-induced activation of Uch37. *Protein Cell* 5:616-30.
- Joo YE, Seo KS, Kim HS, Rew JS, Park CS, Kim SJ. 2000. Expression of tissue inhibitors of metalloproteinases (TIMPs) in gastric cancer. *Dig Dis Sci* 45:114-21.
- Kallioniemi OP, Wagner U, Kononen J, Sauter G. 2001. Tissue microarray technology for high-throughput molecular profiling of cancer. *Hum Mol Genet* 10:657-62.
- Kaneko S, Yoshimura T. 2001. Time trend analysis of gastric cancer incidence in Japan by histological types, 1975-1989. *Br J Cancer* 84:400-5.
- Kaprio T, Fermér C, Hagström J, Mustonen H, Böckelman C, Nilsson O, Haglund C. 2014. Podocalyxin is a marker of poor prognosis in colorectal cancer. *BMC Cancer* 14:493.
- Kaprio T, Hagström J, Fermér C, Mustonen H, Böckelman C, Nilsson O, Haglund C. 2014. A comparative study of two PODXL antibodies in 840 colorectal cancer patients. *BMC Cancer* 14:494.
- Kaurah P, MacMillan A, Boyd N, Senz J, De Luca A, Chun N, Suriano G, Zaor S, Van Manen L, Gilpin C, Nikkel S, Connolly-Wilson M, Weissman S, Rubinstein WS, Sebold C, Greenstein R, Stroop J, Yim D, Panzini B, McKinnon W, Greenblatt M, Wirtzfeld D, Fontaine D, Coit D, Yoon S, Chung D, Lauwers G, Pizzuti A, Vaccaro C, Redal MA, Oliveira C, Tischkowitz M, Olschwang S, Gallinger S, Lynch H, Green J, Ford J, Pharoah P, Fernandez B, Huntsman D. 2007. Founder and recurrent CDH1 mutations in families with hereditary diffuse gastric cancer. *JAMA* 297:2360-72.
- Kawanaka Y, Kitajima K, Fukushima K, Mouri M, Doi H, Oshima T, Niwa H, Kaibe N, Sasako M, Tomita T, Miwa H, Hirota S. 2016. Added value of pretreatment (18)F-FDG PET/CT for staging of advanced gastric cancer: Comparison with contrast-enhanced MDCT. *Eur J Radiol* 85:989-95.
- Keller G, Rudelius M, Vogelsang H, Grimm V, Wilhelm MG, Mueller J, Siewert JR, Höfler H. 1998. Microsatellite instability and loss of heterozygosity in gastric carcinoma in comparison to family history. *Am J Pathol* 152:1281-9.
- Kemik O, Kemik AS, Sümer A, Dulger AC, Adas M, Begenik H, Hasirci I, Yilmaz O, Purisa S, Kisli E, Tuzun S, Kotan C. 2011. Levels of matrix metalloproteinase-1 and tissue inhibitors of metalloproteinase-1 in gastric cancer. *World J Gastroenterol* 17:2109-12.
- Kerjaschki D, Sharkey DJ, Farquhar MG. 1984. Identification and characterization of podocalyxin--the major sialoprotein of the renal glomerular epithelial cell. *J Cell Biol* 98:1591-6.

- Kerosuo L, Juvonen E, Alitalo R, Gylling M, Kerjaschki D, Miettinen A. 2004. Podocalyxin in human haematopoietic cells. *Br J Haematol* 124:809-18.
- Kessenbrock K, Plaks V, Werb Z. 2010. Matrix metalloproteinases: regulators of the tumor microenvironment. *Cell* 141:52-67.
- Kikuchi M, Ogishima S, Miyamoto T, Miyashita A, Kuwano R, Nakaya J, Tanaka H. 2013. Identification of unstable network modules reveals disease modules associated with the progression of Alzheimer's disease. *PLoS One* 8:e76162.
- Kim S, Lim DH, Lee J, Kang WK, MacDonald JS, Park CH, Park SH, Lee SH, Kim K, Park JO, Kim WS, Jung CW, Park YS, Im YH, Sohn TS, Noh JH, Heo JS, Kim YI, Park CK, Park K. 2005. An observational study suggesting clinical benefit for adjuvant postoperative chemoradiation in a population of over 500 cases after gastric resection with D2 nodal dissection for adenocarcinoma of the stomach. *Int J Radiat Oncol Biol Phys* 63:1279-85.
- Kim HS, Shin S, Beom S, Jung M, Choi Y, Son T, Kim H, Cheong J, Hyung W, Noh S, Park J, Shin S, Lee S, Lee Y, Koom W, Lim J, Chung H, Rha S. 2016. Comprehensive expression profiles of gastric cancer molecular subtypes by immunohistochemistry: implications for individualized therapy. *Oncotarget* 7:44608–20.
- Kitagawa K, Kotake Y, Kitagawa M. 2009. Ubiquitin-mediated control of oncogene and tumor suppressor gene products. *Cancer Sci* 100:1374-81.
- Kodera Y, Yamamura Y, Torii A, Uesaka K, Hirai T, Yasui K, Morimoto T, Kato T, Kito T. 1996. The prognostic value of preoperative serum levels of CEA and CA19-9 in patients with gastric cancer. *Am J Gastroenterol* 91:49-53.
- Kononen J, Bubendorf L, Kallioniemi A, Bärklund M, Schraml P, Leighton S, Torhorst J, Mihatsch MJ, Sauter G, Kallioniemi OP. 1998. Tissue microarrays for high-throughput molecular profiling of tumor specimens. *Nat Med* 4:844-7.
- Korpi JT, Kervinen V, Mäklin H, Väänänen A, Lahtinen M, Läärä E, Ristimäki A, Thomas G, Ylipalosaari M, Åström P, Lopez-Otin C, Sorsa T, Kantola S, Pirlä E, Salo T. 2008. Collagenase-2 (matrix metalloproteinase-8) plays a protective role in tongue cancer. *Br J Cancer* 98:766-75.
- Krejs GJ. 2010. Gastric cancer: epidemiology and risk factors. *Dig Dis* 28:600-3.
- Kwee RM, Kwee TC. 2007. Imaging in local staging of gastric cancer: a systematic review. *J Clin Oncol* 25:2107-16.
- Kwee RM, Kwee TC. 2009. Imaging in assessing lymph node status in gastric cancer. *Gastric Cancer* 12:6-22.
- Ladeiras-Lopes R, Pereira AK, Nogueira A, Pinheiro-Torres T, Pinto I, Santos-Pereira R, Lunet N. 2008. Smoking and gastric cancer: systematic review and meta-analysis of cohort studies. *Cancer Causes Control* 19:689-701.

## References

- Laerm A, Helmbold P, Goldberg M, Dammann R, Holzhausen HJ, Ballhausen WG. 2007. Prospero-related homeobox 1 (PROX1) is frequently inactivated by genomic deletions and epigenetic silencing in carcinomas of the biliary system. *J Hepatol* 46:89-97.
- Lai IR, Lee WJ, Huang MT, Lin HH. 2002. Comparison of serum CA72-4, CEA, TPA, CA19-9 and CA125 levels in gastric cancer patients and correlation with recurrence. *Hepatogastroenterology* 49:1157-60.
- Larsson A, Fridberg M, Gaber A, Nodin B, Levéen P, Jönsson G, Uhlén M, Birgisson H, Jirstrom K. 2012. Validation of podocalyxin-like protein as a biomarker of poor prognosis in colorectal cancer. *BMC Cancer* 12:282.
- Larsson A, Johansson ME, Wangefjord S, Gaber A, Nodin B, Kucharzewska P, Welinder C, Belting M, Eberhard J, Johnsson A, Uhlén M, Jirstrom K. 2011. Overexpression of podocalyxin-like protein is an independent factor of poor prognosis in colorectal cancer. *Br J Cancer* 105:666-72.
- Lauhio A, Färkkilä E, Pietiläinen K, Åström P, Winkelmann A, Tervahartiala T, Pirilä E, Rissanen A, Kaprio J, Sorsa T, Salo T. 2016. Association of MMP-8 with obesity, smoking and insulin resistance. *Eur J Clin Invest* 46:757-65.
- Laurén P. 1965. The Two Histological Main Types of Gastric Carcinoma: Diffuse and So-called Intestinal-type Carcinoma. An Attempt at a Histo-Clinical Classification. *Acta Pathol Microbiol Scand* 64:31-49.
- Leake PA, Cardoso R, Seevaratnam R, Lourenco L, Helver L, Mahar A, Law C, Coburn NG. 2012. A systematic review of the accuracy and indications for diagnostic laparoscopy prior to curative-intent resection of gastric cancer. *Gastric Cancer* 15:S38-47.
- Lempinen M, Lyytinen I, Nordin A, Tervahartiala T, Mäkisalo H, Sorsa T, Isoniemi H. 2013. Prognostic value of serum MMP-8, -9 and TIMP-1 in patients with hepatocellular carcinoma. *Ann Med* 45:482-7.
- Lengauer C, Kinzler KW, Vogelstein B. 1998. Genetic instabilities in human cancers. *Nature* 396:643-9.
- Lièvre A, Bachet JB, Boige V, Cayre A, Le Corre D, Buc E, Ychou M, Bouché O, Landi B, Louvet C, André T, Bibeau F, Diebold MD, Rougier P, Ducreux M, Tomasic G, Emile JF, Penault-Llorca F, Laurent-Puig P. 2008. KRAS mutations as an independent prognostic factor in patients with advanced colorectal cancer treated with cetuximab. *J Clin Oncol* 26:374-9.
- Lin CW, Sun MS, Wu HC. 2014. Podocalyxin-like 1 is associated with tumor aggressiveness and metastatic gene expression in human oral squamous cell carcinoma. *Int J Oncol* 45:710-8.
- Liu XW, Taube ME, Jung KK, Dong Z, Lee YJ, Roshv S, Sloane BF, Fridman R, Kim HR. 2005. Tissue inhibitor of metalloproteinase-1 protects human breast

- epithelial cells from extrinsic cell death: a potential oncogenic activity of tissue inhibitor of metalloproteinase-1. *Cancer Res* 65:898-906.
- Liu Y, Zhang JB, Qin Y, Wang W, Wei L, Teng Y, Guo L, Zhang B, Lin Z, Liu J, Ren ZG, Ye OH, Xie Y. 2013. PROX1 promotes hepatocellular carcinoma metastasis by way of up-regulating hypoxia-inducible factor 1 $\alpha$  expression and protein stability. *Hepatology* 58:692-705.
- López-Otín C, Palavalli LH, Samuels Y. 2009. Protective roles of matrix metalloproteinases: from mouse models to human cancer. *Cell Cycle* 8:3657-62.
- Lv T, Liu Y, Zhang J, Xu L, Zhu Y, Yin H, An H, Lin Z, Xie Y, Chen L. 2014. Impact of an altered PROX1 expression on clinicopathology, prognosis and progression in renal cell carcinoma. *PLoS One* 9:e95996.
- Lynch HT, Grady W, Suriano G, Huntsman D. 2005. Gastric cancer: new genetic developments. *J Surg Oncol* 90:114-33.
- Macdonald JS, Smalley SR, Benedetti J, Hundahl SA, Estes NC, Stemmermann GN, Haller DG, Aiani JA, Gunderson LL, Jessup JM, Martenson JA. 2001. Chemoradiotherapy after surgery compared with surgery alone for adenocarcinoma of the stomach or gastroesophageal junction. *N Engl J Med* 345:725-30.
- Machairas N, Charalampoudis P, Molmenti EP, Kykalos S, Tsaparas P, Stamopoulos P, Sotiropoulos GC. 2017. The value of staging laparoscopy in gastric cancer. *Ann Gastroenterol* 30:287-294.
- Malibari N, Hickeson M, Lisbona R. 2015. PET/Computed Tomography in the Diagnosis and Staging of Gastric Cancers. *PET Clin* 10:311-26.
- Mani A, Gelmann EP. 2005. The ubiquitin-proteasome pathway and its role in cancer. *J Clin Oncol* 23:4776-89.
- Markar SR, Mackenzie H, Mikhail S, Mughal M, Preston SR, Mavnard ND, Faiz O, Hanna GB. 2017. Surgical resection of hepatic metastases from gastric cancer: outcomes from national series in England. *Gastric Cancer* 20:379-386.
- Marshall BJ, Warren JR. 1984. Unidentified curved bacilli in the stomach of patients with gastritis and peptic ulceration. *Lancet* 323:1311-5.
- Matilainen O, Arpalahti L, Rantanen V, Hautaniemi S, Holmberg CI. 2013. Insulin/IGF-1 signaling regulates proteasome activity through the deubiquitinating enzyme UBH-4. *Cell Rep* 3:1980-95.
- Mimori K, Mori M, Shiraishi T, Fujie T, Baba K, Haraguchi M, Abe R, Ueo H, Akiyoshi T. 1997. Clinical significance of tissue inhibitor of metalloproteinase expression in gastric carcinoma. *Br J Cancer* 76:531-6.



## References

- Motohara T, Semelka RC. 2002. MRI in staging of gastric cancer. *Abdom Imaging* 27:376-83.
- Mroczo B, Groblewska M, Łukaszewicz-Zajac M, Bandurski R, Kedra B, Szmitkowski M. 2009. Pre-treatment serum and plasma levels of matrix metalloproteinase 9 (MMP-9) and tissue inhibitor of matrix metalloproteinases 1 (TIMP-1) in gastric cancer patients. *Clin Chem Lab Med* 47:1133-9.
- Murphy G, Pfeiffer R, Camargo MC, Rabkin CS. 2009. Meta-analysis shows that prevalence of Epstein-Barr virus-positive gastric cancer differs based on sex and anatomic location. *Gastroenterology* 137:824-33.
- Nagai H, Li Y, Hatano S, Toshihito O, Yuge M, Ito E, Utsumi M, Saito H, Kinoshita T. 2003. Mutations and aberrant DNA methylation of the PROX1 gene in hematologic malignancies. *Genes Chromosomes Cancer* 38:13-21.
- Nagase H, Woessner JF Jr. 1999. Matrix metalloproteinases. *J Biol Chem* 274:21491-4.
- Nakajima T. 2002. Gastric cancer treatment guidelines in Japan. *Gastric Cancer* 5:1-5.
- Nakamura T, Yao T, Niho Y, Tsuneyoshi M. 1999. A clinicopathological study in young patients with gastric carcinoma. *J Surg Oncol* 71: 214-219.
- Nan L, Jacko AM, Tan J, Wang D, Zhao J, Kass DJ, Ma H, Zhao Y. 2016. Ubiquitin carboxyl-terminal hydrolase-L5 promotes TGF $\beta$ -1 signaling by de-ubiquitinating and stabilizing Smad2/Smad3 in pulmonary fibrosis. *Sci Rep* 6:33116.
- Nielsen HJ, Br��nner N, Jorgensen LN, Olsen J, Rahr HB, Thygesen K, Hoyer U, Laurberg S, Stieber P, Blankenstein MA, Davis G, Dowell BL, Christensen IJ; Danish Endoscopy Study Group on Colorectal Cancer Detection; Danish Colorectal Cancer Cooperative Group. 2011. Plasma TIMP-1 and CEA in detection of primary colorectal cancer: a prospective, population based study of 4509 high-risk individuals. *Scand J Gastroenterol* 46:60-9.
- Noh SH, Park SR, Yang HK, Chung HC, Chung IJ, Kim SW, Kim HH, Choi JH, Kim HK, Yu W, Lee JI, Shin DB, Ji J, Chen JS, Lim Y, Ha S, Bang YJ; CLASSIC trial investigators. 2014. Adjuvant capecitabine plus oxaliplatin for gastric cancer after D2 gastrectomy (CLASSIC): 5-year follow-up of an open-label, randomised phase 3 trial. *Lancet Oncol* 15:1389-96.
- Okines AF, Cunningham D. 2012. Trastuzumab: a novel standard option for patients with HER-2-positive advanced gastric or gastro-oesophageal junction cancer. *Therap Adv Gastroenterol* 5:301-18.
- Oliveira C, Senz J, Kaurah P, Pinheiro H, Sanges R, Haegert A, Corso G, Schouten J, Fitzgerald R, Vogelsang H, Keller G, Dwerryhouse S, Grimmer D, Chin SF, Yang HK, Jackson CE, Seruca R, Roviello F, Stupka E, Caldas C, Huntsman D. 2009. Germline CDH1 deletions in hereditary diffuse gastric cancer families. *Hum Mol Genet* 18:1545-55.

- Oliveira C, Suriano G, Ferreira P, Canedo P, Kaurah P, Mateus R, Ferreira A, Ferreira AC, Oliveira MJ, Figueiredo C, Carneiro F, Keller G, Huntsman D, Machado JC, Seruca R. 2004. Genetic screening for familial gastric cancer. *Hered Cancer Clin Pract* 2:51-64.
- Oliver G, Sosa-Pineda B, Geisendorf S, Spana EP, Doe CO, Gruss P. 1993. Prox 1, a prospero-related homeobox gene expressed during mouse development. *Mech Dev* 44:3-16.
- Park B, Shin A, Park SK, Ko KP, Ma SH, Lee EH, Gwack J, Jung EJ, Cho LY, Yang JJ, Yoo KY. 2011. Ecological study for refrigerator use, salt, vegetable, and fruit intakes, and gastric cancer. *Cancer Causes Control* 22: 1497-1502.
- Park C, Park J, Kim H, Rha S, Hwang W, Cheong J, Noh S, Lee S, Lee Y, Huh Y. 2016. Receptor tyrosine kinase amplified gastric cancer: Clinicopathologic characteristics and proposed screening algorithm. *Oncotarget* 7:72099-112.
- Park KJ, Cho SB, Park YL, Kim N, Park SY, Myung DS, Lee WS, Kwon SS, Joo YE. 2017. Prospero homeobox 1 mediates the progression of gastric cancer by inducing tumor cell proliferation and lymphangiogenesis. *Gastric Cancer* 20:104-115.
- Park SH, Sohn TS, Lee J, Lim DH, Hong ME, Kim KM, Sohn I, Jung SH, Choi MG, Lee JH, Bae JM, Kim S, Kim ST, Park JO, Park YS, Lim HY, Kang WK. 2015. Phase III Trial to Compare Adjuvant Chemotherapy With Capecitabine and Cisplatin Versus Concurrent Chemoradiotherapy in Gastric Cancer: Final Report of the Adjuvant Chemoradiotherapy in Stomach Tumors Trial, Including Survival and Subset Analyses. *J Clin Oncol* 33:3130-6.
- Parkin DM. 2006. The global health burden of infection-associated cancers in the year 2002. *Int J Cancer* 118:3030-44.
- Parsonnet J, Friedman GD, Vandersteen DP, Chang Y, Vogelstein JH, Orentreich N, Sibley RK. 1991. *Helicobacter pylori* infection and the risk of gastric carcinoma. *N Engl J Med* 325:1127-31.
- Petrova TV, Nivkänen A, Norrmén C, Ivanov KI, Andersson LC, Haglund C, Puolakkainen P, Wempe F, von Melchner H, Gradwohl G, Vanharanta S, Aaltonen LA, Saharinen J, Gentile M, Clarke A, Taipale J, Oliver G, Alitalo K. 2008. Transcription factor PROX1 induces colon cancer progression by promoting the transition from benign to highly dysplastic phenotype. *Cancer Cell* 13:407-19.
- Pimentel-Nunes P, Dinis-Ribeiro M, Ponchon T, Repici A, Vieth M, De Ceglie A, Amato A, Berr F, Bhandari P, Bialek A, Conio M, Haringsma J, Langner C, Meisner S, Messmann H, Morino M, Neuhaus H, Piessevaux H, Rügge M, Saunders BP, Robaszkiewicz M, Seewald S, Kashin S, Dumonceau JM, Hassan C, Deprez PH. 2015. Endoscopic submucosal dissection: European Society of Gastrointestinal Endoscopy (ESGE) Guideline. *Endoscopy* 47:829-54.

## References

- Pontén F, Jirström K, Uhlen M. 2008. The Human Protein Atlas--a tool for pathology. *J Pathol* 216:387-93.
- Pradhan-Palikhe P, Vikatmaa P, Lajunen T, Palikhe A, Lepäntalo M, Tervahartiala T, Salo T, Saikku P, Leinonen M, Pussinen PJ, Sorsa T. 2010. Elevated MMP-8 and decreased myeloperoxidase concentrations associate significantly with the risk for peripheral atherosclerosis disease and abdominal aortic aneurysm. *Scand J Immunol* 72:150-7.
- Quan Y, Huang A, Ye M, Xu M, Zhuang B, Zhang P, Yu B, Min Z. 2016. Comparison of laparoscopic versus open gastrectomy for advanced gastric cancer: an updated meta-analysis. *Gastric Cancer* 19:939-50.
- Ramón JM, Serra L, Cerdó C, Oromí J. 1993. Dietary factors and gastric cancer risk. A case-control study in Spain. *Cancer* 71:1731-5.
- Rautelin HI, Oksanen AM, Veijola LI, Sipponen PI, Tervahartiala TI, Sorsa TA, Lauhio A. 2009. Enhanced systemic matrix metalloproteinase response in *Helicobacter pylori* gastritis. *Ann Med* 41:208-15.
- Richards FM, McKee SA, Rajpar MH, Cole TR, Evans DG, Jankowski JA, McKeown C, Sanders DS, Maher ER. 1999. Germline E-cadherin gene (CDH1) mutations predispose to familial gastric cancer and colorectal cancer. *Hum Mol Genet* 8:607-10.
- Rosa F, Marrelli D, Morgagni P, Cipollari C, Vittimberga G, Framarini M, Cozzaglio L, Pedrazzani C, Berardi S, Baiocchi GL, Roviello F, Portolani N, de Manzoni G, Costamagna G, Doglietto GB, Pacelli F. 2016. Krukenberg Tumors of Gastric Origin: The Rationale of Surgical Resection and Perioperative Treatments in a Multicenter Western Experience. *World J Surg* 40:921-8.
- Ross JS, Gray GS. 2003. Targeted therapy for cancer: the HER-2/neu and Herceptin story. *Clin Leadersh Manag Rev* 17:333-40.
- Saiki Y, Ohtani H, Naito Y, Miyazawa M, Nagura H. 1996. Immunophenotypic characterization of Epstein-Barr virus-associated gastric carcinoma: massive infiltration by proliferating CD8+ T-lymphocytes. *Lab Invest* 75:67-76.
- Sakuramoto S, Sasako M, Yamaguchi T, Kinoshita T, Fujii M, Nashimoto A, Furukawa H, Nakajima T, Ohashi Y, Imamura H, Higashino M, Yamamura Y, Kurita A, Arai K; ACTS-GC Group. 2007. Adjuvant chemotherapy for gastric cancer with S-1, an oral fluoropyrimidine. *N Engl J Med* 357:1810-20.
- Salaspuro M. 2011. Acetaldehyde and gastric cancer. *J Dig Dis* 12:51-9.
- Salvon-Harman JC, Cadv B, Nikulasson S, Khettrv U, Stone MD, Lavin P. 1994. Shifting proportions of gastric adenocarcinomas. *Arch Surg* 129:381-8.
- Santoro E. 2005. The history of gastric cancer: legends and chronicles. *Gastric Cancer* 8:71-74.

- Sarbia M, Becker KF, Höfler H. 2004. Pathology of upper gastrointestinal malignancies. *Semin Oncol* 31:465-75.
- Sasako M, Sakuramoto S, Katai H, Kinoshita T, Furukawa H, Yamaguchi T, Nashimoto A, Fujii M, Nakaiima T, Ohashi Y. 2011. Five-year outcomes of a randomized phase III trial comparing adjuvant chemotherapy with S-1 versus surgery alone in stage II or III gastric cancer. *J Clin Oncol* 29:4387-93.
- Sasako M, Sano T, Yamamoto S, Kurokawa Y, Nashimoto A, Kurita A, Hiratsuka M, Tsujinaka T, Kinoshita T, Arai K, Yamamura Y, Okajima K; Japan Clinical Oncology Group. 2008. D2 lymphadenectomy alone or with para-aortic nodal dissection for gastric cancer. *N Engl J Med* 359:453-62.
- Saukkonen K, Hagström J, Mustonen H, Juuti A, Nordling S, Fermér C, Nilsson O, Seppänen H, Haglund C. 2015. Podocalyxin Is a Marker of Poor Prognosis in Pancreatic Ductal Adenocarcinoma. *PLoS One* 10:e0129012.
- Saukkonen K, Hagström J, Mustonen H, Juuti A, Nordling S, Kallio P, Alitalo K, Seppänen H, Haglund C. 2016. PROX1 and  $\beta$ -catenin are prognostic markers in pancreatic ductal adenocarcinoma. *BMC Cancer* 16:472.
- Schmidt M, Finley D. 2014. Regulation of proteasome activity in health and disease. *Biochim Biophys Acta* 1843:13-25.
- Schneider M, Büchler P, Giese N, Giese T, Wilting J, Büchler MW, Friess H. 2006. Role of lymphangiogenesis and lymphangiogenic factors during pancreatic cancer progression and lymphatic spread. *Int J Oncol* 28:883-90.
- Schoppperle WM, Lee JM, Dewolf WC. 2010. The human cancer and stem cell marker podocalyxin interacts with the glucose-3-transporter in malignant pluripotent stem cells. *Biochem Biophys Res Commun* 398:372-6.
- Schrohl AS, Holten-Andersen MN, Peters HA, Look MP, Meijer-van Gelder ME, Klijn JG, Brünner N, Foekens JA. 2004. Tumor tissue levels of tissue inhibitor of metalloproteinase-1 as a prognostic marker in primary breast cancer. *Clin Cancer Res* 10:2289-98.
- Schrohl AS, Mueller V, Christensen IJ, Pantel K, Thomssen C, Bruenner N. 2008. A comparative study of tissue inhibitor of metalloproteinases-1 levels in plasma and tumour tissue from patients with primary breast cancer and in plasma from patients with metastatic breast cancer. *Tumour Biol* 29:181-7.
- Secretan B, Straif K, Baan R, Grosse Y, El Ghissassi F, Bouvard V, Benbrahim-Tallaa L, Guha N, Freeman C, Galichet L, Coglianò V; WHO International Agency for Research on Cancer Monograph Working Group. 2009. A review of human carcinogens--Part E: tobacco, areca nut, alcohol, coal smoke, and salted fish. *Lancet Oncol* 10:1033-4.

## References

- Selvaraju K, Mazurkiewicz M, Wang X, Gullbo J, Linder S, D'Arcy P. 2015. Inhibition of proteasome deubiquitinase activity: a strategy to overcome resistance to conventional proteasome inhibitors? *Drug Resist Updat* 21-22:20-9.
- Setia N, Agoston A, Han H, Mullen J, Duda D, Clark J, Deshpande V, Mino Kenudson M, Srivastava A, Lennerz J, Hong T, Kwak E, Lauwers G. 2016. A protein and mRNA expression-based classification of gastric cancer. *Mod Pathol* 29:772-84.
- Shaib YH, Rugge M, Graham DY, Genta RM. 2013. Management of gastric polyps: an endoscopy-based approach. *Clin Gastroenterol Hepatol* 11:1374-84.
- Shehzad K, Mohiuddin K, Nizami S, Sharma H, Khan IM, Memon B, Memon MA. 2007. Current status of minimal access surgery for gastric cancer. *Surg Oncol* 16:85-98.
- Shelat VG, Thong JF, Seah M, Lim KH. 2012. Role of staging laparoscopy in gastric malignancies - our institutional experience. *World J Gastrointest Surg* 4:214-9.
- Shimada H, Noie T, Ohashi M, Oba K, Takahashi Y. 2014. Clinical significance of serum tumor markers for gastric cancer: a systematic review of literature by the Task Force of the Japanese Gastric Cancer Association. *Gastric Cancer* 17:26-33.
- Shimoda M, Takahashi M, Yoshimoto T, Kono T, Ikai I, Kubo H. 2006. A homeobox protein, *prox1*, is involved in the differentiation, proliferation, and prognosis in hepatocellular carcinoma. *Clin Cancer Res* 12:6005-11.
- Shinmura K, Goto M, Tao H, Shimizu S, Otsuki Y, Kobayashi H, Ushida S, Suzuki K, Tsuneyoshi T, Sugimura H. 2005. A novel STK11 germline mutation in two siblings with Peutz-Jeghers syndrome complicated by primary gastric cancer. *Clin Genet* 67:81-6.
- Shiono S, Sato T, Horio H, Chida M, Matsuguma H, Ozeki Y, Nakajima J, Okumura S; Metastatic Lung Tumor Study Group of Japan. 2013. Outcomes and prognostic factors of survival after pulmonary resection for metastatic gastric cancer. *Eur J Cardiothorac Surg* 43:e13-6.
- Skog M, Bono P, Lundin M, Lundin J, Louhimo J, Linder N, Petrova TV, Andersson LC, Joensuu H, Alitalo K, Haglund CH. 2011. Expression and prognostic value of transcription factor *PROX1* in colorectal cancer. *Br J Cancer* 105:1346-51.
- Smalley SR, Benedetti JK, Haller DG, Hundahl SA, Estes NC, Ajani JA, Gunderson LL, Goldman B, Martenson JA, Jessup JM, Stemmermann GN, Blanke CD, Macdonald JS. 2012. Updated analysis of SWOG-directed intergroup study 0116: a phase III trial of adjuvant radiochemotherapy versus observation after curative gastric cancer resection. *J Clin Oncol* 30:2327-33.
- Smith BR, Stabile BE. 2007. Gastric adenocarcinoma: reduction of perioperative mortality by avoidance of nontherapeutic laparotomy. *J Gastrointest Surg* 11:127-32.

- Smyth EC, Verheij M, Allum W, Cunningham D, Cervantes A, Arnold D: ESMO Guidelines Committee. 2016. Gastric cancer: ESMO Clinical Practice Guidelines for diagnosis, treatment and follow-up. *Ann Oncol* 27:v38-v49.
- Snyder KA, Hughes MR, Hedberg B, Brandon J, Hernaez DC, Bergqvist P, Cruz F, Po K, Graves ML, Turvey ME, Nielsen JS, Wilkins JA, McColl SR, Babcook JS, Roskelley CD, McNagny KM. 2015. Podocalyxin enhances breast tumor growth and metastasis and is a target for monoclonal antibody therapy. *Breast Cancer Res* 17:46.
- Sobin LH, Gospodarowicz MK, Wittekind C (eds). 2009. *TNM Classification Of Malignant Tumours*, 7<sup>th</sup> Edition. John Wiley & Sons, Chichester, West Sussex, UK.
- Sohn KM, Lee JM, Lee SY, Ahn BY, Park SM, Kim KM. 2000. Comparing MR imaging and CT in the staging of gastric carcinoma. *AJR Am J Roentgenol* 174:1551-7.
- Somasiri A, Nielsen JS, Makretsov N, McCoy ML, Prentice L, Gilks CB, Chia SK, Gelmon KA, Kershaw DB, Huntsman DG, McNagny KM, Roskelley CD. 2004. Overexpression of the anti-adhesin podocalyxin is an independent predictor of breast cancer progression. *Cancer Res* 64:5068-73.
- Songun I, Putter H, Kranenbarg EM, Sasako M, van de Velde CJ. 2010. Surgical treatment of gastric cancer: 15-year follow-up results of the randomised nationwide Dutch D1D2 trial. *Lancet Oncol* 11:439-49.
- Soria-Valles C, Gutiérrez-Fernández A, Guiu M, Mari B, Fuego A, Gomis RR, López-Otín C. 2014. The anti-metastatic activity of collagenase-2 in breast cancer cells is mediated by a signaling pathway involving decorin and miR-21. *Oncogene* 33:3054-63.
- Sorsa T, Tjäderhane L, Salo T. 2004. Matrix metalloproteinases (MMPs) in oral diseases. *Oral Dis* 10:311-8.
- Stadlmann S, Pollheimer J, Moser PL, Raggi A, Amberger A, Margreiter R, Offner FA, Mikuz G, Dirnhofer S, Moch H. 2003. Cytokine-regulated expression of collagenase-2 (MMP-8) is involved in the progression of ovarian cancer. *Eur J Cancer* 39:2499-505.
- Stalnikowicz R, Benbassat J. 1990. Risk of gastric cancer after gastric surgery for benign disorders. *Arch Intern Med* 150:2022-6.
- Sørensen NM, Byström P, Christensen IJ, Berglund A, Nielsen HJ, Brünner N, Glimelius B. 2007. TIMP-1 is significantly associated with objective response and survival in metastatic colorectal cancer patients receiving combination of irinotecan, 5-fluorouracil, and folinic acid. *Clin Cancer Res* 13:4117-22.
- Sørensen NM, Schroll AS, Jensen V, Christensen IJ, Nielsen HJ, Brünner N. 2008. Comparative studies of tissue inhibitor of metalloproteinases-1 in plasma, serum

- and tumour tissue extracts from patients with primary colorectal cancer. *Scand J Gastroenterol* 43:186-91.
- Taban O, Cimpean AM, Raica M, Olariu S. 2014. PROX1 expression in gastric cancer: from hypothesis to evidence. *Anticancer Res* 34:3439-46.
- Takeno S, Hashimoto T, Maki K, Shibata R, Shiwaku H, Yamana I, Yamashita R, Yamashita Y. 2014. Gastric cancer arising from the remnant stomach after distal gastrectomy: a review. *World J Gastroenterol* 20:13734-40.
- Taniuchi K, Tsuboi M, Sakaguchi M, Saibara T. 2018. Measurement of serum PODXL concentration for detection of pancreatic cancer. *Onco Targets Ther* 11:1433-45.
- Tanizawa Y, Terashima M. 2010. Lymph node dissection in the resection of gastric cancer: review of existing evidence. *Gastric Cancer* 13:137-48.
- Tanner M, Hollmén M, Junttila TT, Kapanen AI, Tommola S, Soini Y, Helin H, Salo J, Joensuu H, Sihvo E, Elenius K, Isola J. 2005. Amplification of HER-2 in gastric carcinoma: association with topoisomerase II $\alpha$  gene amplification, intestinal type, poor prognosis and sensitivity to trastuzumab. *Ann Oncol* 16:273-8.
- Theuer CP, de Virgilio C, Keese G, French S, Arnell T, Tolmos J, Klein S, Powers W, Oh T, Stabile BE. 1996. Gastric adenocarcinoma in patients 40 years of age or younger. *Am J Surg* 172:473-476.
- Thorban S, Böttcher K, Etter M, Roder JD, Busch R, Siewert JR. 2000. Prognostic factors in gastric stump carcinoma. *Ann Surg* 231:188-94.
- Tian Z, D'Arcy P, Wang X, Ray A, Tai YT, Hu Y, Carrasco RD, Richardson P, Linder S, Chauhan D, Anderson KC. 2014. A novel small molecule inhibitor of deubiquitylating enzyme USP14 and UCHL5 induces apoptosis in multiple myeloma and overcomes bortezomib resistance. *Blood* 123:706-16.
- Torhorst J, Bucher C, Kononen J, Haas P, Zuber M, Köchli OR, Mross F, Dieterich H, Moch H, Mihatsch M, Kallioniemi OP, Sauter G. 2001. Tissue microarrays for rapid linking of molecular changes to clinical endpoints. *Am J Pathol* 159:2249-56.
- Torre LA, Bray F, Siegel RL, Ferlay J, Lortet-Tieulent J, Jemal A. 2015. Global cancer statistics, 2012. *CA Cancer J Clin* 65:87-108.
- Tramacere I, Negri E, Pelucchi C, Bagnardi V, Rota M, Scotti L, Islami F, Corrao G, La Vecchia C, Boffetta P. 2012. A meta-analysis on alcohol drinking and gastric cancer risk. *Ann Oncol* 23:28-36.
- Tsugane S, Sasazuki S. 2007. Diet and the risk of gastric cancer: review of epidemiological evidence. *Gastric Cancer* 10:75-83.

- Tuomainen AM, Nyvssönen K, Laukkanen JA, Tervahartiala T, Tuomainen T-P, Salonen JT, Sorsa T, Pussinen PJ. 2007. Serum matrix metalloproteinase-8 concentrations are associated with cardiovascular outcome in men. *Arterioscler Thromb Vasc Biol* 27:2722–8.
- Uemura N, Okamoto S, Yamamoto S, Matsumura N, Yamaguchi S, Yamakido M, Tanivama K, Sasaki N, Schlemper RJ. 2001. *Helicobacter pylori* infection and the development of gastric cancer. *N Engl J Med* 345:784-9.
- Uhlén M, Björling E, Agaton C, Szigvarto CA, Amini B, Andersen E, Andersson AC, Angelidou P, Asplund A, Asplund C, Berglund L, Bergström K, Brumer H, Cerian D, Ekström M, Elobeid A, Eriksson C, Fagerberg L, Falk R, Fall J, Forsberg M, Björklund MG, Gumbel K, Halimi A, Hallin I, Hamsten C, Hansson M, Hedhammar M, Hercules G, Kampf C, Larsson K, Lindskog M, Lodewyckx W, Lund J, Lundberg J, Magnusson K, Malm E, Nilsson P, Odling J, Oksvold P, Olsson I, Oster E, Ottosson J, Paavilainen L, Persson A, Rimini R, Rockberg J, Runeson M, Sivertsson A, Sköllerö A, Steen J, Stenvall M, Sterkv F, Strömberg S, Sundberg M, Tegel H, Tourle S, Wahlund E, Waldén A, Wan J, Wernérus H, Westberg J, Wester K, Wrethagen U, Xu LL, Hober S, Pontén F. 2005. A human protein atlas for normal and cancer tissues based on antibody proteomics. *Mol Cell Proteomics* 4:1920-32.
- Urbanski SJ, Edwards DR, Hershfield N, Huchcroft SA, Shaffer E, Sutherland L, Kossakowska AE. 1993. Expression pattern of metalloproteinases and their inhibitors changes with the progression of human sporadic colorectal neoplasia. *Diagn Mol Pathol* 2:81-9.
- van der Post RS, Vogelaar IP, Carneiro F, Guilford P, Huntsman D, Hoogerbrugge N, Caldas C, Schreiber KE, Hardwick RH, Ausems MG, Bardram L, Benusiglio PR, Bisseling TM, Blair V, Bleiker E, Boussioutas A, Cats A, Coit D, DeGregorio L, Figueiredo J, Ford JM, Heijkoop E, Hermens R, Humar B, Kaurah P, Keller G, Lai J, Ligtenberg MJ, O'Donovan M, Oliveira C, Pinheiro H, Ragnath K, Rasenberg E, Richardson S, Roviello F, Schackert H, Seruca R, Taylor A, Ter Huurne A, Tischkowitz M, Joe ST, van Diick B, van Grieken NC, van Hillegersberg R, van Sandick JW, Vehof R, van Krieken JH, Fitzgerald RC. 2015. Hereditary diffuse gastric cancer: updated clinical guidelines with an emphasis on germline CDH1 mutation carriers. *J Med Genet* 52:361-74.
- Van Lint P, Libert C. 2006. Matrix metalloproteinase-8: cleavage can be decisive. *Cytokine Growth Factor Rev* 17:217-23.
- Varley JM, McGown G, Thorncroft M, Tricker KJ, Teare MD, Santibanez-Koref MF, Martin J, Birch JM, Evans DG. 1995. An extended Li-Fraumeni kindred with gastric carcinoma and a codon 175 mutation in TP53. *J Med Genet* 32:942-5.
- Vasen HF, Wijnen JT, Menko FH, Kleibeuker JH, Taal BG, Griffioen G, Nagengast FM, Meijers-Heijboer EH, Bertario L, Varesco L, Bisgaard ML, Mohr J, Fodde R, Khan PM. 1996. Cancer risk in families with hereditary nonpolyposis colorectal cancer diagnosed by mutation analysis. *Gastroenterology* 110:1020-7.



## References

- Versmold B, Felsberg J, Mikeska T, Ehrentraut D, Köhler J, Hampl JA, Röhn G, Niederacher D, Betz B, Hellmich M, Pietsch T, Schmutzler RK, Waha A. 2007. Epigenetic silencing of the candidate tumor suppressor gene PROX1 in sporadic breast cancer. *Int J Cancer* 121:547-54.
- Vihinen P, Koskivuo I, Syrjänen K, Tervahartiala T, Sorsa T, Pyrhönen S. 2008. Serum matrix metalloproteinase-8 is associated with ulceration and vascular invasion of malignant melanoma. *Melanoma Res* 18:268-73.
- Visse R, Nagase H. 2003. Matrix metalloproteinases and tissue inhibitors of metalloproteinases: structure, function, and biochemistry. *Circ Res* 92:827-39.
- Vitureira N, Andrés R, Pérez-Martínez E, Martínez A, Bribián A, Blasi J, Chelliah S, López-Doménech G, De Castro F, Burgaya F, McNagny K, Soriano E. 2010. Podocalyxin is a novel polysialylated neural adhesion protein with multiple roles in neural development and synapse formation. *PLoS One* 5:e12003.
- Väyrynen JP, Vornanen J, Tervahartiala T, Sorsa T, Bloigu R, Salo T, Tuomisto A, Mäkinen MJ. 2012. Serum MMP-8 levels increase in colorectal cancer and correlate with disease course and inflammatory properties of primary tumors. *Int J Cancer* 131:E463-74.
- Wang CS, Wu TL, Tsao KC, Sun CF. 2006. Serum TIMP-1 in gastric cancer patients: a potential prognostic biomarker. *Ann Clin Lab Sci* 36:23-30.
- Wang F, Meng W, Wang B, Oiao L. 2014. Helicobacter pylori-induced gastric inflammation and gastric cancer. *Cancer Lett* 345:196-202.
- Wang J, Zhao Y, Oi R, Zhu X, Huang C, Cheng S, Wang S, Oi X. 2016. Prognostic role of podocalyxin-like protein expression in various cancers: A systematic review and meta-analysis. *Oncotarget* 8:52457-64.
- Wang K, Kan J, Yuen ST, Shi ST, Chu KM, Law S, Chan TL, Kan Z, Chan AS, Tsui WY, Lee SP, Ho SL, Chan AK, Cheng GH, Roberts PC, Reito PA, Gibson NW, Pocalvko DJ, Mao M, Xu J, Leung SY. 2011. Exome sequencing identifies frequent mutation of ARID1A in molecular subtypes of gastric cancer. *Nat Genet* 43:1219-23.
- Wang L, Chen YJ, Xu K, Wang YY, Shen XZ, Tu RQ. 2014. High expression of UCH37 is significantly associated with poor prognosis in human epithelial ovarian cancer. *Tumour Biol* 35:11427-33.
- Wicks SJ, Grocott T, Haros K, Maillard M, ten Dijke P, Chantrv A. 2006. Reversible ubiquitination regulates the Smad/TGF-beta signalling pathway. *Biochem Soc Trans* 34:761-3.
- Wicks SJ, Haros K, Maillard M, Song L, Cohen RE, Dijke PT, Chantrv A. 2005. The deubiquitinating enzyme UCH37 interacts with Smads and regulates TGF-beta signalling. *Oncogene* 24:8080-4.

- Wigle JT, Oliver G. 1999. Prox1 function is required for the development of the murine lymphatic system. *Cell* 98:769-78.
- Will H, Atkinson SJ, Butler GS, Smith B, Murphy G. 1996. The soluble catalytic domain of membrane type 1 matrix metalloproteinase cleaves the propeptide of progelatinase A and initiates autoproteolytic activation: regulation by TIMP-2 and TIMP-3. *J Biol Chem* 271:17119-23.
- Willis S, Truong S, Gribnitz S, Fass J, Schumpelick V. 2000. Endoscopic ultrasonography in the preoperative staging of gastric cancer: accuracy and impact on surgical therapy. *Surg Endosc* 14:951-4.
- Wu MS, Lee CW, Shun CT, Wang HP, Lee WJ, Chang MC, Sheu JC, Lin JT. 2000. Distinct clinicopathologic and genetic profiles in sporadic gastric cancer with different mutator phenotypes. *Genes Chromosomes Cancer* 27:403-11.
- Würtz SO, Schrohl AS, Mouridsen H, Brünner N. 2008. TIMP-1 as a tumor marker in breast cancer--an update. *Acta Oncol* 47:580-90.
- Yamaoka Y, Kato M, Asaka M. 2008. Geographic differences in gastric cancer incidence can be explained by differences between *Helicobacter pylori* strains. *Intern Med* 47:1077-83.
- Yang XJ, Huang CQ, Suo T, Mei LJ, Yang GL, Cheng FL, Zhou YF, Xiong B, Yonemura Y, Li Y. 2011. Cytoreductive surgery and hyperthermic intraperitoneal chemotherapy improves survival of patients with peritoneal carcinomatosis from gastric cancer: final results of a phase III randomized clinical trial. *Ann Surg Oncol* 18:1575-81.
- Yao T, Song L, Xu W, DeMartino GN, Florens L, Swanson SK, Washburn MP, Conaway RC, Conaway JW, Cohen RE. 2006. Proteasome recruitment and activation of the Uch37 deubiquitinating enzyme by Adm1. *Nat Cell Biol* 8:994-1002.
- Ychou M, Boige V, Pignon JP, Conroy T, Bouché O, Lebreton G, Ducourtieux M, Bedenne L, Fabre JM, Saint-Aubert B, Genève J, Lasser P, Rougier P. 2011. Perioperative chemotherapy compared with surgery alone for resectable gastroesophageal adenocarcinoma: an FNCLCC and FFCD multicenter phase III trial. *J Clin Oncol* 29:1715-21.
- Yildirim M, Kava V, Demircence O, Gunduz S, Bozcuk H. 2015. Prognostic significance of p53 in gastric cancer: a meta- analysis. *Asian Pac J Cancer Prev* 16:327-32.
- Yoo J, Kang J, Lee HN, Aguilar B, Kafka D, Lee S, Choi I, Lee J, Ramu S, Haas J, Koh CJ, Hong YK. 2010. Kaposin-B enhances the PROX1 mRNA stability during lymphatic reprogramming of vascular endothelial cells by Kaposi's sarcoma herpes virus. *PLoS Pathog* 6:e1001046.
- Yoshiji H, Harris SR, Raso E, Gomez DE, Lindsay CK, Shibuya M, Sinha CC, Thorgeirsson UP. 1998. Mammary carcinoma cells over-expressing tissue

## References

- inhibitor of metalloproteinases-1 show enhanced vascular endothelial growth factor expression. *Int J Cancer* 75:81-7.
- Yoshikawa T, Tsuburaya A, Kobayashi O, Sairenji M, Motohashi H, Yanoma S, Noguchi Y. 2001. Intratumoral concentrations of tissue inhibitor of matrix metalloproteinase 1 in patients with gastric carcinoma a new biomarker for invasion and its impact on survival. *Cancer* 91:1739-44.
- Yoshimoto T, Takahashi M, Nagayama S, Watanabe G, Shimada Y, Sakasi Y, Kubo H. 2007. RNA mutations of *prox1* detected in human esophageal cancer cells by the shifted termination assay. *Biochem Biophys Res Commun* 359:258-62.
- Zeng ZS, Cohen AM, Zhang ZF, Stetler-Stevenson W, Guillem JG. 1995. Elevated tissue inhibitor of metalloproteinase 1 RNA in colorectal cancer stroma correlates with lymph node and distant metastases. *Clin Cancer Res* 1:899-906.
- Zhang B, Ji S, Ma F, Ma Q, Lu X, Chen X. 2016. miR-489 acts as a tumor suppressor in human gastric cancer by targeting PROX1. *Am J Cancer Res* 6:2021-2030.
- Zhang J, Zhu Z, Sheng J, Yu Z, Yao B, Huang K, Zhou L, Qiu Z, Huang C. 2017. miR-509-3-5P inhibits the invasion and lymphatic metastasis by targeting PODXL and serves as a novel prognostic indicator for gastric cancer. *Oncotarget* 8:34867-83.
- Zhu WG, Xua DF, Pu J, Zong CD, Li T, Tao GZ, Ji FZ, Zhou XL, Han JH, Wang CS, Yu CH, Yi JG, Su XL, Ding JX. 2012. A randomized, controlled, multicenter study comparing intensity-modulated radiotherapy plus concurrent chemotherapy with chemotherapy alone in gastric cancer patients with D2 resection. *Radiother Oncol* 104:361-6.
- Zinovieva RD, Duncan MK, Johnson TR, Torres R, Polymeropoulos MH, Tomarev SI. 1996. Structure and chromosomal localization of the human homeobox gene *Prox 1*. *Genomics* 35:517-22.

## **14 ORIGINAL PUBLICATIONS**