

<https://helda.helsinki.fi>

---

## Surgical Outcome of Very Small Intracranial Aneurysms Utilizing the Double Clip Technique

Rahmanian, Abdolkarim

2018-02

---

Rahmanian , A , Ghaffarpasand , F , Alibai , E , Choque-Velasquez , J , Jahromi , B R &  
Hernesniemi , J 2018 , ' Surgical Outcome of Very Small Intracranial Aneurysms Utilizing the  
Double Clip Technique ' , World Neurosurgery , vol. 110 , pp. E605-E611 . <https://doi.org/10.1016/j.wneu.2017.11.060>

---

<http://hdl.handle.net/10138/300964>

<https://doi.org/10.1016/j.wneu.2017.11.060>

---

publishedVersion

---

*Downloaded from Helda, University of Helsinki institutional repository.*

*This is an electronic reprint of the original article.*

*This reprint may differ from the original in pagination and typographic detail.*

*Please cite the original version.*



## Surgical Outcome of Very Small Intracranial Aneurysms Utilizing the Double Clip Technique

Abdolkarim Rahmanian<sup>1</sup>, Fariborz Ghaffarpassand<sup>2</sup>, Ehsanali Alibai<sup>1</sup>, Joham Choque-Velasquez<sup>3</sup>, Behnam Rezai Jahromi<sup>3</sup>, Juha Hernesniemi<sup>3</sup>

■ **OBJECTIVES:** To report the outcome of patients with very small intracranial aneurysm (VSIA) undergoing surgical clipping using a double-clip technique.

■ **METHODS:** This cross-sectional study was conducted in Namazi Hospital, the main referral neurovascular center in Southern Iran during a 6-year period from September 2010 to March 2016. All patients with VSIA ( $\leq 3$  mm) undergoing surgery with double-clip technique were included. This technique reduces the clip slippage. The short- and long-term outcomes determined by Glasgow outcome score (GOS), modified Rankin Scale (MRS), and complications.

■ **RESULTS:** Operations were performed on 32 VSIA in 26 patients with a mean  $\pm$  SD age of  $55.7 \pm 10.1$  years. Middle cerebral artery was the most common location for VSIA (50.0%). There was no neck remnant, and the complete occlusion rate was 100%. The rate of intraoperative aneurysm rupture was 30.8%, and none of the patients experienced rebleeding. The 6-month mortality rate was 0% in ruptured VSIA and 6.25% in unruptured VSIA. Most of the patients had favorable outcomes (88.5%), and the overall mortality rate was 11.5%. The rate of permanent neurologic deficit was 10.0% in ruptured and 12.5% in unruptured VSIA. Multivariate logistic regression analysis revealed no association between baseline and clinical characteristics and outcome in this series.

■ **CONCLUSION:** VSIA are difficult to treat because of their small sizes; therefore, with a double-clip technique,

one can reduce complications related to the treatment of small aneurysms.

### INTRODUCTION

Very small intracranial aneurysms (VSIA), defined as intracranial aneurysms measuring 3 mm or less,<sup>1,2</sup> are rare, and their management remains a dilemma for neurosurgeons.<sup>3</sup> As the natural course and life-time risk of bleeding in unruptured VSIA is not fully understood, there is controversy regarding their management.<sup>4,5</sup> Most of the authors believe that microsurgery is an acceptable option for treatment of ruptured VSIA, because coiling of these aneurysms is technically demanding and is associated with higher complication rates compared with larger aneurysms.<sup>6</sup> The surgical outcomes for VSIA (both ruptured and unruptured) have been excellent with low mortality and morbidity rates.<sup>1,7-9</sup>

Surgical management of VSIA requires special considerations to minimize the complications and morbidity rates. These aneurysms should be clipped with mini-clips, which have a smaller closing force than the standard aneurysm clips.<sup>7,10</sup> Surgeon and operating room experience are among the most important factors determining the outcome in surgical management of patients with VSIA.<sup>1,2,7,8</sup> Recently, a Helsinki team<sup>7</sup> presented a novel technique in which two mini-clips are applied parallel to each other for obliterating the VSIA (double-clip technique), and now there is a desire to check study this methodology in different environment. The aim of the current study was to report the feasibility and safety of the

#### Key words

- Double-clip technique
- Outcome
- Surgical clipping
- Very small intracranial aneurysms
- VSIA

#### Abbreviations and Acronyms

- CT:** Computed tomography
- GOS:** Glasgow outcome score
- MRS:** Modified Rankin Scale
- VSIA:** Very small intracranial aneurysm

From the <sup>1</sup>Department of Neurosurgery and <sup>2</sup>Student Research Committee, Shiraz University of Medical Sciences, Shiraz, Iran; and <sup>3</sup>Department of Neurosurgery, Helsinki University Hospital and University of Helsinki, Helsinki, Finland

To whom correspondence should be addressed: Fariborz Ghaffarpassand, M.D.  
[E-mail: [fariborz.ghaffarpassand@gmail.com](mailto:fariborz.ghaffarpassand@gmail.com); [ghaffarf@sums.ac.ir](mailto:ghaffarf@sums.ac.ir)]

Citation: *World Neurosurg.* (2018) 110:e605-e611.  
<https://doi.org/10.1016/j.wneu.2017.11.060>

Journal homepage: [www.WORLDNEUROSURGERY.org](http://www.WORLDNEUROSURGERY.org)

Available online: [www.sciencedirect.com](http://www.sciencedirect.com)

1878-8750/\$ - see front matter © 2017 Elsevier Inc. All rights reserved.

double-clip technique for microsurgical management of VSIA in a large referral center in southern Iran.

## MATERIALS AND METHODS

### Study Population

This cross-sectional study was conducted during a 6-year period from September 2010 to March 2016 in Namazi Hospital, a tertiary healthcare center affiliated with Shiraz University of Medical Sciences. This center is the main referral center for neurovascular diseases in southern Iran with a high volume of patients and operations (both open and endovascular); it is well equipped and has good

resources.<sup>11,12</sup> We included all the patients with VSIA ( $\leq 3$  mm) who underwent operations in our center during the study period using a double-clip technique. We included ruptured (those presenting with subarachnoid hemorrhage) and unruptured (those being detected in neurovascular imagines) VSIA. The study protocol was approved by the institutional review board and medical ethics committee of Shiraz University of Medical Sciences. As this was a retrospective review of the medical charts, no informed written consents were required.

### Study Protocol

All the medical charts of the eligible patients were retrieved and reviewed for demographic, clinical, radiologic, and outcome data.



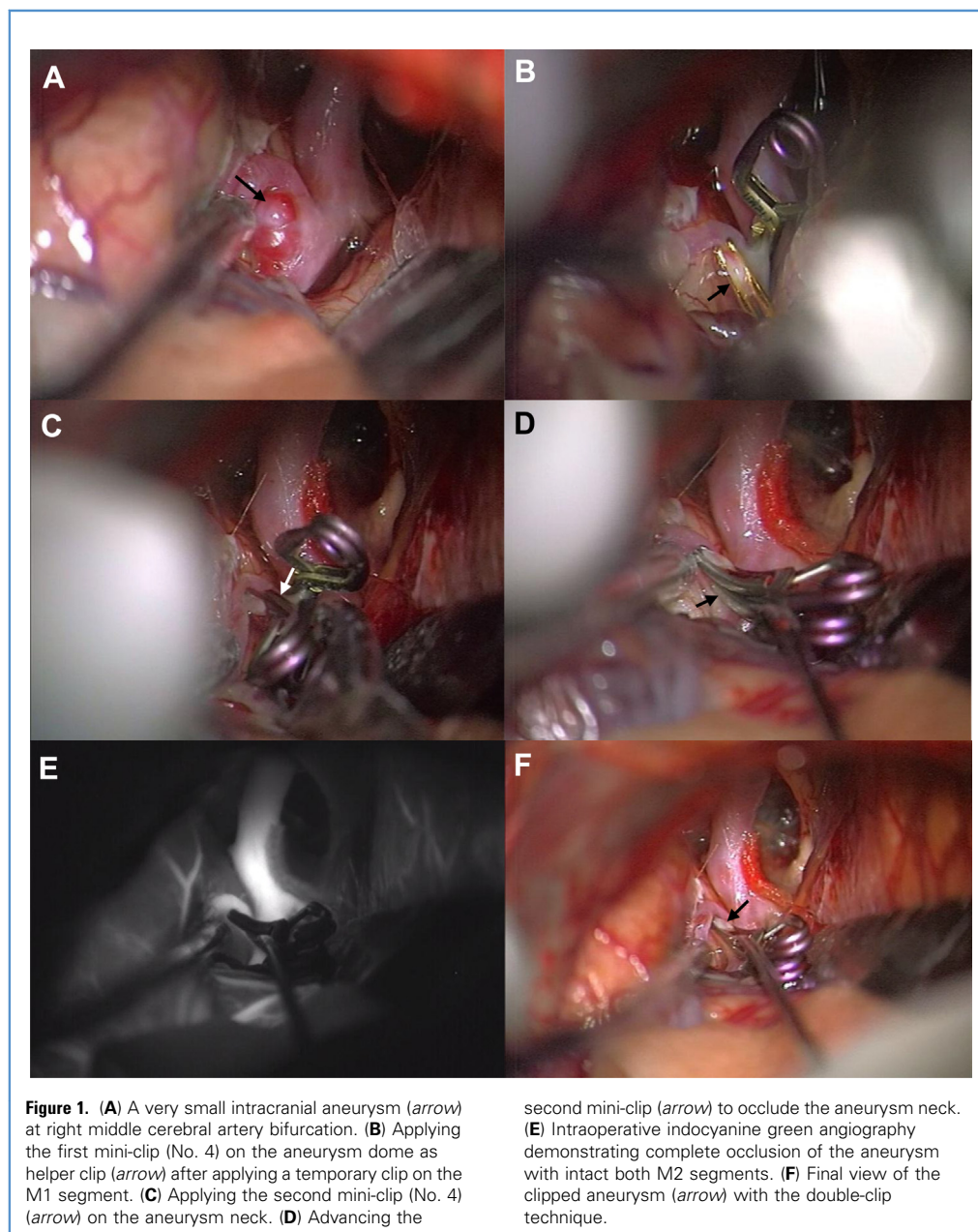

We recorded age, sex, presentation, number of total aneurysms, number of VSIA, location of aneurysms, and patients' clinical information (Glasgow Coma Scale score on admission, comorbidities). We reviewed the initial computed tomography (CT) scans and CT angiography of the patients and determined the total number and location of the intracranial aneurysms. We also determined the Fisher and Hunt and Hess grades in all the patients.<sup>13,14</sup> All the data were recorded with a data gathering form. We also reviewed the outpatient documents to record the information regarding the outcome scales. All the patients underwent open surgical occlusion of the VSIA by the first author (A.R.) in our center. Postoperative CT angiography was performed in all patients to determine the residual aneurysm. All the patients were followed for at least 6 months, and the functional recovery was evaluated using Glasgow outcome scale (GOS) and modified Rankin Scale (mRS).<sup>15</sup> We also recorded the intraoperative variables (duration, bleeding, and number of applied clips).

### Surgical Technique

We used lateral supraorbital or interhemispheric approaches for operation based on the aneurysm location and direction. After dissection of the arachnoid, we exposed the optic nerve and internal carotid artery and exposed the VSIA (Figure 1A). Next, an appropriate temporary clip was applied (Figure 1B). All patients underwent operations with the double-clip technique as described previously.<sup>7</sup> In this technique, we apply the first mini-clip on the aneurysm dome, leaving a small neck that is appropriate for applying the next clip (Figure 1B). The second mini-clip is then applied parallel to the first clip, obliterating the aneurysm neck completely (Figures 1C and D). This method decreases the risk of clip slippage, because the aneurysm neck is too small for the mini-clip to be stabilized. The patency of the main artery was checked intraoperatively with intraoperative indocyanine green angiography and Doppler sonography (Figure 1E). Next, the first clip can be removed or left in place based on the surgeon's preference (Figure 1F). The procedure is demonstrated in Video 1.

### Statistical Analysis

Statistical analysis was completed using SPSS version 18.0 (SPSS, Chicago, Illinois, USA). Data are presented as mean  $\pm$  SD and proportions as appropriate. To investigate the determinants of outcome in our series, we compared the baseline and clinical characteristics between those with favorable and unfavorable outcomes. The favorable outcome was defined as GOS of 4 and 5, and unfavorable outcome was defined as GOS of 1–3. The proportions were compared using Fisher exact test, and the parametric variables were compared using the independent t test. A two-sided P value less than 0.05 was considered statistically significant.

### RESULTS

We included 26 patients with 32 VSIA who underwent operations in our center with the double-clip technique. The mean age of the patients was  $55.7 \pm 10.1$  years (range, 28–74 years), and there were 17 (65.4%) women and 9 (34.6%) men among the patients. Total number of 32 VSIA were diagnosed in these 26 patients. Sixteen

(61.5%) patients had ruptured aneurysms, and 10 patients (38.5%) had unruptured ones. Hypertension was the most common comorbidity (50.0%), followed by ischemic heart disease (23.1%). The baseline characteristics of the patients are summarized in Table 1.

The middle cerebral artery was the most common location of VSIA (50.0%), followed by the anterior communicating artery (34.3%; Table 2). Preoperative hydrocephalus was detected in 14 patients (53.8%), of whom 1 patient (3.8%) required ventriculoperitoneal shunt insertion before surgery. There was no remnant, and the complete occlusion rate was 100%. None of the patients experienced rebleeding in follow-up. The intraoperative rupture of the VSIA occurred in 8 patients (30.8%). The intraoperative characteristics of the patients are summarized in Table 2. Most of the patients had favorable outcomes (88.5%) determined by good recovery in 80.7% according to 6-month GOS and no significant disability in 61.5% according to 6-month mRS score; 81.25 of those with unruptured VSIA had favorable outcomes, and 18.75% of them unfavorable outcomes. Ninety percent of those with ruptured VSIA had favorable outcomes, and 10% of them had unfavorable outcomes. Table 3 summarizes the outcome measures of the patients. We also compared the baseline and clinical characteristics between those with favorable and unfavorable outcome to determine the prognostic factors. However, we found that none of the factors were associated with the outcomes (Table 4). Even after adjusting for the confounders through a multivariate logistic regression model, we found no predictor of the outcome.

### DISCUSSION

VSIA are a dilemma for neurovascular surgeons because their management remains controversial.<sup>1,4,16</sup> Some trials have found that neurosurgical clipping is superior to endovascular coiling in patients with ruptured VSIA<sup>2,7,17,18</sup>; however, recent evidence suggests that these two are equal and in some parameters, endovascular coiling is superior to surgical clipping.<sup>19–22</sup> In the current study, we reported the outcomes for 26 patients with 32 VSIA in our referral center in southern Iran undergoing surgery with the double-clip technique. We found that most of the patients had excellent outcomes after 6 months. The mortality rate was 0% among unruptured and ruptured VSIA, and it was 3.8% among those with ruptured aneurysms other than VSIA. To our knowledge, this is the first study reporting surgical outcomes of patients from Iran with VSIA treated using a double-clip technique.

In the current study, we demonstrated that the total occlusion rate was 100%; none of the patients had remnant aneurysms, and none experienced rebleeding. The mortality rate was 0% in unruptured and ruptured VSIA groups, and was 3.8 in ruptured aneurysms other than VSIA. The rate of permanent neurologic deficit was 0% in unruptured and 3.8% in ruptured VSIA groups. The technique has been described previously by Kiran et al.<sup>7</sup> for patients with VSIA. In this technique, the first clip helps the second one to be applied properly, occluding the aneurysm. The second clip then can be removed according to the surgeons' preference. Kiran et al.<sup>7</sup> reported a surgery associated mortality and morbidity of 0% in 39 patients with 40 VSIA undergoing surgical clipping using a double-clip technique.



Video available at  
WORLDNEUROSURGERY.ORG



**Table 1.** Baseline Characteristics of 26 Patients With 32 Very Small Intracranial Aneurysms Undergoing Microsurgery Using a Double-Clip Technique

Variable	Value
Age (years), mean $\pm$ SD	55.7 $\pm$ 10.1
Sex, n (%)	
Men	9 (34.6)
Women	17 (65.4)
Presentation	
Ruptured VSIA, n (%)	16 (61.5%)
Unruptured VSIA, n (%)	10 (38.5%)
GCS score on admission, mean $\pm$ SD	14.1 $\pm$ 1.76
Hunt and Hess grade, n (%)	
1	8 (30.8)
2	8 (30.8)
4	1 (3.8)
5	2 (7.7)
Fisher grade, n (%)	
1	2 (7.7)
2	4 (15.4)
3	12 (46.2)
4	1 (3.8)
Comorbidities, n (%)	
Hypertension	13 (50.0)
Ischemic heart disease	6 (23.1)
Smoking	7 (26.9)
Diabetes mellitus	2 (7.7)
Opium addiction	3 (11.5)
Total number of intracranial aneurysms, n (%)	
1	12 (46.2)
2	6 (23.1)
3	6 (23.1)
5	2 (7.7)
Total number of VSIA, n (%)	
1	22 (84.6)
2	2 (7.7)
3	2 (7.7)

VSIA, very small intracranial aneurysm; GCS, Glasgow Coma Scale.

One of the interesting findings of our study was the rate of clip slippage (71.8%) and intraoperative rupture of VSIA (30.8%). The high rate of clip slippage in patients with VSIA has been reported previously with different frequencies in different series.<sup>1,2,7,8</sup> This is probably because of elastic consistency of the aneurysm wall in

**Table 2.** Preoperative and Intraoperative Characteristics of 32 Very Small Intracranial Aneurysms in 26 Patients Undergoing Microsurgery With a Double-Clip Technique

Characteristics	Frequency
Location of VSIA	
MCA (%)	16 (50.0%)
A-Com (%)	11 (34.3%)
P-Com (%)	3 (9.3%)
ACA (%)	1 (3.2%)
Internal Carotid (%)	1 (3.2%)
Intraoperative variables	
Intraoperative rupture (%)	8 (30.8%)
First clip slippage	23 (71.8%)
Preoperative VP-Shunt insertion (%)	2 (7.7%)
Intraoperative bleeding (mL)	180.1 $\pm$ 137.4
Operation duration (min)	68.9 $\pm$ 47.1
Surgery Approach	
Lateral supraorbital (%)	25 (96.2%)
Interhemispheric (%)	1 (3.8%)
Prognosis*	
Favorable (%)	23 (88.5%)
Unfavorable (%)	3 (11.5%)

VSIA, very small intracranial aneurysm; MCA, middle cerebral artery; A-Com, anterior communicating artery; P-Com, posterior communicating artery; ACA, anterior cerebral artery; VP, ventriculoperitoneal.

\*Favorable prognosis: Glasgow outcome score (GOS) of 4 or 5. Unfavorable prognosis: GOS of 1, 2, or 3.

addition to its low dome/neck ratio, which makes it difficult for the first mini-clip to stand on the aneurysm neck. The double-clip technique provides a decreased rate of clip slippage by providing a substructure for the second clip to occlude the neck completely. In our series, there was no second clip slippage and no remnant. The intraoperative rupture of the VSIA has also been reported previously in different series with various frequencies.<sup>23-25</sup> Several factors such as timing of surgery, male sex, epileptic seizures, presence of SAH, aneurysm location, and surgical experience affect the incidence of intraoperative aneurysm rupture.<sup>23-25</sup> The management of the intraoperative rupture is also devastating. In the case of intraoperative rupture of a VSIA, proximal and distal control with applying temporary clips should be performed, and the mini-clips should be readjusted to occlude the aneurysm. Other options include the complete occlusion of the parent vessel (if there is contralateral circulation), proximal-to-distal anastomosis, and removal of the aneurysmal segment.<sup>24,25</sup> In our series, all the situations were managed by proximal and distal control along with clip readjusting using the double-clip technique.

Another factor worthy of discussion is the rate of the multiple intracranial aneurysms including VSIA, which might affect the

**Table 3.** The Outcome of 26 Patients With Very Small Intracranial Aneurysms Undergoing Surgery With a Double-Clip Technique Determined With 6-Month Glasgow Outcome Score and Modified Rankin Scale Score

Outcome Scales	Unruptured VSIA (n = 16)	Ruptured VSIA (n = 10)
6-month GOS		
Good recovery (%)	12 (75.0%)	9 (90.0%)
Moderate disability (%)	1 (6.25%)	0 (0.0%)
Severe disability (%)	1 (6.25%)	0 (0.0%)
Persistent vegetative state (%)	1 (6.25%)	1 (10.0%)
Death (%)	1 (6.25%)	0 (0.0%)
6-month mRS score		
No symptoms (%)	3 (0.0%)	2 (20.0%)
No significant disability (%)	9 (55.6%)	7 (70.0%)
Slight disability (%)	1 (11.1%)	0 (0.0%)
Moderate disability (%)	0 (0.0%)	0 (0.0%)
Moderately severe disability (%)	0 (0.0%)	0 (0.0%)
Severe disability (%)	2 (22.2%)	1 (10.0%)
Dead (%)	1 (11.1%)	0 (0.0%)

GOS, Glasgow outcome score; mRS, modified Rankin Scale.

outcome and the risk of aneurysm rupture. In our series, 14 (53.8%) had multiple intracranial aneurysms including VSIA, whereas the rate was 17%–25.8% in other series.<sup>26,27</sup> Multiple intracranial aneurysms have been reported to be associated with polycystic kidney disease (PKD); however, none of our patients had PKD. We did not find any association between the outcome and the multiple intracranial aneurysms, whereas previous studies have demonstrated that those with multiple intracranial aneurysms are at higher risk for developing aneurysm rupture and SAH.<sup>28</sup> Large cohort studies have also demonstrated that the multiplicity of intracranial aneurysms affects the natural course and risk of rupture in VSIA.<sup>4,29</sup> Further study is required to shed light on the issue.

In the report by Bruneau et al.,<sup>1</sup> the mortality rate was 0% and the rate of total occlusion was 98.2%, and only 2.7% of patients experienced persistent neurologic complications, which is comparable to our study. In another recent study, Grasso and Perra<sup>2</sup> reported the outcomes for 53 patients with ruptured VSIA undergoing surgical clipping. Ischemia related to surgery was observed in 15% of patients, and hemorrhage occurred in 13.2% of patients. No mortality related to clipping was observed. Overall, major and minor neurologic deficits related to clipping were 5.2% and 2.2%, respectively. At the time of discharge, 84.0% of patients attained a favorable outcome (moderate, mild, or no disability). Only 8 patients (15.1%) had poor clinical outcomes, which is comparable with our study.<sup>2</sup> Krisht et al.<sup>8</sup> reported the surgical outcomes for 25 patients with unruptured VSIA. Surgery-related mortality was 0.82%. Surgery-related permanent morbidity was

**Table 4.** The Determinants of Favorable Outcome Measured by Glasgow Outcome Score in 26 Patients With Very Small Intracranial Aneurysms and Undergoing Microsurgical Clipping Using a Double-Clip Technique

Variables	Favorable Outcome (n = 23)	Unfavorable Outcome (n = 3)	P Value
Age (years), mean ± SD	55.26 ± 10.5	59.33 ± 6.02	0.522
Sex, n (%)			
Male	9 (39.1)	0 (0.0)	0.529
Female	14 (60.9)	3 (100.0)	
Presentation, n (%)			
Ruptured VSIA	16 (61.5)	—	
Unruptured VSIA	10 (38.5)	—	
GCS score on admission, mean ± SD	14.21 ± 1.73	12.33 ± 1.15	0.082
Hunt and Hess grade, n (%)			
1	8 (50.0)	0 (0.0)	0.266
2	6 (37.5)	2 (66.7)	
4	1 (6.3)	0 (0.0)	
5	1 (6.3)	1 (33.3)	
Fisher grade, n (%)			
1	2 (12.5)	0 (0.0)	0.091
2	4 (25.0)	0 (0.0)	
3	10 (62.5)	2 (66.7)	
4	0 (0.0)	1 (33.3)	
Comorbidities, n (%)			
Hypertension	11 (48.8)	2 (66.7)	0.500
Ischemic heart disease	4 (17.4)	2 (66.7)	0.123
Smoking	7 (30.4)	0 (0.0)	0.540
Diabetes mellitus	2 (8.7)	0 (0.0)	0.778
Opium addiction	3 (13.0)	0 (0.0)	0.681
Number of VSIA, n (%)			
1	19 (82.6)	3 (100.0)	0.735
2	2 (8.7)	0 (0.0)	
3	2 (8.7)	0 (0.0)	
Location of VSIA, n (%)			
MCA	14 (43.7)	2 (6.4)	0.722
A-Com	7 (21.8)	0 (0.0)	
P-Com	3 (9.4)	0 (0.0)	

VSIA, very small intracranial aneurysm; GCS, Glasgow Coma Scale; MCA, middle cerebral artery; A-Com, anterior communicating artery; ACA, anterior cerebral artery; VP, ventriculoperitoneal.

Continues

Table 4. Continued

Variables	Favorable Outcome (n = 23)	Unfavorable Outcome (n = 3)	P Value
ACA	4 (12.5)	1 (3.1)	
Internal carotid artery	1 (3.1)	0 (0.0)	
Intraoperative variables			
Intraoperative rupture, n (%)	6 (26.1)	2 (66.7)	0.215
Preoperative VP-shunt insertion, n (%)	2 (8.7)	0 (0.0)	
Intraoperative bleeding (mL), mean $\pm$ SD	166.52 $\pm$ 113.7	283.33 $\pm$ 275.3	0.171
Operation duration (minutes), mean $\pm$ SD	62.7 $\pm$ 42.2	116.6 $\pm$ 65.1	0.060
VSIA, very small intracranial aneurysm; GCS, Glasgow Coma Scale; MCA, middle cerebral artery; A-Com, anterior communicating artery; ACA, anterior cerebral artery; VP, ventriculoperitoneal.			

3.44%, and transient surgery-related mild morbidities were 7.7%. Immediate and 3-month postsurgical good outcome (Glasgow outcome score of 4–5) was recorded in 87.93% and 95.68%, respectively. Residual aneurysms were seen in none of the postoperative angiograms.<sup>8</sup> These statistics are comparable to those reported in the current study. The different statistics presented in the current study could be a result of these studies including patients with unruptured VSIA in which the surgery was performed in an elective setting. Most of our patients had ruptured VSIA or other ruptured intracranial aneurysms with high Hunt and Hess grades, which affected the outcomes negatively. The definition of small intracranial aneurysm also differs between these studies; Krisht et al.<sup>8</sup> define it as having a diameter less than 7 mm. Kiran et al.<sup>7</sup> and Bruneau et al.<sup>1</sup> define VSIA as having a diameter less than 3 mm, whereas Wiebers et al.<sup>4</sup> define them as

having a diameter less than 2 mm. In our study, we assumed the maximum diameter to be 3 mm.

There are some limitations to our study. First, we included both unruptured and ruptured VSIA or other intracranial aneurysms and reported the outcomes in this mixed population. The aim of the current study was to report the outcome in patients with VSIA undergoing surgery with a double-clip technique. Thus, we included all the patients to increase the sample size population and to determine the outcome measures. In addition, this limited number of included patients might be the explanation for not finding a predictor of the outcome in this series. Larger study populations are required to investigate the predictors. Second, this retrospective study used data from our registry. As a result, we could not retrieve some important information, such as long-term outcomes for all patients. Currently, we are creating and devising our online neurovascular registry to solve these problems. The other important limitation of the current study was that we used 16-slice spiral CT angiography with three-dimensional reconstruction for the evaluation of postoperative outcomes and complete occlusion. Remnants of a 3-mm aneurysm can be easily missed with this method. Thus, follow-up imaging with 4-vessel digital subtraction angiography is recommended.

## CONCLUSION

The double-clip technique is a safe and effective technique for clipping of VSIA (both ruptured and unruptured), and it is associated with low mortality and morbidity. The technique requires dexterity and can be learned and applied through practice and repetition.

## ACKNOWLEDGMENTS

We would like to acknowledge the assistance of Mr. Houshang Ghojeh Beig, Ms. Mozhdah Ranjbar, Ms. Fatemeh Zare, and the operating room and anesthesiology technicians at Namazi Hospital who participated in all the operations. We would also like to acknowledge the editorial assistant of the Diba Negar Research Institute for improving the manuscript.

## REFERENCES

1. Bruneau M, Amin-Hanjani S, Koroknay-Pal P, Bijlenga P, Jahromi BR, Lehto H, et al. Surgical clipping of very small unruptured intracranial aneurysms. *Neurosurgery*. 2016;78:47–52.
2. Grasso G, Perra G. Surgical management of ruptured small cerebral aneurysm: outcome and surgical notes. *Surg Neurol Int*. 2015;6:185.
3. Chan DYC, Abrigo JM, Cheung TCY, Siu DY, Poon WS, Ahuja AT, et al. Screening for intracranial aneurysms? Prevalence of unruptured intracranial aneurysms in Hong Kong Chinese. *J Neurosurg*. 2016;124:1245–1249.
4. Wiebers DO, Whisnant JP, Huston J 3rd, Meissner I, Brown RD Jr, Piepgras DG, et al. Unruptured intracranial aneurysms: natural history, clinical outcome, and risks of surgical and endovascular treatment. *Lancet*. 2003;362:103–110.
5. Mahaney KB, Brown RD, Meissner I, Piepgras DG, Huston J 3rd, Zhang J, et al. Age-related differences in unruptured intracranial aneurysms: 1-year outcomes. *J Neurosurg*. 2014;121:1024–1038.
6. Brinjikji W, Lanzino G, Cloft HJ, Rabinstein A, Kallmes DF. Endovascular treatment of very small (3 mm or smaller) intracranial aneurysms: report of a consecutive series and a meta-analysis. *Stroke*. 2009;41:116–121.
7. Sai Kiran NA, Jahromi BR, Velasquez JC, Hijazy F, Goehre F, Kivisaari R, et al. Double-clip technique for the microneurosurgical management of very small (<3 mm) intracranial aneurysms. *Neurosurgery*. 2015;111(suppl 2):1.
8. Krisht AF, Gomez J, Partington S. Outcome of surgical clipping of unruptured aneurysms as it compares with a 10-year nonclipping survival period. *Neurosurgery*. 2006;58:207–216.
9. Rahmanian A, Ghaffarpasand F, Derakhshan N. Surgical outcome of patients with very small intracranial aneurysms: a single-center experience from southern Iran. *World Neurosurg*. 2017;98:470–478.
10. van Rooij WJ, Keeren GJ, Peluso JPP, Sluzewski M. Clinical and angiographic results of coiling of 196 very small ( $\leq 3$  mm) intracranial aneurysms. *Am J Neuroradiol*. 2009;30:835–839.
11. Razmkon A, Kivelev J, Romani R, Kivelev J, Romani R, Alibai EA, et al. Benefits of early aneurysm surgery: Southern Iran experience. *Surg Neurol Int*. 2012;3:156.
12. Rahmanian A, Masoudi MS, Ghaffarpasand F, Ashraf MH, Alibai E. Outcome of microsurgical revascularization in patients with moyamoya disease: first report from Iranian population. *Turk Neurosurg*. 2017 [E-pub ahead of print] <https://doi.org/10.5137/1019-5149.jtn.20480-17.0>.

13. Fisher CM, Kistler JP, Davis JM. Relation of cerebral vasospasm to subarachnoid hemorrhage visualized by computerized tomographic scanning. *Neurosurgery*. 1980;6:1-9.
14. Hunt WE, Hess RM. Surgical risk as related to time of intervention in the repair of intracranial aneurysms. *J Neurosurg*. 1968;28:14-20.
15. van Swieten JC, Koudstaal PJ, Visser MC, Schouten HJ, van Gijn J. Interobserver agreement for the assessment of handicap in stroke patients. *Stroke*. 1988;19:604-607.
16. Im SH, Han MH, Kwon OK, Kwon BJ, Kim SH, Kim JE, et al. Endovascular coil embolization of 435 small asymptomatic unruptured intracranial aneurysms: procedural morbidity and patient outcome. *Am J Neuroradiol*. 2008;30:79-84.
17. Froelich JJ, Neilson S, Peters-Wilke J, Dubey A, Thani N, Erasmus A, et al. Size and location of ruptured intracranial aneurysms: a 5-year clinical survey. *World Neurosurg*. 2016;91:260-265.
18. Molyneux AJ, Kerr RSC, Birks J, Ramzi N, Yarnold J, Sneade M, et al. Risk of recurrent subarachnoid haemorrhage, death, or dependence and standardised mortality ratios after clipping or coiling of an intracranial aneurysm in the International Subarachnoid Aneurysm Trial (ISAT): long-term follow-up. *Lancet Neurol*. 2009;8:427-433.
19. Molyneux AJ, Kerr RSC, Yu L-M, Clarke M, Sneade M, Yarnold JA, et al. International subarachnoid aneurysm trial (ISAT) of neurosurgical clipping versus endovascular coiling in 2143 patients with ruptured intracranial aneurysms: a randomised comparison of effects on survival, dependency, seizures, rebleeding, subgroups, and aneurysm occlusion. *Lancet*. 2005;366:809-817.
20. Molyneux A, Kerr R, Stratton I, Sandercock P, Clarke M, Shrimpton J, et al. International Subarachnoid Aneurysm Trial (ISAT) of neurosurgical clipping versus endovascular coiling in 2143 patients with ruptured intracranial aneurysms: a randomised trial. *Lancet*. 2002;360:1267-1274.
21. Molyneux AJ, Birks J, Clarke A, Sneade M, Kerr RSC. The durability of endovascular coiling versus neurosurgical clipping of ruptured cerebral aneurysms: 18 year follow-up of the UK cohort of the International Subarachnoid Aneurysm Trial (ISAT). *Lancet*. 2015;385:691-697.
22. van der Schaaf I, Algra A, Wermer M, Molyneux A, Clarke MJ, van Gijn J, et al. Endovascular coiling versus neurosurgical clipping for patients with aneurysmal subarachnoid haemorrhage. *Cochrane Database Syst Rev*. 2005;CD003085.
23. Lakicevic N, Vujotic L, Radulovic D, Cvrkota I, Samardzic M. Factors influencing intraoperative rupture of intracranial aneurysms. *Turk Neurosurg*. 2015;25:858-885.
24. Chen SF, Kato Y, Kumar A, Tan GW, Oguri D, Oda J, et al. Intraoperative rupture in the surgical treatment of patients with intracranial aneurysms. *J Clin Neurosci*. 2016;34:63-69.
25. Leipzig TJ, Morgan J, Horner TG, Payner T, Redelman K, Johnson CS. Analysis of intraoperative rupture in the surgical treatment of 1694 saccular aneurysms. *Neurosurgery*. 2005;56:455-468 [discussion: 455-468].
26. Jagadeesan BD, Delgado Almandoz JE, Kadkhodayan Y, Derdeyn CP, Cross DT 3rd, Chicoine MR, et al. Size and anatomic location of ruptured intracranial aneurysms in patients with single and multiple aneurysms: a retrospective study from a single center. *J Neurointerv Surg*. 2014;6:169-174.
27. Lai HP, Cheng KM, Yu SC, Au Yeung KM, Cheung YL, Chan CM, et al. Size, location, and multiplicity of ruptured intracranial aneurysms in the Hong Kong Chinese population with subarachnoid haemorrhage. *Hong Kong Med J*. 2009;15:262-266.
28. Lee GJ, Eom KS, Lee C, Kim DW, Kang SD. Rupture of very small intracranial aneurysms: incidence and clinical characteristics. *J Cerebrovasc Endovasc Neurosurg*. 2015;17:217-222.
29. Aishima K, Shimizu T, Aihara M, Yoshimoto Y. Lifetime effects of small unruptured intracranial aneurysms. *World Neurosurg*. 2016;95:434-440.

*Conflict of interest statement:* The authors declare that the article content was composed in the absence of any commercial or financial relationships that could be construed as a potential conflict of interest.

Received 18 August 2017; accepted 11 November 2017

Citation: *World Neurosurg*. (2018) 110:e605-e611.

<https://doi.org/10.1016/j.wneu.2017.11.060>

Journal homepage: [www.WORLDNEUROSURGERY.org](http://www.WORLDNEUROSURGERY.org)

Available online: [www.sciencedirect.com](http://www.sciencedirect.com)

1878-8750/\$ - see front matter © 2017 Elsevier Inc. All rights reserved.