

<https://helda.helsinki.fi>

Tonsillar granuloma associated with hypogammaglobulinemia

Laajala, Aleksi

2020-05-29

Laajala , A , Kuismin , O , Tastula , M , Tiitto , L , Kauppila , S , Salo , A , Astrom , P ,
Nissinen , A , Glumoff , V , Seppänen , M R J & Hautala , T 2020 , ' Tonsillar granuloma
associated with hypogammaglobulinemia ' , Allergy, Asthma, and Clinical Immunology , vol.
16 , no. 1 , 43 . <https://doi.org/10.1186/s13223-020-00441-1>

<http://hdl.handle.net/10138/319238>

<https://doi.org/10.1186/s13223-020-00441-1>

cc_by

publishedVersion

Downloaded from Helda, University of Helsinki institutional repository.

This is an electronic reprint of the original article.

This reprint may differ from the original in pagination and typographic detail.

Please cite the original version.

CASE REPORT

Open Access



Tonsillar granuloma associated with hypogammaglobulinemia

Aleksi Laajala^{1,2}, Outi Kuismin³, Mikko Tastula¹, Leena Tiitto⁴, Salla Kauppila⁵, Anna Salo⁶, Pirjo Töström⁷, Antti Nissinen⁷, Virpi Glumov⁷, Mikko R. J. Seppänen⁸ and Timo Hautala^{7,9*}

Abstract

Background: Rare tonsillar granulomas may be caused for example by infections, malignancies or sarcoidosis. Granulomas also occur in inborn errors of immunity (IEI) such as common variable immunodeficiency (CVID) with B cell maturation defects and hypogammaglobulinemia. CVID shares various features with sarcoidosis and drug-induced secondary hypogammaglobulinemia; careful consideration of differential diagnosis between these conditions is warranted.

Case presentation: A 29-year-old female with epilepsy developed dysphagia, dyspnea and impaired exercise tolerance. Obstruction caused by swollen lingual tonsil and edema in the epiglottis and arytenoid mucosa were found. Lingual tonsil and epiglottis biopsies displayed non-necrotizing granulomas. There was no evidence of viral, bacterial, mycobacterial or fungal infections. Chest X-ray, computerized tomography of chest and ultrasound of neck and abdomen remained unremarkable. Positron emission tomography/computed tomography (PET/CT) showed laryngeal enhancement. Empiric antimicrobials combined with prednisolone were insufficient to control her disease. In immunological evaluation, the patient had normal counts of B and T cells. Proportions of CD27⁺ memory B cells (30.3%) and IgD⁺ IgM⁺ CD27⁺ switched memory B cells (7.2%; normal range 6.5–29.2%) were normal. Percentage of activated CD21^{low} B cells was high (6.6%; normal range 0.6–3.5%). IgG (3.5 g/L; normal range 6.77–15.0 g/L) and all IgG subclass concentrations were low. Anti-polysaccharide responses were impaired, with 3/10 serotypes reaching a level of 0.35 µg/ml after immunization with Pneumovax[®]. The findings were consistent with hypogammaglobulinemia resembling CVID, possibly secondary to antiepileptic medication. Her dyspnea and dysphagia responded favorably to subcutaneous IgG and rituximab.

Conclusions: Tonsillar granulomas can be the presenting and only clinical feature of B cell deficiency, highlighting the diversity of symptoms and findings in primary or secondary immunodeficiencies.

Keywords: Granuloma, Hypogammaglobulinemia, Rituximab, Sarcoidosis

Background

Tonsillar granulomatous inflammation is rare, most commonly caused by tuberculosis or sarcoidosis. Rarely, Hodgkins lymphoma, toxoplasmosis, fungal infection and squamous cell carcinoma are associated with pharyngeal granulomas [1, 2]. Granulomatous

inflammation is frequently seen in common variable immunodeficiency (CVID), a heterogeneous immune defect characterized by aberrant B cell maturation, hypogammaglobulinemia, failure of specific antibody production, susceptibility to infections, and variable comorbidities [3–5]. Approximately 10–20% of CVID patients suffer from granulomatous inflammation, most commonly affecting lymph nodes and lungs [6, 7]. Differential diagnosis of secondary causes, such as drug-induced mechanisms, must be considered whenever

*Correspondence: timo.hautala@mnet.fi.

⁷ Research Unit of Biomedicine, University of Oulu, Oulu, Finland
Full list of author information is available at the end of the article



© The Author(s) 2020. This article is licensed under a Creative Commons Attribution 4.0 International License, which permits use, sharing, adaptation, distribution and reproduction in any medium or format, as long as you give appropriate credit to the original author(s) and the source, provide a link to the Creative Commons licence, and indicate if changes were made. The images or other third party material in this article are included in the article's Creative Commons licence, unless indicated otherwise in a credit line to the material. If material is not included in the article's Creative Commons licence and your intended use is not permitted by statutory regulation or exceeds the permitted use, you will need to obtain permission directly from the copyright holder. To view a copy of this licence, visit <http://creativecommons.org/licenses/by/4.0/>. The Creative Commons Public Domain Dedication waiver (<http://creativecommons.org/publicdomain/zero/1.0/>) applies to the data made available in this article, unless otherwise stated in a credit line to the data.

CVID or B cell maturation defect is suspected. In addition, distinguishing granulomatous CVID from sarcoidosis remains challenging, as recently reviewed by Ameratunga et al. [8]. Our patient presented with unusual granulomatous inflammation of the lingual tonsil and epiglottis causing dysphagia and airway obstruction; her condition shares features with primary and drug-induced B cell deficiency as well as sarcoidosis.

Case presentation

A 29-years-old female experienced an episode of mild upper respiratory tract infection followed by a slowly developing dysphagia and dyspnea. This led to impaired exercise tolerance lasting several months, with recent subacute exacerbation. There was no significant history of travel or exposure to infectious agents. She had not suffered from fever or other acute or chronic infectious symptoms. Her palatine tonsils had been removed in

childhood. She was diagnosed with epilepsy at age 17 and had been free of epileptic symptoms for over 5 years with levetiracetam (500 mg two times per day) and lamotrigine (150 mg two times per day). Her family history was unremarkable.

She spoke with hoarse voice, without signs or findings that would have suggested systemic involvement.

There were no signs of generalized mucosal disease. Fiberoptic examination showed swelling of the lingual tonsil, epiglottic and arytenoid mucosa, causing airway obstruction (Fig. 1a). C-reactive protein concentration and blood sedimentation rate were low, and anti-nuclear, anti-neutrophil, anti-glomerular basement membrane, anti-myeloperoxidase, anti-proteinase 3, tissue transglutaminase and cyclic citrullinated peptide antibodies were negative. Thyroid function was normal and thyroid peroxidase antibodies were 34 IU/ml (normal value < 60 IU/ml). Plasma parathyroid hormone (39 ng/l;

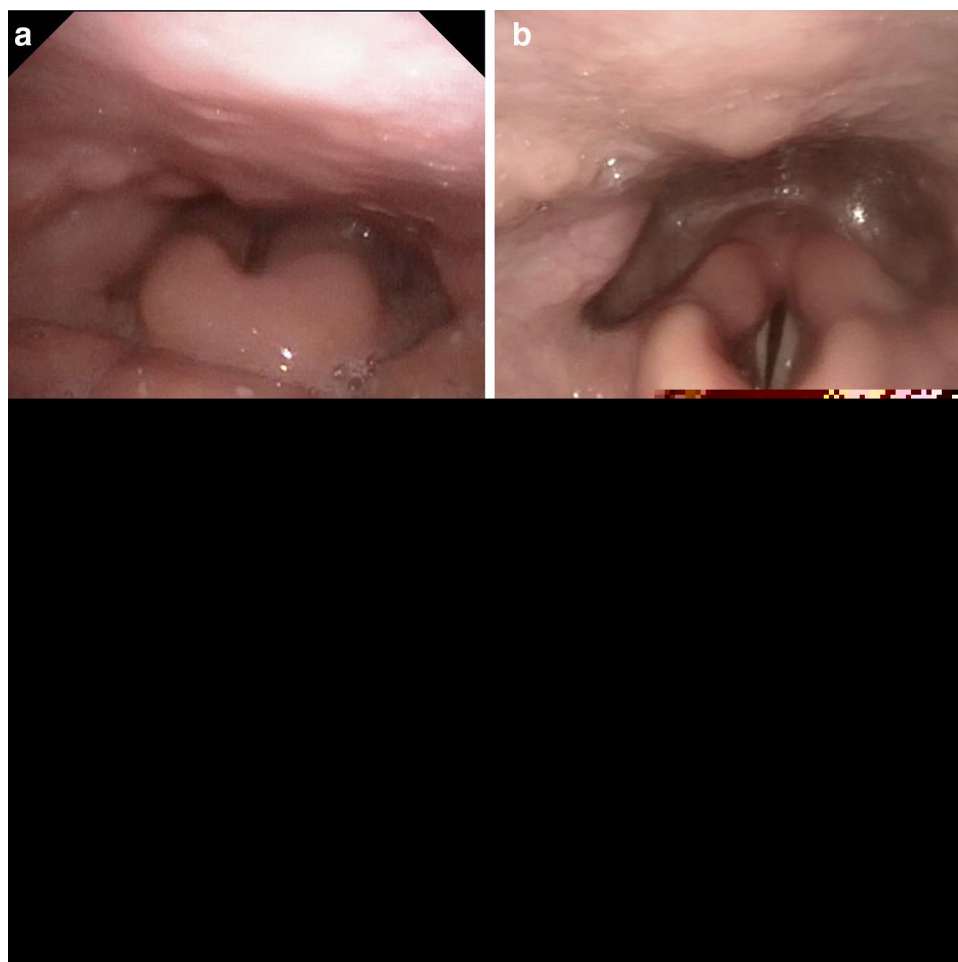

Fig. 1 Fiberoptic findings in primary situation (a) and a modest improvement in edema and symptoms during prednisolone 60 mg/days treatment (b). Significant improvement in edema and symptoms 2 weeks after rituximab (c). Seven months after rituximab treatment, the patient was free of symptoms (d)

normal 18–80 ng/l) and serum vitamin D-25 (77 nmol/l; normal >50 nmol/l) were normal. No evidence for acute or chronic viral, bacterial, mycobacterial or fungal infections, including hepatitis B and C, human immunodeficiency virus and tularemia, was found.

Due to her swollen lingual tonsil and laryngeal mucosa causing airway obstruction, she was hospitalized and received empiric cefuroxime (1.5 g thrice daily) and methylprednisolone (75 mg once daily, height 173 cm, weight 63 kg, prednisolone dose 1.2 mg/kg) intravenously. After a transient positive response, she was discharged from the hospital after 6 days. Soon after, she was readmitted to due to a rapid reoccurrence of the symptoms. A modest positive response was seen after per oral clindamycin and oral prednisolone (60 mg/days) with dose reduction for 14 days. Lingual tonsil and epiglottis were biopsied. Histology showed granulomatous reaction in lingual tonsil with CD68 (Kp-1) epithelioid histiocytes (Fig. 2). The CD20 B lymphocyte count was increased while Pax-5 positive B lymphocyte count was normal. CD138 plasma cells were scarce, and they showed polytypic kappa- and lambda light chain expression. The number of CD3 T cells was normal, and most T cells were CD4+. Eosinophils were practically absent and well-formed follicles were not seen. Epstein Barr virus in situ hybridization (EBER), p16, cytomegalovirus and mycobacteria were negative. Morphology, immunohistochemical staining, serum electrophoresis and bone marrow aspirate did not raise suspicion of lymphoid neoplasia, thus, no clonality studies were done.

Due to granulomas, sarcoidosis was considered. However, chest X-ray, computerized tomography of chest and ultrasound of neck and abdomen were unremarkable. Positron emission tomography/computed tomography (PET/CT) showed increased fluorodeoxyglucose (FDG) uptake in the lingual tonsil, without evidence of widespread sarcoidosis (Fig. 3). No other pathological FDG foci were found. Focal physiological FDG accumulation was seen in ureters on both sides of the spinal column. This is a common finding due to ureteral peristalsis and pooling of radiotracer in the recumbent patient. The patient had no neurological symptoms and brain magnetic resonance imaging was normal. Serum angiotensin converting enzyme (ACE) was within normal range (11–20 U/l; reference range 9–65 U/l) while daily urine calcium output was normal or slightly elevated (5.0–6.31 mmol; reference range 1.2–5.5 mmol).

Subsequently, an unusual presentation of primary or secondary immunodeficiency was considered. There was no consanguinity; the patient or her family had no history of repeated infections or autoimmunity. White cell, lymphocyte, and B, T and NK lymphocyte subset counts

were within normal limits. CD19 B cell count was $153 \times 10^9/l$ (normal range 80–616 $\times 10^9/l$). Proportions of memory CD27 B-cells (30.3%) and IgD IgM CD27 switched memory B cells 7.2%; (normal range 6.5–29.2%) were normal and the percentage of activated CD21^{low} B cells was high (6.6%; normal range 0.6–3.5%). Percentages of various CD3 CD4 and CD3 CD8 T cell subsets appeared normal. Serum total IgG (3.5 g/l; normal range 6.77–15.0 g/l) and all IgG subclass concentrations were low: IgG1 2.45 g/l (normal range 4.9–11.4 g/l), IgG2 0.91 g/l (normal range 1.5–6.4 g/l), IgG3 0.18 g/l (normal range 0.2–1.1 g/l) and IgG4 0.02 g/L (normal range 0.08–1.4 g/l). Anti-polysaccharide response to Pneumovax[®] were impaired, with only 3/10 serotypes reaching a level of 0.35 µg/ml after immunization. However, serum IgA (0.90 g/l; normal range 0.52–4.02 g/l) and IgM concentrations (0.57 g/l; normal range 0.47–2.84 g/l) were normal. Dihydrorhodamine test excluded chronic granulomatous disease. These findings were thus consistent with either granulomatous CVID or most likely secondary drug-induced hypogammaglobulinemia with a novel clinical presentation [3–5]. Genetic analysis (Blueprint Genetics, Primary Immunodeficiency Plus panel. <https://blueprintgenetics.com/tests/panels/immunology/primary-immunodeficiency-panel/>) did not find known mutations causative of CVID-like or other primary immunodeficiencies.

Due to symptomatic upper airway obstruction, dysphagia, lack of evident infection and unsatisfactory response to prednisolone treatment and possible granulomatous CVID, the patient received immunoglobulin replacement and rituximab therapy (Mabthera[®] 100 mg, 200 mg and 500 mg on three consecutive days combined with 100 mg hydrocortisone and 1 g paracetamol), with a favorable response within 2 weeks accompanied by significant improvement in dysphagia and respiratory symptoms. Seven months later, her exercise capacity was good. She has remained asymptomatic for over 16 months after rituximab treatment. Her laryngeal pharyngeal findings improved (Fig. 1). She continues to receive subcutaneous immunoglobulin replacement with serum IgG levels in the range of 10 to 12 g/l.

Discussion and conclusions

Our patient shares clinical and laboratory features with granulomatous CVID, with mild elevation in daily urine calcium. She lacks the most common and generally accepted sarcoidosis findings while plasma IgG levels and anti-polysaccharide antibody levels after Pneumovax[®] were low [9–11]. Low IgG concentration and inability to respond to a vaccine combined with B cell depletion therapy in serious airway involvement



Fig. 2 Histological findings (a, b) showing granulomatous reaction in lingual tonsil with CD68 (Kp-1) positive epithelioid histiocytes by immunohistochemistry (c). Strong CD20-immunopositivity in B-lymphocytes (d). Most CD3-positive (e) T-lymphocytes showed also CD4-positivity (f)

was thought to warrant IgG replacement. Although our patient's condition resembles possible CVID [3–5], normal blood IgA and CD4 levels are not typical of granulomatous CVID [6, 7]. She had been on antiepileptic treatment without obvious side-effects for years. Clozapine, carbamazepine, phenytoin, lamotrigine and levetiracetam use may rarely be associated with the development of subsequent hypogammaglobulinemia [12–14]. Her condition may have developed secondary to antiepileptic treatment. These observations highlight the importance of potential drug-induced mechanisms in B-cell deficiencies.

Whether our patient suffers from a novel and unusual presentation of primary or secondary hypogammaglobulinemia remains to be determined.

Though granulomatous lesions in CVID are common, to our knowledge tonsillar and epiglottic lesions have never been described. Good rituximab responses are commonly seen in CVID; limited rituximab experience in select sarcoidosis cases with poor response to primary medications has been reported. Based on our experience, we suggest that the diagnosis of primary or secondary immunological causes should be considered in tonsillar and/or epiglottic granulomas (Fig. 2).

Fig. 3 Positron emission tomography computed tomography showed increased activity (arrows) in the lingual tonsil (a, b) without evidence of widespread sarcoidosis (c)

Acknowledgements

Not applicable.

Authors' contributions

AL, MT, LT, AS, MS and TH participated to the diagnostic procedures and clinical care of the patient. OK, SK, P⁺, AN and VG were involved in the laboratory and immunological analysis. All authors contributed to the preparation of the manuscript. All authors read and approved the final manuscript.

Funding

The study was partly supported by Oulu University Hospital VTR

Availability of data and materials

Not applicable

Ethics approval and consent to participate

This study was performed in accordance with the declaration of Helsinki and approved by ethics committee of Oulu University Hospital.

Consent for publication

The patient has given consent to publication.

Competing interests

The authors declare that they have no competing interests.

Author details

¹ Department of Otorhinolaryngology and Head and Neck Surgery, Oulu University Hospital, Oulu, Finland. ² PEDEGO Research Unit, Medical Research Center, University of Oulu, Oulu, Finland. ³ Department of Clinical Genetics, PEDEGO Research Unit, Medical Research Center, Oulu University Hospital and University of Oulu, Oulu, Finland. ⁴ Respiratory Medicine, Research Unit of Internal Medicine, University of Oulu and Medical Research Center Oulu, Oulu University Hospital, Oulu, Finland. ⁵ Department of Pathology, Cancer Research and Translational Medicine Research Unit, University of Oulu and Oulu University Hospital, Oulu, Finland. ⁶ Department of Radiology, Oulu University Hospital, Oulu, Finland. ⁷ Research Unit of Biomedicine, University of Oulu, Oulu, Finland. ⁸ Rare Disease Center and Pediatric Research Center, Children and Adolescents, Adult Immunodeficiency Unit, Inflammation Center, University of Helsinki and HUS Helsinki University Hospital, Helsinki, Finland. ⁹ Department of Internal Medicine, Oulu University Hospital, Oulu, Finland.

Received: 12 March 2020 Accepted: 20 May 2020

References

- Al-Sebeih K, Katchy K. Adenotonsillar granuloma: histopathological correlation. *Med Princ Pract*. 2007;16:450–3.
- Kardon DE, Thompson LD. A clinicopathologic series of 22 cases of tonsillar granulomas. *Laryngoscope*. 2000;110:476–81.
- Bonilla FA, Barlan I, Chapel H, Costa-Carvalho BT, Cunningham-Rundles C, de la Morena MT, et al. International Consensus Document (ICON): common variable immunodeficiency disorders. *J Allergy Clin Immunol Pract*. 2016;4:38–59.
- Seidel MG, Kindle G, Gathmann B, Quinti I, Buckland M, Van MJ, et al. The European Society for Immunodeficiencies (ESID) Registry Working Definitions for the Clinical Diagnosis of Inborn Errors of Immunity. *J Allergy Clin Immunol Pract*. 2019;7:1763–70.
- Ameratunga R, Woon ST, Gillis D, Koopmans W, Steele R. New diagnostic criteria for CVID. *Expert Rev Clin Immunol*. 2014;10:183–6.
- Ardeniz O, Cunningham-Rundles C. Granulomatous disease in common variable immunodeficiency. *Clin Immunol*. 2009;133:198–207.
- Prasse A, Kayser G, Warnatz K. Common variable immunodeficiency-associated granulomatous and interstitial lung disease. *Curr Opin Pulm Med*. 2013;19:503–9.
- Ameratunga R, Ahn Y, Tse D, Woon ST, Pereira J, McCarthy S, et al. The critical role of histology in distinguishing sarcoidosis from common variable immunodeficiency disorder (CVID) in a patient with hypogammaglobulinemia. *Allergy Asthma Clin Immunol*. 2019;15:78.
- Hunninghake GW, Costabel U, Ando M, Baughman R, Cordier JF, Du BR, et al. ATS/ERS/WASOG statement on sarcoidosis. American Thoracic Society/European Respiratory Society/World Association of Sarcoidosis and other Granulomatous Disorders. *Sarcoidosis Vasc Dis Lung Dis*. 1999;16:149–73.
- Lee GM, Pope K, Meek L, Chung JH, Hobbs SB, Walker CM. Sarcoidosis: a diagnosis of exclusion. *AJR Am J Roentgenol*. 2020;214:50–8.
- Arnold DF, Wiggins J, Cunningham-Rundles C, Misbah SA, Chapel HM. Granulomatous disease: distinguishing primary antibody disease from sarcoidosis. *Clin Immunol*. 2008;128:18–22.
- Azar AE, Ballas ZK. Reversible panhypogammaglobulinemia associated with the antiepileptic agent levetiracetam. *Ann Allergy Asthma Immunol*. 2008;101:108–9.
- Ozdemir H, Sumer S, Karabaghi H, Akdemir G, Caliskaner AZ, Artac H. B cell aplasia and hypogammaglobulinemia associated with levetiracetam. *Ann Saudi Med*. 2018;38:65–8.
- Svalheim S, Mushtaq U, Mochol M, Luef G, Rauchenzauner M, Froland SS, et al. Reduced immunoglobulin levels in epilepsy patients treated with levetiracetam, lamotrigine, or carbamazepine. *Acta Neurol Scand*. 2013;127:11–5.

Publisher's Note

Springer Nature remains neutral with regard to jurisdictional claims in published maps and institutional affiliations.